

Lacunar stroke : a prospective clinical and radiological study

Citation for published version (APA):

Boiten, J. (1991). *Lacunar stroke : a prospective clinical and radiological study*. [Doctoral Thesis, Maastricht University]. Rijksuniversiteit Limburg. <https://doi.org/10.26481/dis.19910628jb>

Document status and date:

Published: 01/01/1991

DOI:

[10.26481/dis.19910628jb](https://doi.org/10.26481/dis.19910628jb)

Document Version:

Publisher's PDF, also known as Version of record

Please check the document version of this publication:

- A submitted manuscript is the version of the article upon submission and before peer-review. There can be important differences between the submitted version and the official published version of record. People interested in the research are advised to contact the author for the final version of the publication, or visit the DOI to the publisher's website.
- The final author version and the galley proof are versions of the publication after peer review.
- The final published version features the final layout of the paper including the volume, issue and page numbers.

[Link to publication](#)

General rights

Copyright and moral rights for the publications made accessible in the public portal are retained by the authors and/or other copyright owners and it is a condition of accessing publications that users recognise and abide by the legal requirements associated with these rights.

- Users may download and print one copy of any publication from the public portal for the purpose of private study or research.
- You may not further distribute the material or use it for any profit-making activity or commercial gain
- You may freely distribute the URL identifying the publication in the public portal.

If the publication is distributed under the terms of Article 25fa of the Dutch Copyright Act, indicated by the "Taverne" license above, please follow below link for the End User Agreement:

www.umlib.nl/taverne-license

Take down policy

If you believe that this document breaches copyright please contact us at:

repository@maastrichtuniversity.nl

providing details and we will investigate your claim.

Lacunar stroke

a prospective clinical and radiological study

Lacunar stroke

a prospective clinical and radiological study

Proefschrift

ter verkrijging van de graad van doctor
aan de Rijksuniversiteit Limburg te Maastricht,
op gezag van de Rector Magnificus, Prof. Mr. M.J. Cohen,
volgens het besluit van het College van Dekanen,
in het openbaar te verdedigen
op vrijdag, 28 juni 1991 om 14.00 uur

door

Jelis Boiten

geboren te Hollandia (Ned. Nieuw Guinea) in 1957

Promotor	Prof. Dr. R.S. Reneman
Co-promotor	Dr. J. Lodder
Beoordelingscommissie	Prof. Dr. J. Drukker (voorzitter) Prof. Dr. J. van Gijn (Rijksuniversiteit Utrecht) Prof. Dr. B.K. Janevski Prof. Dr. E.B. Ringelstein (RWTH Aken) Prof. Dr. F. Spaans

This study was performed at the Department of Neurology, University Hospital Maastricht, The Netherlands

CIP-DATA KONINKLIJKE BIBLIOTHEEK, DEN HAAG

Boiten, Jells

Lacunar stroke: a prospective clinical and radiological study / Jells Boiten. - [S.l.:s.n.]. - Ill.

Thesis Maastricht. - With ref. - With summary in Dutch.

ISBN 90-9004185-0

Subject headings: lacunar stroke / cerebrovascular accidents / small vessel diseases.

Productie: Inge ter Laak

Vormgeving: Lenting en Terlingen bNO, Maastricht

Druk: Krips Repro, Meppel

The publication of this thesis was financially supported by: "Ariëns Kappersfonds", Bayer Nederland BV, Boehringer Ingelheim BV, Ciba-Geigy BV, Dagra Pharma BV, Glaxo BV, Katwijk Farma BV, Merck Sharp & Dohme BV, Sanofi BV and UCB Farma Nederland BV.

*De taak der wetenschap is, feiten voor schijn
en bewijzen voor indrukken in de plaats te stellen.*

John Ruskin, 1819-1900

Ter nagedachtenis aan mijn vader
Aan mijn moeder
Voor Inge

Contents

List of abbreviations	9
General introduction	11
Chapter 1	
Introduction	
Lacunar infarcts	16
Lacunar hypothesis	16
Pathogenesis of lacunar infarction	18
Clinical syndromes	19
Leuko-araiosis	21
Chapter 2	
Lacunar infarcts; natural history and validity of the clinical syndromes	25
Chapter 3	
Isolated monoparesis is not a lacunar syndrome	37
Chapter 4	
Cardiac and carotid embolism are unlikely causes of lacunar infarction	45
Chapter 5	
Leuko-araiosis and lacunar infarcts usually result from small vessel disease	53
Chapter 6	
Two clinically distinct lacunar stroke entities	61
Chapter 7	
Large subcortical infarcts are not lacunar	69
Chapter 8	
The course of corticospinal, thalamocortical, and cerebellar pathways in man inferred from lacunar infarct patients	79
Chapter 9	
Ataxic hemiparesis following thalamic infarction	89

General discussion	93
Summary	95
Samenvatting	99
Appendix	
Definition of lacunar syndromes	103
References	105
List of publications	117
Acknowledgements	119
Curriculum vitae	121

List of abbreviations

ADL	Activities of Daily Life
AH	Ataxic Hemiparesis
BI	Betrouwbaarheids Interval
CI	Confidence Interval
CT	Computed Tomography
ICA	Internal Carotid Artery
MRI	Magnetic Resonance Imaging
NS	Not Significant
OR	Odds Ratio
PMS	Pure Motor Stroke
PSS	Pure Sensory Stroke
SD	Standard Deviation
SMS	Sensorimotor Stroke

General introduction

Cerebrovascular diseases are important for society in general. They are the third most common cause of death, and one of the main causes of permanent disability in the Western world, especially in older people. Cerebrovascular diseases are a heterogeneous group of disorders. Prevention, management, and treatment should be directed towards pathophysiologically defined subgroups. One of these subgroups includes the lacunar infarcts, small infarcts located deeply in the brain, or in the brainstem. Among all patients with cerebrovascular disease, about 80% have cerebral infarction,^{11,102} of which lacunar infarcts constitute up to 25%, representing a numerically important subgroup. In the Netherlands, each year about 20,000 patients suffer a cerebral infarct,¹⁰² of whom at least 5000 will have a lacunar infarct.

The aim of this thesis is to describe some clinical and radiological aspects of lacunar stroke in a well-defined prospective series of patients with a lacunar infarct, who were registered between July 1987 and August 1989 in a prospective registry at the University Hospital of Maastricht of all patients with a first-ever supratentorial brain infarct with symptoms lasting longer than 24 hours. Furthermore, it was tried to establish whether lacunar infarction should be considered as a separate subgroup among cerebral infarction by studying various clinical aspects of lacunar infarcts in comparison with infarcts involving the cerebral cortex.

The lacunar hypothesis* presumes, firstly, that lacunar infarcts can usually be recognized from specific so-called lacunar syndromes, and, secondly, that they are usually caused by a distinct vasculopathy of the small perforating arteries.⁸ However, the overall clinical usefulness of the lacunar syndromes in diagnosing lacunar infarction has not been definitely established. We therefore determined the validity of the lacunar syndromes in diagnosing lacunar infarction (Chapters 2 and 3).

The second part of the lacunar hypothesis is more difficult to establish. Small vessel vasculopathy can only be assessed with certainty at autopsy. However, there are only few pathological studies, because of the low early case fatality rate. Pathogenesis has therefore to be further elucidated indirectly from clinical studies, by looking at the vascular risk factor profile, and by determining the frequency of potential cardiac sources of embolism and carotid occlusive disease in patients with lacunar infarction (Chapter 4). Further evidence in favor of small vessel disease as the usual cause of lacunar infarction could come from studying the natural history (Chapter 2): if

*The expression "lacunar hypothesis" in this study means "the hypothesis of lacunar infarcts". The contracted version, although linguistically ambiguous, is now commonly used in the literature

recurrent infarction is significantly more often lacunar in patients with initial lacunar infarction than in those with an initial cortical infarction, this would suggest different underlying vascular pathologies in lacunar and cortical ischemic stroke. Furthermore, we tested the hypothesis that if lacunar infarction and leuko-araiosis are both caused by small vessel disease, leuko-araiosis would be more prevalent in patients with lacunar infarction than in patients with infarction involving the cortex (Chapter 5).

We also investigated whether lacunar stroke patients with one or more asymptomatic lacunar infarcts, and those with only a symptomatic lacunar infarct represent two distinct clinical entities, reflecting the two types of small vessel disease found at autopsy, lipohyalinosis and microatheromatous disease respectively (Chapter 6).

Some studies on lacunar infarction described large subcortical infarcts which were called "giant" or "super" lacunes, suggesting that their clinical presentation and pathogenesis are similar to those in lacunar infarcts. However, others reported features of these infarcts which were contradictory to a lacunar cause. Therefore, to determine whether clinical presentation and pathogenesis of large subcortical infarcts resemble those of lacunar infarcts or infarcts involving the cortex, the clinical syndrome, risk factor profile, frequency of potential cardiac sources of embolism, and frequency of significant carotid stenosis were compared between these different infarct groups (Chapter 7).

Using detailed computed tomography (CT) findings, the locations of the small infarcts were correlated with the clinical syndromes, in order to determine the course of the corticospinal, thalamocortical and cerebellar pathways, which are involved in causing the signs of lacunar infarction (Chapter 8). A patient with ataxic hemiparesis following lacunar infarction of the ventrolateral nucleus of the thalamus is described, demonstrating that the ventrolateral part of the thalamus takes part in the cerebellar projection to the sensorimotor cortex (Chapter 9).

In summary the aims of this thesis are:

1. to review the relevant literature on lacunar infarction (Chapter 1);
2. to establish the clinical value of the lacunar syndromes in diagnosing lacunar infarction (Chapter 2);
3. to describe the natural history and type of recurrent infarction in patients with lacunar infarction (Chapter 2);
4. to assess whether acute isolated monoparesis should be considered a lacunar syndrome (Chapter 3);
5. to study indirectly whether lacunar infarcts are usually caused by small vessel disease, by determining the frequency of potential cardiac sources of embolism, and large vessel occlusive disease in patients with lacunar infarction (Chapter 4);
6. to determine whether any specific vascular risk factor is involved in the pathogenesis of lacunar infarction (Chapter 4);
7. to assess the frequency of leuko-araiosis in patients with lacunar infarction in order to see whether small vessel disease underlies both lacunar infarcts and leuko-araiosis (Chapter 5);
8. to investigate whether two lacunar stroke entities can be distinguished during life

(Chapter 6);

9. to establish the clinical syndrome and pathogenesis of large subcortical infarcts (Chapter 7); and

10. to infer the course of corticospinal, thalamocortical and cerebellar pathways by correlating locations of lacunar infarcts with lacunar syndromes (Chapters 8 and 9).

Introduction

1

Lacunar infarcts

Lacunar infarcts or lacunes are small ischemic infarcts located in the deep parts of the brain, or in the brainstem.⁵⁹ The term lacune (from the Latin word lacuna) refers to the cavity or hole that remains after the infarcted tissue has been removed by macrophages.^{118,152-154} The historical aspects of lacunes have recently been reviewed extensively.^{59,168} The first reports on lacunes emerged from France where the term lacune was introduced by Dechambre in 1838.⁴⁴ In 1901 Pierre Marie described the clinical features in 50 cases with lacunar infarcts and introduced the term "état lacunaire" or lacunar state.¹⁴² Interest in lacunes revived again after the clinicopathologic studies of Fisher^{60-64,67-69,150} and after the introduction of CT and magnetic resonance imaging (MRI).

Lacunar infarcts are caused by occlusion of one single, small, deep perforating or penetrating artery.⁶⁴ These penetrating branches arise directly from the large cerebral arteries (Fig. 1.1).^{152,153} They are endarteries, which means that they have no collaterals, although rare anastomoses between them have been described.^{83,144,180} The following groups of penetrators can be distinguished^{43,152,201,202}: the medial striate arteries, including the recurrent artery of Heubner, which branch from the anterior cerebral artery; the lateral striate arteries which branch from the middle cerebral artery; the anterior choroidal artery and additional small branches from the internal carotid artery; the thalamoperforant arteries (thalamotuberal, thalamoperforate, thalamogeniculate and posterior choroidal arteries) which are branches of the posterior cerebral artery; and paramedian branches of the basilar artery. The size of the lacunes ranges from approximately 0.5 to 15 mm in diameter⁵⁹ and from 0.36 to 6 ml in volume,⁶⁹ depending on the territory supplied by the occluded artery.¹⁵⁴ At autopsy, the diameter of the involved artery varies between 0.04 and 0.8 mm.^{64,69} The size of the lacune is generally related to the size of the involved penetrating artery and to the site of the occlusion.¹⁵² More proximal occlusions result in larger infarcts, because most penetrating arteries branch one or more times.^{118,152}

Lacunar infarcts are mainly located in internal capsule and corona radiata, lentiform nucleus (mainly putamen), thalamus, caudate nucleus and pons.⁵⁹ Since the introduction of CT, most lacunar infarcts can easily be visualized. However, CT has the limitation that small lacunes may be missed,^{152,169,217} especially in the posterior fossa. In two studies with serial CT scanning, about 70% of the clinically suspected lacunar infarcts were visualized.^{52,120} MRI seems to be superior to CT in detection of lacunar infarcts,^{27,182} especially in the posterior fossa,^{21,92,125,193} although the specificity of MRI is lower. At present, low availability of MRI limits its use in general clinical practice.

Lacunar hypothesis

The lacunar hypothesis presumes, firstly, that lacunar infarcts can usually be recognized from specific clinical syndromes, and, secondly, that they are usually caused by a distinct vasculopathy of the small perforating arteries.^{8,148} The foundation of the first

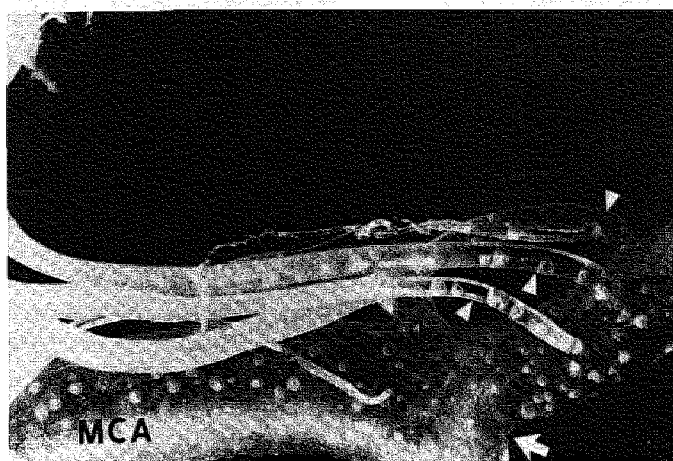

Figure 1.1 Plastic cast (magnification 11x) showing some perforating branches (black and white arrowheads) arising, with almost right angles, from the middle cerebral artery (MCA). White arrow indicates division of MCA (from Marinkovic et al.¹⁴³).

part of the hypothesis was laid in some clinicopathological studies, mainly by Fisher, done on a small number of autopsied cases.^{39,40,60-63,65,67-69,71,105,133,150,176,177} In these studies, autopsy confirmed lacunes in cases of pure motor stroke (PMS),^{39,40,60,65,69,105,133,177} pure sensory stroke (PSS),^{61,67,71} ataxic hemiparesis (AH)^{62,63,68} (including dysarthria-clumsy hand syndrome and homolateral ataxia and crural paresis), and sensorimotor stroke (SMS).^{69,150,176} Many other lacunar syndromes have been reported^{70,109,122,184} but they are uncommon and lack clinicopathological correlation.

Although the spatial resolution capacity of CT is limited, many CT studies in patients with one of these four lacunar syndromes showed compatible lacunar infarcts. The clinical value of the lacunar syndromes in diagnosing lacunar infarction has been questioned, because CT showed a pathologic heterogeneity (cortical infarcts, hemorrhage or non-vascular causes) in patients with these syndromes.^{13,15,23,40,51,72,78,82,88,100,110,126,130,135,138,155,156,161,169,172,179,183,189,191,204,208,210,213,216-21} Most of these studies were single case reports or comprised only a small number of patients. Recently the clinical usefulness of the lacunar syndromes was further substantiated in a large community-based study.⁷ In this study, only 6 of 108 patients (6%) with a lacunar syndrome had a lesion not compatible with occlusion of one single perforating artery, yielding a positive predictive value of 94%. However, sensitivity, specificity and negative predictive value of the lacunar syndromes in diagnosing lacunar infarction could not be assessed. No single study determined the overall validity of the syndromes in diagnosing lacunar infarction. Obviously, more large clinical studies are needed to establish the clinical usefulness of the lacunar syndromes in diagnosing lacunar infarction.

The second part of the hypothesis concerns the pathogenesis of lacunar infarction, stating that lacunar infarcts are usually caused by a distinct vasculopathy of the small perforating arteries. This part of the hypothesis has been generated from a small number of autopsy studies by Fisher^{64,65,67,69} and is further discussed in the next section.

Pathogenesis of lacunar infarction

Several pathogenetic mechanisms explaining lacunar infarcts have been proposed in the past 20 years. The most valuable hypothesis was introduced by Fisher and was mainly derived from two pathological studies.^{64,69} Fisher hypothesized that occlusion of a small perforating artery is caused by a specific small vessel disease. He described two distinct small vessel vasculopathies. The first one is lipohyalinosis, affecting the smaller penetrating arteries (below 0.2 mm in diameter).⁶⁴ He suggested that this vasculopathy is related to chronic hypertension,^{64,152} and that it accounts for many of the smaller lacunes, especially those that are clinically asymptomatic.^{64,154} Lipohyalinosis consists of segmental vessel wall destruction with fibrinoid and collagen deposits in the arterial vessel wall and eventually superimposed thrombotic occlusion.⁶⁴ A related condition is fibrinoid necrosis or degeneration, occurring in patients with severe "malignant" hypertension,³⁸ and found in cerebral, retinal and renal arteries.

A second vasculopathy, different from lipohyalinosis, was described in patients with larger symptomatic lacunes.^{35,64-67,69} In this vasculopathy, microatheroma narrowed or occluded the penetrating artery proximally at its orifice, sometimes with a superimposed thrombus.⁶⁹ These microatheroma are believed to be the most frequent cause of single, symptomatic lacunes.^{8,70,154} According to Fisher, these small vessel vasculopathies, especially lipohyalinosis, result from hypertension. However, more recent studies showed that not every patient with lacunar infarction had hypertension.^{81,137} Besides the small vessel vasculopathy, other pathogenetic mechanisms have been proposed. Microembolism was suggested by Fisher in two cases because the arteries supplying the infarct were patent and intact, but an embolic source was not found.⁶⁹ Potential cardiac and carotid sources of embolism have been suggested in some clinical studies,^{23,80,138,161,169,189} but in other studies these sources of embolism were infrequent.^{119,137,163,205} Definite conclusions about the role of embolism in lacunar infarction cannot be drawn, due to these contradictory findings and methodological shortcomings of some of these studies.^{80,119,161,163,169,189,205} At present lacunar infarction is most probably caused by the two described forms of small vessel vasculopathies, but embolism cannot be ruled out definitely. This is in large part due to the lack of neuropathological studies and scarcity of large prospective clinical studies.

The diameter of lacunar infarcts does usually not exceed 15 mm,⁵⁹ but Fisher described also large lacunar infarcts, so-called "giant" or "super" lacunes, "putamino-capsulo-caudate infarcts", or capsular infarcts.^{59,60,69} Others called them striatocapsular infarcts.¹⁶ Terms like "giant" or "super" lacunes suggest that these large subcortical infarcts have similar pathogenesis as lacunar infarcts. However, in studies on these large subcortical infarcts,^{1,16,134,189,215} most patients had a potential cardioembolic source or large vessel occlusive disease, features that argue against small vessel disease as usual cause. However, these studies do not allow definite conclusions about the pathogenesis of large subcortical infarcts.



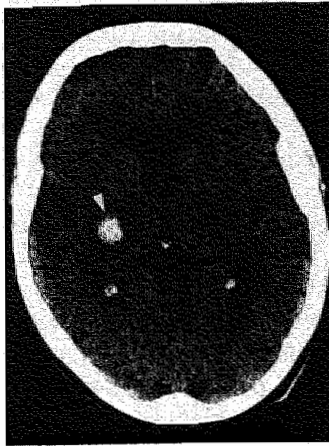

Figure 1.2 CT scan of a 78 year old patient with a lacunar syndrome (SMS) showing a small hemorrhage in the posterior limb of the right internal capsule (arrow).

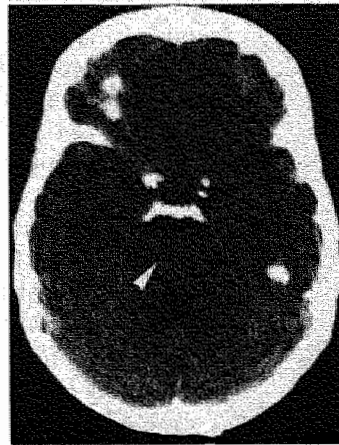

Figure 1.3 CT scan of a 71 year old patient with a PMS showing a lacunar infarct in the pons on the right side (arrow).

Clinical syndromes

Usually, patients with symptomatic lacunar infarction present clinically with one of the lacunar syndromes,^{60-63,68,70,150} which are composed of focal symptoms and signs present at the time of maximal deficit, following a single, focal cerebrovascular event.⁷ The presence of a visual field deficit, evidence of higher cerebral dysfunction (e.g. dysphasia, visuospatial disturbance, apraxia, agnosia or neglect) or features that clearly localize the lesion to the brainstem (except nystagmus or dysarthria) exclude the diagnosis of a lacunar syndrome.^{7,70} However, in rare instances patients with lacunar infarction may have dysphasia or neglect.^{12,20,31,57,70,203,209} Moreover, lacunar syndromes have also resulted from cortical infarcts, hemorrhage or non-vascular causes (Fig.1.2)^{13,15,23,40,51,72,78,82,88,100,110,126,130,135,138,155,156,161,169,172,179,183,189,191,204,208,210,213,216-218} but mostly as single cases.

Pure motor stroke (PMS) is the most frequent lacunar syndrome. It was defined by Fisher and Curry in 1965 as a complete or incomplete paralysis of the face, arm and leg on one side and unaccompanied by sensory signs, visual field defect, dysphasia, apraxia, agnosia, vertigo, deafness, tinnitus, diplopia, cerebellar ataxia, or gross nystagmus.⁶⁰ Initially, subjective sensory symptoms might be present, but there should not be any objective sensory loss on standard clinical testing.⁷ Some patients have dysarthria. Based on subsequent reports,^{52,172} partial syndromes with faciobrachial or brachiocrural weakness were also included.⁷ Isolated monoparesis was not considered as a lacunar syndrome, because Fisher suggested that the more restricted the neurological deficit, the more likely it had resulted from a cortical lesion.^{8,60} However,

no single study determined prospectively whether monoparesis is usually caused by cortical rather than lacunar infarction. PMS can be caused by lacunar infarction anywhere along the corticospinal pathway from the cerebral cortex to the medullary pyramid.⁶⁰ The syndrome is usually caused by lacunes in internal capsule,^{52,60,161,172,216,217} corona radiata^{52,161,216} or pons (Fig.1.3)^{60,199} but lacunes in lentiform nucleus,^{161,217} cerebral peduncle¹⁰⁵ and medullary pyramid,^{39,133,177} have also been described.

Pure sensory stroke (PSS) consists of persistent or transient numbness and/or sensory loss in one side of the body, including face, arm and leg, without weakness, vertigo, diplopia, dysarthria, dysphasia, visual field defect, nystagmus or memory loss.⁶¹ Patients without objective sensory loss on examination were also considered to have suffered a PSS.^{7,61,71} Faciobrachial or brachiorural deficits were also included.^{7,8} Originally, Fisher found lacunes in the thalamus (ventral posterolateral part) at autopsy.^{61,67} Usually CT shows no infarct, because the lesions are probably too small to be visualized,⁷¹ but lacunes have been found on CT in the thalamus,^{86,131,176,185} and thalamocapsular region,²¹⁶ and on MRI in the pons,¹⁰⁶ and thalamus.¹⁸⁵

Ataxic hemiparesis (AH) is a syndrome of hemiparesis and cerebellar-type ataxia on the same side of the body.^{62,68} On examination, ataxia is out of proportion to the degree of weakness. The syndrome was originally described as homolateral ataxia and crural paresis.⁶² It also includes so-called dysarthria-clumsy hand cases.⁶³ The syndrome is due to interruption of corticospinal and either cerebellarcortical or corticocerebellar pathways. AH may follow lacunar infarction in the contralateral corona radiata, the posterior limb of the internal capsule, or the pons (Fig.1.4).^{28,45,47,52,68,90, 100,108,112,114, 116,117,127, 161,167,187,195,207,214,217}

In sensorimotor stroke (SMS), unilateral motor and objective sensory loss exists,^{7,150} including faciobrachial or brachiorural deficits due to interruption of both corticospinal and thalamocortical pathways. Originally only a few patients with SMS due to CT or autopsy proven lacunar infarction have been described.^{70,150,176} In the first reported case of SMS, a lacunar infarct was found in the ventral posterolateral nucleus of the thalamus, while the adjacent internal capsule showed some pallor (thalamocapsular ischemia).¹⁵⁰ Initially, SMS was not regarded as a lacunar syndrome because it was considered unlikely that involvement of both thalamus and internal capsule, which are supplied by separate subsets of penetrators, could result from the occlusion of one single perforating artery. However, vascular connections between thalamus and internal capsule have been demonstrated,^{201,202} whereas CT revealed lacunes in thalamocapsular region,^{110,176} anterior and posterior limb of internal capsule,¹¹⁰ lentiform nucleus extending up to the corona radiata,⁵² caudatoputaminall-capsular region,²¹⁷ and corona radiata (Fig.1.5).¹¹⁰

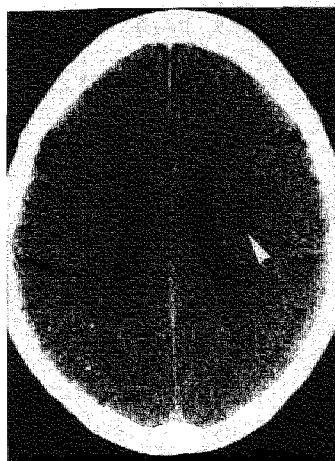

Figure 1.4 CT scan of a 67 year old patient with a AH showing a lacunar infarct in the left corona radiata (arrow).

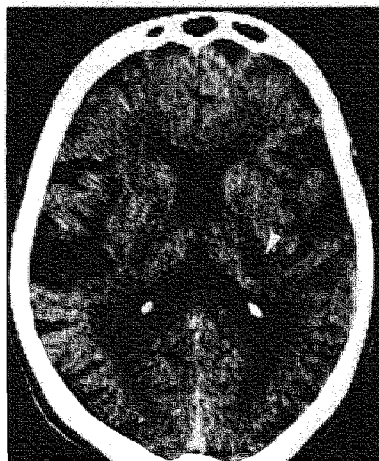

Figure 1.5 CT scan of a 76 year old patient with a SMS showing a lacunar infarct in the posterior limb of the left internal capsule (arrow).

Leuko-araiosis

The term leuko-araiosis (from the Greek words leuko and araiosis, which mean white and rarefaction, respectively) was introduced by Hachinski and colleagues⁹¹ for the periventricular diffuse white matter lucencies of undetermined origin on CT (*Fig. 5.1*). These white matter lucencies were originally attributed to subcortical arteriosclerotic encephalopathy or Binswanger's disease,^{32,113,124,139,140,170,178} but they have also been described in normal subjects,^{113,173,197} in patients with stroke²² or with vascular risk factors, and in dementia of the Alzheimer's type.^{29,79,113,173,198} Autopsy in patients with leuko-araiosis showed small vessel disease with hyalinization and segmental fibrinoid arterial degeneration of the small perforating arteries, lacunes, cystic lesions and demyelination.^{32,50,79,87,124,140,178} Some of these cystic lesions have the same histologic characteristics as lacunar infarcts, whereas others could be considered as dilatation of perivascular spaces. The small vessel disease resembles lipohyalinosis. Therefore, according to autopsy data, lipohyalinosis seems to be involved in the pathogenesis of leuko-araiosis. The small vessel vasculopathy probably leads to chronic ischemia in the arterial border zones resulting in demyelination and gliosis of the periventricular white matter, visible as leuko-araiosis on CT.

Lacunar infarcts; natural history and validity of the clinical syndromes

2

Introduction

Lacunar infarcts constitute up to 25% of all ischemic strokes, forming a numerically important subgroup.^{7,23,89,129,151,174} It is important to define their pathogenesis and natural history, because they may warrant treatments different from infarcts involving the cerebral cortex.^{194,219}

The lacunar hypothesis suggests, firstly, that symptomatic lacunar infarcts usually present with specific so-called lacunar syndromes, and, secondly, that they are usually caused by a distinct vasculopathy of the small perforating arteries.⁸ A prospective community-based study substantiated the first part of the hypothesis by determining the positive predictive value of the lacunar syndromes,⁷ but sensitivity, specificity and negative predictive value could not be assessed. However, others still question the clinical value of the lacunar syndromes because case reports have associated them with a range of pathologies on CT, e.g. cortical infarcts, hemorrhage or non-vascular causes.^{4,23,161,172,216} To our knowledge, no single study has been attempted to determine the overall validity (sensitivity, specificity and predictive values) of the lacunar syndromes in diagnosing symptomatic lacunar infarction.

The second part of the lacunar hypothesis is more difficult to investigate. There are only a few pathological studies because of the low early case fatality rate.^{64,69} A recent community-based study suggested that very few lacunar infarcts are likely to be caused by cardiac embolism,¹³⁷ and artery-to-artery embolism from the carotid artery is also an unlikely cause,^{119,163,205} thus suggesting indirectly that small vessel disease is the most likely cause. Further evidence could come from studying the natural history of lacunar infarcts: if recurrent infarction would significantly more often be lacunar in patients with initial lacunar infarction than in those with an initial cortical infarction, this would suggest different underlying vascular pathologies in lacunar and cortical ischemic stroke. In the only natural history study of lacunar infarction, recurrent infarcts could not reliably be classified.⁷

In the present study we established the validity (sensitivity, specificity and predictive values) of the lacunar syndromes in diagnosing lacunar infarction, using a prospective, hospital-based registry of all first-ever supratentorial brain infarcts, we compared the natural history of patients with lacunar and cortical infarcts, and we tested the hypothesis that in case of two distinct vascular pathologies in lacunar and cortical infarction, recurrent infarcts would be of the same subtype as the first one.

Patients and methods

The patients were registered between July 1987 and August 1989 in a prospective registry at the University Hospital of Maastricht of all patients with a first-ever supratentorial brain infarct with symptoms lasting longer than 24 hours. The University Hospital is the only hospital in Maastricht with an adherent population of 180,000 people. All patients were examined as soon as possible after admittance.

Routine investigations included standard blood and urine tests, electrocardiography, chest radiography, non-invasive carotid studies, and CT. Echocardiography,

24 hour-electrocardiographic (Holter) monitoring and cerebral angiography were performed in selected cases.

Brain infarction was defined as rapidly developing clinical signs of focal disturbance of cerebral function, lasting longer than 24 hours or leading to death, with no apparent cause other than that of vascular origin,^{9,95,102} while CT showed an area of low attenuation compatible with the clinical signs and symptoms or with no specific lesion on CT, or when autopsy revealed an infarct compatible with the clinical symptoms and signs.⁷ When neither CT nor autopsy were available, we used the Guy's Hospital Stroke Diagnostic Score (Allen score) to predict the probability that the stroke was due to infarction.² Probable infarction was diagnosed when the score was lower than 4, i.e. the probability that the stroke was due to infarction was larger than 90%.^{2,7}

Two types of infarction were distinguished: lacunar infarction, and infarction involving the cortex. Lacunar infarction was defined as a case of a lacunar syndrome in which CT findings were compatible with cerebral infarction due to occlusion of one single perforating artery,⁷ i.e. a subcortical, small, sharply marginated hypodense lesion with diameter smaller than 20 mm, or if no specific lesion was visible on CT. We distinguished four lacunar syndromes: pure motor stroke (PMS), sensorimotor stroke (SMS), pure sensory stroke (PSS) and ataxic hemiparesis (AH; including dysarthria-clumsy hand cases)^{7,70} (see also Appendix).

Infarction involving the cortex was defined as a case of a cortical syndrome, i.e. a unilateral motor or sensory deficit, or both, in combination with signs of cortical dysfunction (e.g. aphasia, visual field deficit, visual spatial disturbances, apraxia, neglect or agnosia), in which CT findings or autopsy were compatible with infarction involving the cortex, or if no specific lesion was visible on CT. Patients with large subcortical infarction were also included in this group, because pathogenesis is similar to infarction involving the cortex^{16,134,189} (see also Chapter 7). Infarcts involving the cortex were divided into three groups by presumed cause: cardioembolic, atherothrombotic, and rare etiologies. Cardioembolic infarction was defined as an infarct involving the cortex in the presence of one of the following cardiac sources of embolism: atrial fibrillation (chronic, paroxysmal), recent myocardial infarction (less than 6 weeks), prosthetic aortic or mitral valve, endocarditis, cardiomyopathy, mitral stenosis, left ventricular aneurysm, and intraventricular thrombus. Atherothrombotic infarction was defined as an infarct involving the cortex, with no other apparent cause than large vessel disease, i.e. atherothrombosis or artery-to-artery embolism. The last group contained cases with rare etiologies, such as vasculitis, arterial dissection, fibromuscular dysplasia and hematologic disorders.

The follow-up of patients with lacunar infarction was compared with that of patients with atherothrombotic infarction. Patients with cardioembolic infarction were excluded from this analysis because we wanted to compare cerebral small vessel disease and (pre-) cerebral large vessel disease. Furthermore, concomitant cardiac disease would incidentally affect the natural history of cardioembolic infarction adversely. The patients were followed prospectively by one of the neurologists of our department, and were seen every 3 to 6 months. Special attention was paid to the type of recurrent infarction or cause of death. Handicap was measured using the modified

Table 2.1 Distribution of lacunar syndromes and CT findings in 109 patients presenting with a lacunar syndrome.

Syndrome	Number of patients	No infarct	Lacunar infarct	Other lesion
PMS	50	21	22	7
SMS	40	16	20	4
AH	17	3	14	-
PSS	2	1	1	-
Total	109	41	57	11

Rankin scale.^{10,171,200,206,211} Patients with Rankin grade 0, 1 and 2 were considered independent; grade 3, 4 and 5 were considered dependent.

Although it has recently been established that there is no bias from accompanying patient information in detection of lacunar infarction in brain CT scans,²⁵ CT scans were independently reviewed by two neurologists without knowledge of the clinical syndrome. In case of disagreement on the presence of an infarct, CT was regarded as negative. There was no disagreement on the distinction of lacunar and non-lacunar infarcts.

Proportions are given with 95% confidence intervals (CI).⁷⁷ Validity of the lacunar syndromes in diagnosing lacunar infarction were determined by assessing sensitivity, specificity and predictive values.¹⁸⁶ Survival rate and the risk of recurrent infarction were determined using Kaplan-Meier estimation techniques, with Breslow (generalized Wilcoxon) testing.¹⁷ Dichotomous variables were analyzed using odds ratios (OR) with 95% CI,^{157,188} and chi-squared test with Yates correction.

Results

From 1 July 1987 until 1 August 1989, 252 patients with a first-ever supratentorial brain infarct were registered. Mean time between onset of symptoms and examination was 2 days (range: 0-14; two patients were examined after 30 days).

One hundred and nine patients (43%; 95% CI 37-49%) had a lacunar syndrome; all patients had CT scan. Eighty percent of the patients with lacunar infarction had CT within one week and 93% within two weeks after admission. Of the 46 patients with a normal first CT, 29 had a second CT which showed a lacunar infarct in five. Distribution of lacunar syndromes and CT findings are given in *Table 2.1*. A lacunar infarct on CT was seen in 57 patients (52%; *Table 2.1*). Eleven patients (7 PMS, 4 SMS; 10%) had no lacunar infarct but an infarct involving the cortex on CT compatible with the symptoms, nine of which were located in the right hemisphere. These eleven patients were included in the cortical infarction group.

One hundred and forty-three patients presented with a cortical syndrome. Seven of these patients (5%) had neither CT nor autopsy, but an Allen score lower than 4.

Table 2.2 Sensitivity, specificity and predictive values of the lacunar syndromes in diagnosing lacunar infarction.

	CT compatible with lacunar infarction	CT not compatible with lacunar infarction	Total
Patients with lacunar syndrome	98	11	109
Patients without lacunar syndrome	5	138	143
Total	103	149	252

Eighty-five percent of the patients with cortical infarction had CT within one week and 93% within two weeks. Five patients had no cortical infarct but ipsilateral lacunar infarction on CT, which might have caused the symptoms. These five patients were included in the lacunar infarction group. Thus, in total there were 103 cases of lacunar infarction (41%; 95% CI 35-47%), and 149 cases of infarction involving the cortex. Among the 149 patients with infarction involving the cortex, 50 had cardioembolic infarction and 94 atherothrombotic infarction. The group with miscellaneous causes contained five patients, completing the 252 registered patients with a first-ever supratentorial brain infarct.

Sensitivity and specificity of the lacunar syndromes in diagnosing lacunar infarction were 95% and 93%, respectively. Positive and negative predictive values of diagnosing lacunar infarction in patients with lacunar syndromes were 90% and 97%, respectively (Table 2.2).

The follow-up of patients with lacunar infarction was compared with that of patients with atherothrombotic infarction. The mean age of patients with lacunar infarction was 67.2 (SD 10.3) years. There were 57 men (55.3%). The 94 patients with atherothrombotic infarction had a mean age of 69.7 (SD 13) years. There were 59 men (62.8%). Mean duration of follow-up was 11 months (range 24 days-26 months) in the patients with lacunar infarction, and 11 months (range 3 days-29 months) in the patients with atherothrombotic infarction.

Survival rates in both groups are given in Fig. 2.1. Patients with lacunar infarction had better survival during follow-up than patients with atherothrombotic infarction ($p=0.0002$). One year cumulative survival was 85% in the lacunar infarction group and 72% in the atherothrombotic infarction group (OR 3.37; 95% CI 1.52-7.48; $p<0.05$). In the lacunar infarction group, twelve patients died during the follow-up period (Table 2.3). Two patients died after one month, resulting in an one-month case fatality rate of 2%. In the atherothrombotic group, 30 patients died during the follow-up period (Table 2.3). Eleven patients died within one month, due to neurologic sequelae of the infarct, resulting in an one-month case fatality rate of 12%, which is significantly higher than in the lacunar infarction group (OR 0.15; 95% CI 0.03-0.70; $p<0.05$).

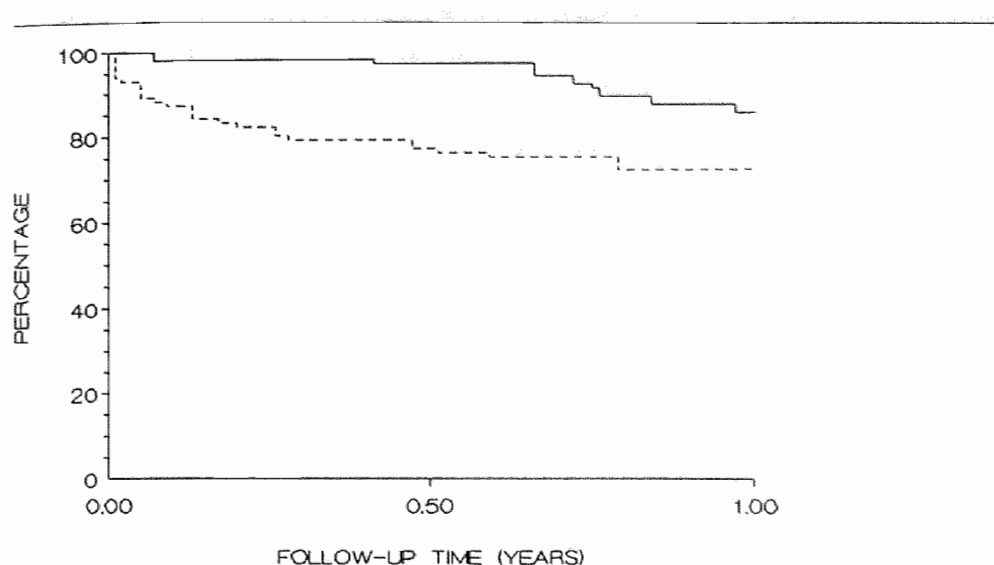

Figure 2.1 Kaplan-Meier curves showing percentage surviving one year after lacunar infarction (solid line) or atherothrombotic infarction (broken line). Survival was better in patients with lacunar infarction ($p=0.0002$).

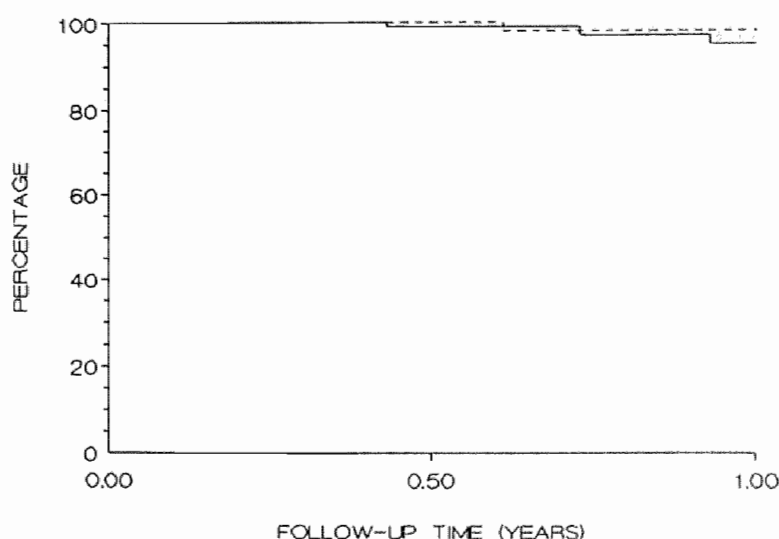

Figure 2.2 Kaplan-Meier curves showing percentage free of recurrent infarction one year after lacunar infarction (solid line) or atherothrombotic infarction (broken line). Risk of recurrent infarction did not differ in both groups ($p=0.08$).

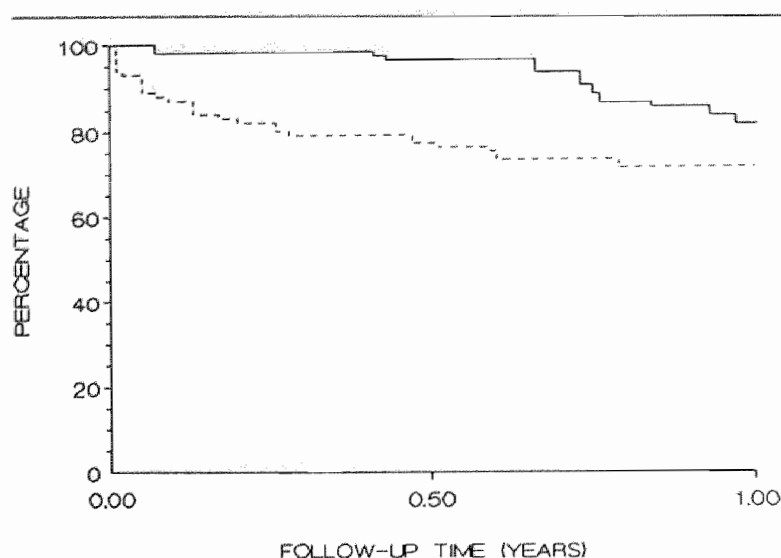

Figure 2.3 Kaplan-Meier curves showing percentage surviving free of recurrent infarction one year after lacunar infarction (solid line) or atherothrombotic infarction (broken line). Survival free of recurrent infarction was better in patients with lacunar infarction ($p=0.002$).

Risks of recurrent infarction did not differ in both groups ($p=0.08$; Fig. 2.2). One-year cumulative risk of recurrence was 5% in the lacunar infarction group and 2% in the atherothrombotic infarction group (OR 2.79; 95% CI 0.29-27.10). There were seven recurrent infarcts in the lacunar infarction group during the follow-up period. They appeared between 5 and 16 months after stroke. One patient had large hemorrhagic infarction and died of transtentorial coning. The other six patients had a recurrent lacunar syndrome (all PMS), three in the same hemisphere and three in the

Table 2.3 Cause of death in the patients with lacunar and atherothrombotic infarction during mean follow-up of 11 months.

Cause of death	Lacunar infarction n=12	Atherothrombotic infarction n=30
Early complications of infarct (\leq 1 month)	1	11
Late complications of infarct (>1 month)	-	6
Cardiac	3	4
Other	7	8
Unknown	1	1

Table 2.4 Number of ADL-independent patients on admission and after 3 to 6 months in lacunar and atherothrombotic infarction. An OR larger than 1 indicates a higher number of patients in the lacunar infarction group.

ADL-independent	Lacunar infarction n=103 (%)	Atherothrombotic infarction n=94 (%)	OR	95% CI	p*
On admission	32 (31)	15 (16)	2.37	1.19- 4.73	<0.025
After 3-6 months	85 (83)	43 (46)	5.60	2.93-10.69	<0.001

* chi-squared test with Yates correction

contralateral hemisphere. In two of five who had CT after recurrence, a new lacunar infarct was seen, whereas three had no new specific abnormalities. In the atherothrombotic infarction group, only two patients had recurrent infarction: one after 7 months and one after 2 years. Both patients had a recurrent cortical syndrome. No CT was performed after these recurrences. Surviving free of recurrent infarction is shown in Fig. 2.3. Patients with lacunar infarction had better survival free of recurrent infarction than patients with atherothrombotic infarction ($p=0.002$). One year cumulative risk of either dying or having a recurrent infarct or both was 20% in the lacunar infarction group and 30% in the atherothrombotic infarction group (OR 2.65; 95% CI 1.27-5.54; $p<0.05$).

At the time of admission, 31% of the patients with lacunar infarction were independent regarding their activities of daily life (ADL), with no significant differences between the different lacunar syndromes (Table 2.4), whereas at three to six months after stroke (time of first follow-up) 83% were independent. In the atherothrombotic infarction group, 16% of the patients were functionally independent on admission, whereas 46% after three to six months. This means that significantly more patients with lacunar infarction than atherothrombotic cortical infarction were functionally independent at admission and after three to six months.

Discussion

Lacunar syndromes are clinical syndromes that are usually caused by lacunar infarcts, which usually result from small vessel disease occluding one small perforating artery.^{7,8,60-64,67-70,150} This clinico-pathological correlation was tested and substantiated in a prospective community-based study,⁷ in which the four lacunar syndromes of PMS, SMS, PSS and AH were carefully defined, and substantiated by correlation with CT findings.⁷ In that study, only 6 out of 108 patients (6%; 95% CI 1.3-9.9%) with a lacunar syndrome had a lesion on CT not compatible with occlusion of one single perforating artery. Others using the same definitions also supported the clinical

usefulness of the lacunar syndromes.^{120,174} Patients with lacunar syndromes and normal CT have often lacunar infarction on MRI,^{6,27,182} sustaining the assumption that lacunar syndromes with normal CT indeed result from lacunar infarction. Therefore, we used the same definitions as Bamford *et al.*⁷ Pathologic heterogeneity in patients with lacunar syndromes was reported,^{4,23,161,172,216} but the syndromes in these studies were often not carefully defined. Eleven patients (10%) with a lacunar syndrome in our study had an infarct involving the cortex. Nine of these infarcts were located in the right, non-dominant hemisphere. Obviously, especially cortical infarcts in the right hemisphere can be confused with lacunar infarcts. This could be explained by the absence of signs of cortical dysfunction in right hemisphere cortical infarcts, or by the fact that subtle cortical signs may be missed on routine neurological examination. Only 5% of our patients with lacunar infarction were not recognized clinically because they did not present with one of the lacunar syndromes. We found positive and negative predictive values of 90% and 97%, with a pretest probability of 41%, showing that the lacunar syndromes are a good or even excellent clinical test to diagnose lacunar infarction.

Our data show that 41% (95% CI 35-47%) of all registered patients with a first-ever supratentorial brain infarct had a lacunar infarct. In other hospital-based studies the percentage of lacunar infarcts among all cases of cerebral infarction varied between 13 and 22%.^{23,129,151} In two population-based studies about 25% of all registered patients with cerebral infarction had a lacunar infarct.^{7,174} However, we only registered supratentorial brain infarcts, whereas lacunar infarcts can also occur in the brainstem. The percentage of lacunar infarcts among all types of cerebral infarction, including in the brainstem, would then subsequently be lower. Patients with lacunar infarcts may be underrepresented in hospital-based studies as compared to population-based studies because having less neurological deficit they may less frequently be referred to hospital.⁷ The actual frequency of lacunar infarction in our population at large might therefore even have been higher. On the other hand, our hospital is the only one in the Maastricht referral area, whereas furthermore only approximately 16% of stroke patients in the Netherlands are not admitted to hospital.¹⁰² These are probably mainly rapidly lethal and rapidly reversible strokes, usually representing cerebral hemorrhage and transient ischemic attack (TIA), respectively, both of which are not included in our study. Moreover, the proportion of lacunar stroke in our series is quite similar to that in the community-based Oxfordshire Community Stroke Project,⁷ suggesting there is no major referral bias in our study. It is obvious that lacunar infarcts form a numerically important subgroup among patients with cerebral infarction. It is therefore important to distinguish this subgroup in future stroke treatment trials because they may warrant treatments different from cortical infarcts.

About 50% of the patients with a lacunar syndrome had a lacunar infarct visible on CT. Previous studies report positive CT for lacunar infarcts in 35-50%,^{7,161} while serial CT scanning, and the use of 3 mm CT slices,¹²⁰ increased the detection rate up to 76%.^{52,120} Five of twenty-nine patients (17%) with a negative CT in our study showed a lacune on a second CT scan. Obviously, this low yield does not justify repeated CT scanning in all patients with lacunar stroke just to verify the stroke was

due to lacunar infarction.

Does the natural history of patients with lacunar infarcts differ from that of patients with atherothrombotic infarcts involving the cortex? One-month case fatality rate was less and survival was better during follow-up in patients with lacunar infarction. These findings agree with those in a previous study.⁷ Our data of patients with atherothrombotic infarction were in agreement with those for cerebral infarction in general in two previous studies.^{11,107} The higher one-month case fatality rate and lower survival in patients with atherothrombotic infarction are caused by deaths due to early (transtentorial coning) and late complications. Risk of recurrent infarction was similar in patients with lacunar and atherothrombotic infarction, although the figures were small. Survival free of recurrent infarction was better in patients with lacunar infarction. More patients with lacunar infarction were ADL-independent on admission as well as after 3-6 months. This was probably due to the absence of cortical dysfunction in the lacunar infarction group. So, our data sustain the general clinical assumption that the natural history in patients with lacunar infarcts is less unfavorable than in patients with atherothrombotic infarcts involving the cortex, with regard to both survival and disability.

Of the seven recurrent infarcts in the lacunar infarction group, six were lacunar again. The two patients with recurrent infarction in the atherothrombotic cortical infarction group, had a cortical syndrome again. These findings support the hypothesis that two distinct vascular pathologies underlie lacunar infarcts and atherothrombotic infarcts involving the cortex: patients with lacunar infarcts suffer from small vessel disease occluding the small perforating arteries; and patients with atherothrombotic infarcts involving the cortex suffer from large vessel disease, with carotid thromboembolism or local atherothrombosis. This hypothesis does not imply that the two vascular pathologies are mutually exclusive; some patients may suffer from both types of infarction, like our one lacunar patient with a recurrent cortical infarct. Of the six recurrent lacunar infarcts, three were located in the contralateral hemisphere, suggesting a generalized small vessel disease in both hemispheres. Whether small and large vessel disease are independently different vasculopathies, or whether both result from one vasculopathy of which small vessel disease becomes symptomatic first,⁷ remains to be shown. Another question is how many patients with symptomatic lacunar infarction ultimately develop a lacunar state with corresponding dementia. To answer both these questions, long-term follow-up of lacunar stroke patients is required.

Isolated monoparesis is not a lacunar syndrome

3

Introduction

Pure motor stroke (PMS), one of the lacunar syndromes, was defined by Fisher and Curry in 1965 as a complete or incomplete paralysis of face, arm and leg on one side of the body.⁶⁰ Later, partial syndromes of brachiorural or faciobrachial weakness were also included in the definition of PMS, because CT revealed lacunar infarcts in patients with these partial syndromes.^{7,8} Fisher and Curry⁶⁰ suggested that a pure motor monoplegia without accompanying sensory or speech signs could be caused by a cortical infarct involving the motor cortex or by a lacunar infarct in corona radiata, internal capsule or pons. However, monoparesis was not considered as a lacunar syndrome,^{8,60} because the more restricted the neurological deficit, the more likely it had resulted from a cortical lesion in the absence of a hemianopia or higher cerebral dysfunction. Later, Fisher stated that a monoplegia is never due to occlusion of a deep penetrating branch.⁷⁰ However, isolated facial weakness,^{52,109} brachial weakness,¹³⁸ and crural weakness^{52,138,172} have been described in association with lacunar infarcts on CT. Yet, this does not imply that Fisher's original suggestion that isolated monoparesis usually results from a cortical rather than a lacunar infarct, is incorrect.

So far, no prospective study has determined whether monoparesis is usually due to cortical or lacunar infarction. To assess whether monoparesis is usually secondary to a lacunar or cortical infarct, we determined the site of infarction on CT in patients with isolated monoparesis that were part of a prospective series of 252 patients presenting with their first-ever supratentorial brain infarction.

Patients and methods

The patients were registered between July 1987 and August 1989 in a prospective registry of all patients with a first-ever supratentorial brain infarct with symptoms lasting longer than 24 hours. One of the aims using such a registry was to establish the validity of the lacunar syndromes by clinical assessment of the patients without knowledge of CT findings.

Isolated monoparesis was defined as paresis of either face, arm, or leg, without signs of cortical dysfunction (e.g. aphasia, neglect, visual field deficit), and with or without sensory disturbances.

Routine investigations included: standard blood and urine tests, electrocardiography, chest radiography, non-invasive carotid studies, and CT. Echocardiography, 24 hour-electrocardiographic (Holter) monitoring and cerebral angiography were performed in selected cases.

The following risk factors were recorded: hypertension (known hypertension treated with anti-hypertensive medication; two or more blood pressure-recordings higher than 160/90 mm Hg before stroke or at least one week after stroke), diabetes mellitus (known diabetes treated with diet and/or medication; fasting serum glucose higher than 6 mmol/l at least measured on two occasions), and history of ischemic heart disease (myocardial infarction, angina pectoris). Presence of one of the following

Table 3.1 Clinical features of the seven patients with an isolated monoparesis without signs of cortical dysfunction.

Clinical feature	Patients						
	1	2	3	4	5	6	7
Sex	M	M	F	M	F	M	M
Age (years)	39	62	73	71	70	43	54
Monoparesis							
face	-	-	-	-	-	-	-
arm	+	+	-	+	-	+	+
leg	-	-	+	-	+	-	-
CT scan							
no lesion	-	-	-	-	-	+	-
lacunar infarct	-	-	-	-	-	-	-
cortical infarct	+	+	+	+	+	-	+
Risk factors							
hypertension	-	+	+	+	-	-	-
diabetes mellitus	-	-	+	-	-	-	-
history of ischemic heart disease	-	-	+	+	-	-	-
Cardioembolic source	-	-	+	+	-	-	-
Significant ICA stenosis	-	-	-	-	-	-	-
Follow up							
complete recovery	+	+	+	+	+	+	+

cardiac sources of embolism was determined: atrial fibrillation (chronic, paroxysmal), recent myocardial infarction (less than 6 weeks), prosthetic aortic or mitral valve, endocarditis, cardiomyopathy, mitral stenosis, left ventricular aneurysm, and intraventricular thrombus.

Axial CT scans were made with a Philips Tomoscan 350 or a Siemens Somatom Plus with consecutive slices of 9 or 10 mm thickness, parallel to the orbito-meatal line.

Results

From 1 July 1987 until 1 August 1989, 252 patients with a first-ever supratentorial brain infarct were registered. Seven patients (3%; 95% CI 1-5%) had isolated monoparesis. Table 3.1 shows the clinical features of these seven patients. Five patients had isolated brachial paresis and two patients had isolated crural paresis. Paresis involved the whole limb in four patients, only the proximal part in one, and only the distal part of the limb in two patients. Two patients had slight sensory disturbances. All patients had complete recovery within 2-4 weeks. Median time



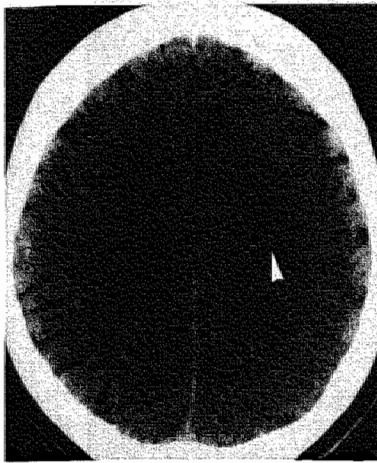

Figure 3.1 CT scan of patient 1 showing a small infarct with involvement of the cortex and subcortex in the left hemisphere (arrow). This hemisphere also contained focal cortical atrophy.

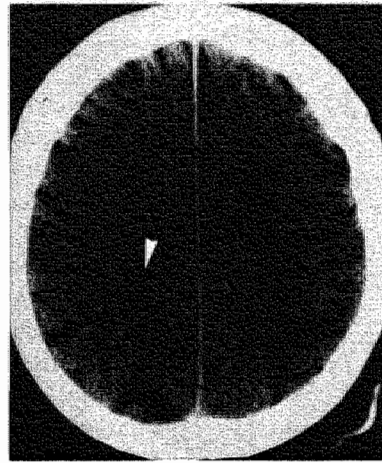

Figure 3.2 CT scan of patient 2 showing a small infarct with involvement of the cortex and subcortex in the right hemisphere (arrow).

between onset of symptoms and CT scanning was five days (range: 0 days-4 weeks). CT showed an infarct involving the cortex and adjacent subcortex (Figs. 3.1-3.6) in six patients, whereas no lesion was seen in one. All infarcts were small, and were located in the territory of the middle cerebral artery. None of the patients had lacunar infarction on CT. Two patients had a potential cardioembolic source: one had nonrheumatic atrial fibrillation, and one had left ventricular aneurysm following myocardial infarction. None of the patients had significant stenosis of the ipsilateral internal carotid artery (ICA) (diameter reduction of more than 50%).

Discussion

The corticospinal tract converges from a rather extensive sensorimotor cortex into a small tract running through the internal capsule to medullary pyramid and spinal cord. A small cortical infarct could therefore lead to monoparesis, whereas a lacunar infarct is more likely to cause more extensive neurological deficit, like faciobrachial, brachiorural, or faciobrachiorural weakness. On these anatomical grounds, Fisher^{60,70} and Bamford *et al.*⁷ suggested that monoparesis should not be considered as a lacunar syndrome. Although others have found in single cases lacunar infarction on CT as the cause of monoparesis,^{52,109,138,172} this does not contradict the concept that the lesion underlying isolated monoparesis is usually localized in the cortex.

Bogousslavsky *et al.*²⁴ studied clinical features in 380 patients with a middle cerebral artery pial territory infarct on CT selected from 1303 cases registered in the

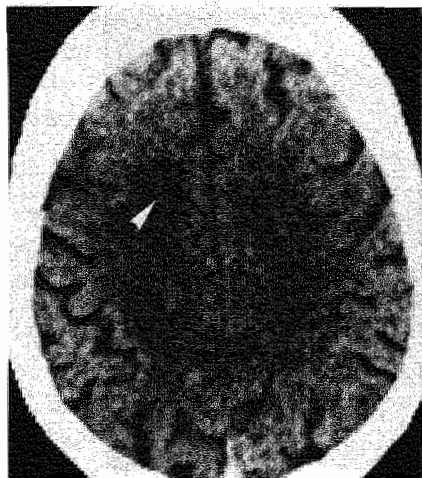

Figure 3.3 CT scan of patient 3 showing a small infarct involving the cortex in the right hemisphere (arrow).

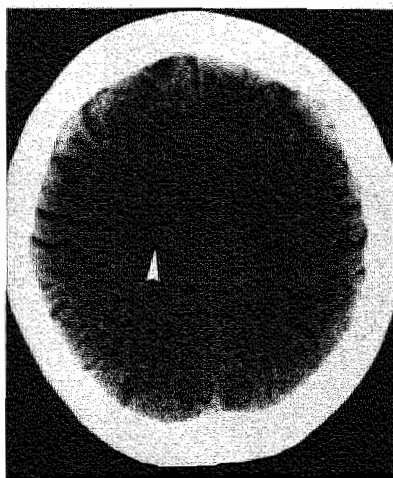

Figure 3.4 CT scan of patient 4 showing a small infarct involving the cortex in the right hemisphere (arrow).

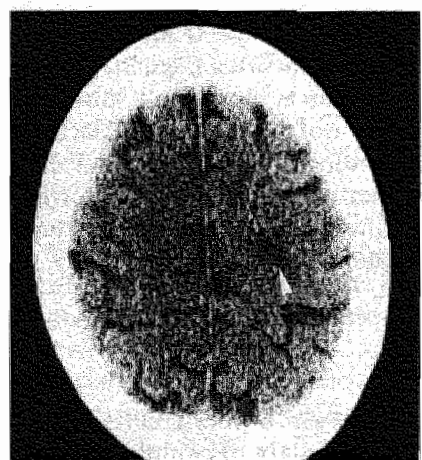

Figure 3.5 CT scan of patient 5 showing a small infarct involving the cortex in the left hemisphere (arrow).

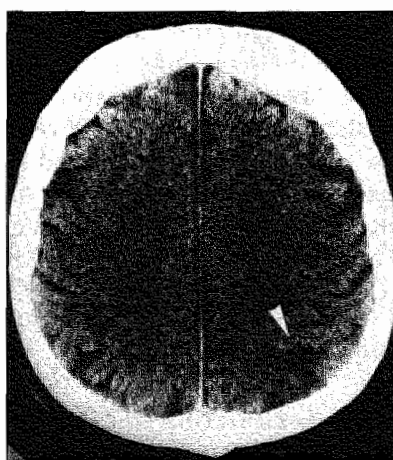

Figure 3.6 CT scan of patient 7 showing a small infarct involving the cortex in the left hemisphere (arrow).

Lausanne Stroke Registry, and found 52 (14%) with monoparesis (either face or arm). However, this study, only containing patients with cortical infarction on CT, does not exclude lacunar infarction as a possible cause of monoparesis.

We prospectively studied the validity of clinical syndromes in all first-ever

supratentorial brain infarcts, and found acute isolated monoparesis in seven of 252 consecutive patients (3%; 95% CI 1-5%). All six patients with abnormal CT had an infarct involving the cortex and adjacent subcortex on CT compatible with the symptoms, whereas none of the patients had lacunar infarction caused by occlusion of one single, deep perforating artery. Although prior studies showed that occasionally monoparesis can result from a lacunar infarct, our study demonstrates that monoparesis following cerebral infarction is rare, and usually caused by a small infarct involving the cortex.

All cortical infarcts in our six patients had similar appearance on CT: they were small and located in middle cerebral artery territory. Some of these infarcts (*Figs. 3.1-3.3*) could be interpreted as watershed infarcts, but none of the patients had experienced prior hypotension. The size of the infarcts indicates that they were caused by occlusion of a small cortical branch from the middle cerebral artery.

All our patients with monoparesis had a favourable prognosis with complete recovery within two to four weeks. Probably edema or the penumbra phenomenon might initially have been the major cause of the symptoms and signs.

Because the lacunar syndromes usually result from the occlusion of one, deep penetrator,^{8,70} we conclude that isolated monoparesis is not a lacunar syndrome.

Cardiac and carotid embolism are unlikely causes of lacunar infarction

4

Introduction

Lacunar infarctions constitute an important subgroup^{7,8,64,70,152,153} representing between 13 and 25% of all cerebral infarcts.^{7,23,89,129,151,174} Recently we found that 41% of all prospectively registered patients with a first-ever supratentorial brain infarct had lacunar infarction (see Chapter 2). It is important to define their pathogenesis because they may warrant treatments different from infarcts involving the cerebral cortex.^{194,219}

The lacunar hypothesis suggests that symptomatic lacunar infarcts usually present with specific lacunar syndromes, and that they are usually caused by a distinct vasculopathy of the small perforating arteries.⁸ A high positive predictive value (94%) of the lacunar syndromes in diagnosing lacunar infarction was established in a prospective community-based study.⁷ We found positive and negative predictive values of 90 and 97%, respectively (see Chapter 2), showing that the lacunar syndromes are indeed a good or even excellent clinical test to diagnose lacunar infarction.

The second part of the lacunar hypothesis is more difficult to investigate. There are few pathological studies because of the low early case fatality rate.^{64,69} Therefore, we have to turn to clinical studies to further elucidate the pathogenesis: establishing the frequency of potential cardiac and carotid sources of embolism would indirectly lead to more insight into the importance of small vessel disease underlying lacunar infarction. Some authors suggested the possibility of cardiac embolism in patients with lacunar infarction.^{169,189} However, in a recent community-based study, it was shown that lacunar infarcts are very unlikely caused by cardiac embolism.¹³⁷ Some proposed that lacunar infarction may also be caused by artery-to-artery embolism from the carotid artery,^{80,161,169} thus arguing against the second part of the lacunar hypothesis. Others did not find carotid embolism as an usual cause of lacunar infarction.^{119,163,205} However, these studies on carotid embolism in lacunar infarction used selected groups of patients^{80,119,161,163,169} or criteria for patient-selection were not specified.²⁰⁵ Possible carotid embolism should be studied in a prospective series of all lacunar infarction patients without patient-selection.

Considering the hypothesis that lacunar infarction is usually caused by small vessel disease, the frequency of cardiac and carotid sources of embolism should be lower in patients with lacunar infarcts as compared to patients with cortical infarcts. The aim of the present study is to test this hypothesis by comparing the frequency of both cardiac and carotid sources of embolism, as well as the frequency of vascular risk factors, between a well-defined prospective series of patients with a first-ever lacunar and those with an infarct involving the cortex.

Patients and methods

The patients were registered between July 1987 and August 1989 in a prospective registry of all patients with a first-ever supratentorial brain infarct with symptoms lasting longer than 24 hours.

Lacunar infarction was defined as a case of a lacunar syndrome in which CT findings were compatible with cerebral infarction due to occlusion of one single perforating artery,⁷ i.e. a subcortical, small, sharply margined hypodense lesion with diameter smaller than 20 mm, or if no specific lesion was visible on CT. All patients underwent CT examination. We distinguished four lacunar syndromes: pure motor stroke (PMS), sensorimotor stroke (SMS), pure sensory stroke (PSS) and ataxic hemiparesis (AH; including dysarthria-clumsy hand cases)^{7,70} (see also Appendix).

Infarction involving the cortex was defined as a case of a cortical syndrome, i.e. a unilateral motor or sensory deficit, or both, in combination with signs of cortical dysfunction (e.g. aphasia, visual field deficit, visual spatial disturbances, apraxia, neglect or agnosia), in which CT findings or autopsy were compatible with infarction involving the cortex, or if no specific lesion was visible on CT. Patients with large subcortical infarction were also included in this group, because pathogenesis is similar to infarction involving the cortex^{16,134,189} (see also Chapter 7). Seven patients (5%) had neither CT nor autopsy. Infarcts involving the cortex were divided into two groups by presumed cause: cardioembolic and atherothrombotic. Cardioembolic infarction was defined as an infarct involving the cortex in the presence of one of the following cardiac sources of embolism: atrial fibrillation (chronic, paroxysmal), recent myocardial infarction (less than 6 weeks), prosthetic aortic or mitral valve, endocarditis, cardiomyopathy, mitral stenosis, left ventricular aneurysm, and intraventricular thrombus. Atherothrombotic infarction was defined as an infarct involving the cortex, with no other apparent cause than large vessel disease, i.e. atherothrombosis or artery-to-artery embolism.

Routine investigations included standard blood and urine tests, electrocardiography, chest radiography, non-invasive carotid studies, and CT. Non-invasive carotid studies consisted of multi-gate pulsed Doppler with spectral frequency analysis, Duplex scanning, or continuous-wave Doppler. Echocardiography, 24 hour-electrocardiographic (Holter) monitoring and cerebral angiography were performed in selected cases.

The following risk factors were recorded: hypertension (known hypertension treated with anti-hypertensive medication; two or more blood pressure-recordings of higher than 160/90 mm Hg before stroke or at least one week after stroke), diabetes mellitus (known diabetes treated with diet and/or medication; fasting serum glucose higher than 6 mmol/l at least measured on two occasions), and history of ischemic heart disease (myocardial infarction, angina pectoris).

We compared the frequency of potential cardioembolic sources between the lacunar infarction group and cortical infarction group and the frequency of significant stenosis of the ipsilateral ICA (diameter reduction of more than 50%) as a potential embolic source, between the lacunar infarction group and atherothrombotic infarction group (thus excluding the cardioembolic infarction group in the last comparison).

Differences between the two groups were analyzed using odds ratios with 95% CI,^{76,157,188} and chi-squared test with Yates correction.

Table 4.1 Frequency of potential cardioembolic sources in patients with lacunar and cortical infarction. An OR less than 1 indicates that the cardiac source of embolism is less frequent in the lacunar infarction group.

Cardiac sources of embolism	Lacunar infarction n=103 (%)	Cortical infarction n=144 (%)	OR	95% CI	p*
NRAF	10 (10)	43 (30)	0.25	0.12-0.53	<0.001
Other	5 (5)	7 (5)	1.00	0.31-3.24	NS
Total	15 (15)	50 (35)	0.32	0.17-0.61	<0.001

* chi-squared test with Yates correction

Results

From 1 July 1987 until 1 August 1989, 103 patients with a lacunar infarct and 144 patients with an infarct involving the cortex were registered. Among the patients with an infarct involving the cortex, 50 had cardioembolic and 94 atherothrombotic infarction. In the lacunar infarction group there were 57 males (55.3%) and 46 females with a mean age of 67.2 (SD 10.3) years. In the cortical infarction group there were 78 males (54%) and 66 females with a mean age of 71.2 (SD 12.4) years, while in the atherothrombotic infarction-group there were 59 males (62.8%) and 35 females with a mean age of 69.7 (SD 13.0) years.

In the lacunar infarction group, angiography was performed in 17 patients (17%). Non-invasive carotid studies were not performed in 17 patients (17%) because they were too ill to cooperate adequately. Angiography was performed in 10 patients (11%) of the atherothrombotic infarction group. Non-invasive carotid studies were not performed in 19 of these patients (20%) for the same reasons as in the lacunar infarction group. Overall, 82% of all patients had non-invasive carotid study of which 86% had either multi-gate pulsed Doppler or Duplex scanning, and 14% continuous-wave Doppler.

A cardiac source of embolism was significantly more common in the cortical infarction group (*Table 4.1*). The difference was caused by a statistically significant higher frequency of nonrheumatic atrial fibrillation (NRAF) in the cortical infarction group. The numbers of other cardiac sources were too small to allow conclusions on separate causes.

Ipsilateral ICA stenosis of more than 50% was significantly more frequent in patients with atherothrombotic cortical infarction compared with the lacunar stroke patients (*Table 4.2*). Stenosis of more than 50% of the contralateral ICA was found in 6 patients (7.0%) with lacunar infarction, and in 10 patients (13.3%) with atherothrombotic cortical infarction. Prevalence of remaining risk factors did not differ between patients with lacunar and atherothrombotic cortical infarction (*Table 4.2*).

Table 4.2 Frequency of risk factors in patients with lacunar and atherothrombotic infarction.

Risk factors	Lacunar infarction n=103 (%)	Athero- thrombotic infarction n=94 (%)	OR	95% CI	p**
Significant ICA stenosis*	11 (13)	28 (37)	0.35	0.16-0.76	<0.001
Hypertension	51 (50)	35 (37)	1.65	0.94-2.91	NS
Diabetes mellitus	28 (27)	25 (27)	1.03	0.55-1.93	NS
Hypertension and diabetes mellitus	15 (15)	9 (10)	1.61	0.67-3.87	NS
History of ischemic heart disease	27 (26)	34 (36)	0.63	0.34-1.16	NS

* lacunar infarction n=86; atherothrombotic infarction n=75 (see text)

** chi-squared test with Yates correction

Discussion

Lacunar infarction is caused by occlusion of one single perforating artery.^{7,8,69,70} At autopsy Fisher found in most cases small vessel vasculopathy,^{60-64,67-69,150} which he associated with hypertension.⁶⁴ However, hypertension is the most important risk factor for all types of ischemic stroke,^{190,220} and many patients with lacunar infarction do not have hypertension.^{81,118} A problem is that hypertension has not been uniformly defined in the literature. Many studies used blood-pressure recordings shortly after stroke, which not always reliably reflect pre-stroke levels.¹⁹² However, pre-stroke measurements are not always available. In those cases, we used blood-pressure measurements at least one week after stroke, when blood-pressure has levelled off to pre-stroke values.³ Our data agree with those from the Oxfordshire Community Stroke Project, where no differences in hypertension between patients with lacunar infarction and carotid artery distribution infarction involving the cortex were found.¹³⁷ Obviously, hypertension is an important but rather non-specific and not a unique risk factor in lacunar infarction. Diabetes mellitus can cause small vessel arteriolopathy, especially in the retina and kidney, and might therefore be an important risk factor for lacunar infarction. We, as others,¹³⁷ did not find a difference in the frequency of diabetes mellitus between both groups. Weisberg reported, in preliminary data, that the combination of diabetes and hypertension is a major risk factor for lacunar infarction,²¹⁹ but we could not confirm this.

The aim of our study was to test the hypothesis that lacunar infarction is usually caused by small vessel disease. Therefore, we expected the frequency of cardiac and carotid sources of embolism to be lower in patients with lacunar infarcts as compared to patients with infarcts involving the cortex. Embolism as a possible cause of lacunar

infarction was assumed by Fisher in two of his cases, but an embolic source was not found.⁶⁹ Some previous studies reported a potential cardioembolic source in up to 17% of patients with lacunar infarction.^{80,85,151,164,169,217} Should a potential cardioembolic source in patients with lacunar infarction be considered as the cause of the infarct, or just as a coincidental finding? The frequency of the most prevalent potential cardioembolic source, viz. nonrheumatic atrial fibrillation, did not differ between patients with lacunar infarction and hospital control subjects.⁷³ In a recent retrospective study, we found non-rheumatic atrial fibrillation to be approximately five times more frequent in patients with infarcts involving the cortex than in lacunar stroke patients, whereas the frequency did not differ between patients with lacunar stroke and primary intracerebral hemorrhage.¹⁴⁷ In our present study, a potential cardiac source of embolism was approximately three times more frequent in the cortical infarct group than in the lacunar infarct group. Similar findings were also reported by others.^{137,138} This indicates that a potential cardioembolic source should generally be considered as a coincidental finding in patients with lacunar infarction; especially non-rheumatic atrial fibrillation is likely only a marker of generalized atherosclerosis in most cases. Considering that possible cardioembolic sources are only coincidental in patients with lacunar infarction, it is doubtful whether these patients should undergo extensive cardiac investigations or should be anticoagulated in the presence of one of these cardioembolic sources.

Could lacunar infarcts be caused by emboli from atherosclerotic carotid artery disease? Determining the frequency of carotid artery disease in patients with lacunar infarcts could indirectly offer insight into this problem. Kappelle *et al.* reviewed 11 retrospective studies in which the overall mean proportion of "operable ICA lesions" in patients with lacunar infarction was 22%.¹¹⁹ However, most of these studies were retrospective and only a few selected patients underwent angiography, whereas definition of "operable ICA lesions" was unclear in most studies.^{5,52,53,81,85,138,169,172,216,217,221} In all prospective studies with angiography or carotid Doppler ultrasonography in patients with lacunar infarction, a minority of patients had carotid stenosis.^{80,119,163,205} However, most of these studies used selected groups of patients: only patients selected for angiography because they were found fit for carotid surgery,¹¹⁹ exclusion of lacunar patients with a potential cardioembolic source,^{119,163} or criteria for patient-selection were not specified.²⁰⁵ We aimed to study carotid disease in patients with lacunar infarction in general, and not only in those selected for angiography. Therefore, and in order not to be biased by using historical controls, we used non-invasive studies and compared the findings in a well-defined prospective and consecutive series of patients with lacunar infarction and patients with non-cardioembolic infarction involving the cortex. The fact that approximately 20% of our patients had not undergone non-invasive carotid studies unlikely led to a bias, because the number of patients without non-invasive carotid studies was similar in both groups, as were the reasons for not performing these tests. Doppler ultrasonography is a reliable technique for measuring carotid artery lesions.³⁴ Small lesions might be missed but an increased incidence of stroke is particularly reported in severe carotid stenosis.^{34,162} We found that significant carotid stenosis was three times more prevalent in patients with infarction involving the cortex as compared to patients with lacunar infarction.

These results support the view that carotid embolism is an unlikely cause of lacunar infarction. About 11% of neurologically asymptomatic patients have asymptomatic extracranial arterial disease,¹⁰¹ whereas angiography in healthy people sometimes showed carotid stenosis.^{55,94} Therefore, carotid lesions in patients with lacunar infarction most likely are a coincidental marker of generalized atherosclerosis. The finding of 7% of our patients with lacunar infarction having a significant stenosis of the contralateral carotid artery is in line with this view. Therefore, we think that generally these patients should not undergo angiography and possibly carotid endarterectomy.

Our findings support the hypothesis that pathogenesis underlying lacunar infarction is different from that in infarcts involving the cortex. Potential cardiac and carotid sources of embolism are significantly less frequent in patients with lacunar infarction than in patients with infarction involving the cortex. Both these sources of embolism are probably only coincidental in patients with lacunar infarcts, supporting indirectly the hypothesis that a small vessel disease underlies lacunar infarctions. Analysis of other risk factors showed no differences between both groups. What determines whether (mainly) small or (mainly) large vessels, or both, will become affected in the presence of these risk factors remains unclarified.

Leuko-araiosis and lacunar infarcts usually result from small vessel disease

Introduction

Periventricular diffuse white matter lucencies on CT, so called leuko-araiosis,⁹¹ have been described in normal subjects,^{113,173,197} in patients with stroke²² or with vascular risk factors, and in various types of dementia.^{29,32,79,113,124,139,140,170,173,178,198} Autopsy studies related leuko-araiosis to small vessel disease.^{32,48-50,79,124,140,178} Small vessel disease is also considered as the major cause of lacunar infarction.^{64,70} If lacunar infarction and leuko-araiosis are both caused by small vessel disease, leuko-araiosis would be more prevalent in patients with lacunar infarction than in patients with infarction involving the cortex.

The aim of this prospective clinical study was to test this hypothesis by comparing the frequency of leuko-araiosis between patients with a first-ever lacunar infarction and those with infarction involving the cortex. Furthermore, we have performed a risk factor analysis in patients with and without leuko-araiosis.

Patients and methods

The patients were registered between July 1987 and August 1989 in a prospective registry of all patients with a first-ever supratentorial brain infarct with symptoms lasting longer than 24 hours.

Lacunar infarction was defined as a case of a lacunar syndrome in which CT findings were compatible with cerebral infarction due to occlusion of one single perforating artery,⁷ i.e. a subcortical, small, sharply margined hypodense lesion with diameter smaller than 20 mm, or if no specific lesion was visible on CT. We distinguished four lacunar syndromes: pure motor stroke (PMS), sensorimotor stroke (SMS), pure sensory stroke (PSS) and ataxic hemiparesis (AH; including dysarthria-clumsy hand cases)^{7,70} (see also Appendix).

Infarction involving the cortex was defined as a case of a cortical syndrome, i.e. a unilateral motor or sensory deficit, or both, in combination with signs of cortical dysfunction (e.g. aphasia, visual field deficit, visual spatial disturbances, apraxia, neglect or agnosia), in which CT findings or autopsy were compatible with infarction involving the cortex, or if no specific lesion was visible on CT. Infarcts involving the cortex were divided into two groups by presumed cause: cardioembolic and atherothrombotic. Cardioembolic infarction was defined as an infarct involving the cortex in the presence of one of the following cardiac sources of embolism: atrial fibrillation (chronic, paroxysmal), recent myocardial infarction (less than 6 weeks), prosthetic aortic or mitral valve, endocarditis, cardiomyopathy, mitral stenosis, left ventricular aneurysm, and intraventricular thrombus. Atherothrombotic infarction was defined as an infarct involving the cortex with no other apparent cause than large vessel disease, i.e. atherothrombosis or artery-to-artery embolism.

Routine investigation included standard blood and urine tests, electrocardiography, chest radiography, non-invasive carotid studies, and CT. Non-invasive carotid studies consisted of multi-gate pulsed Doppler with spectral frequency analysis, Duplex scanning, or continuous-wave Doppler. Echocardiography, 24 hour-electrocardio-

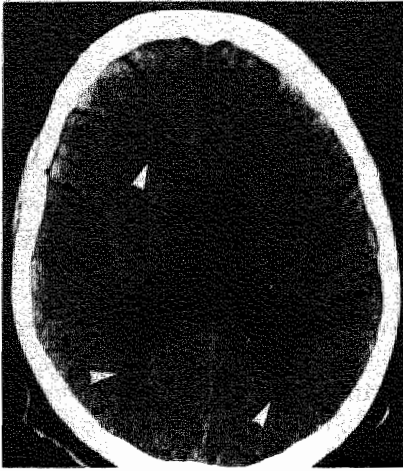

Figure 5.1 CT scan of a 69 year old patient showing leuko-araiosis. Arrows point to the periventricular hypodensities in the white matter.

graphic (Holter) monitoring and cerebral angiography were performed in selected cases.

The following risk factors were recorded: hypertension (known hypertension treated with anti-hypertensive medication; two or more blood pressure-recordings of higher than 160/90 mm Hg before stroke or at least one week after stroke), diabetes mellitus (known diabetes treated with diet and/or medication; fasting serum glucose higher than 6 mmol/l at least measured on two occasions), and history of ischemic heart disease (myocardial infarction, angina pectoris). We also determined the frequency of significant stenosis of the ICA (diameter reduction of more than 50%).

Leuko-araiosis was defined as focal or diffuse hypodensities in the periventricular or deep white matter, without involving the cortex, and not compatible with infarction (*Fig.5.1*). We distinguished three grades of leuko-araiosis with increasing extensiveness:

Grade 1. Hypodensities around the frontal or occipital horns or both.

Grade 2. Hypodensities around frontal and occipital horns, and in region of cella media and centrum semiovale.

Grade 3. Extensive hypodensities in nearly the entire white matter.

Axial CT scans were made with a Philips Tomoscan 350 or a Siemens Somatom Plus with consecutive slices of 9 or 10 mm thickness, parallel to the orbito-meatal line. The CT scans were independently reviewed by two neurologists. Interobserver agreement for the assessment of leuko-araiosis on CT was determined and the results were analyzed using kappa-statistics.¹⁸⁶

Dichotomous variables were analyzed using odds ratios with 95% CI,^{76,157,188} and chi-squared test with Yates correction. Two sample t test was used for analysis of continuous variables (mean age).

Table 5.1 Distribution of the three grades of leuko-araiosis (LA) among patients with lacunar and cortical infarction.

Grade of LA	Lacunar infarction n=30 (%)	Cortical infarction		Total n=54 (%)
		Atherothrombotic infarction n=13 (%)	Cardioembolic infarction n=11 (%)	
Grade 1	16 (54)	9 (69)	7 (64)	32 (58)
Grade 2	10 (33)	4 (31)	4 (36)	14 (33)
Grade 3	4 (13)	0 (0)	0 (0)	4 (9)

Results

From 1 July 1987 until 1 August 1989, 103 patients with a lacunar infarct and 144 patients with an infarct involving the cortex were registered. Among the patients with an infarct involving the cortex, 50 had cardioembolic and 94 atherothrombotic infarction.

In the patients with lacunar infarction, 3 CT scans could not be reviewed reliably because of minor quality. In the patients with infarction involving the cortex, 16 CT scans could not be reviewed because of either minor quality or because CT had not been performed (7 patients). Therefore, 100 patients with lacunar infarction and 128 patients with infarction involving the cortex (47 with cardioembolic and 81 with atherothrombotic infarction) entered the study. The two observers agreed in 220 of 234 reviewed CT scans. Interobserver agreement was good, with corresponding kappa of 0.84.

Of the 228 patients, fifty-four (24%; 95% CI 19-30%) had leuko-araiosis. In the lacunar infarction group, 30 patients (30%; 95% CI 21-39%) had leuko-araiosis, and in the cortical infarction group 24 patients (19%; 95% CI 12-26%). Among the cortical infarction group, 11 patients (23%; 95% CI 11-35%) with cardioembolic and 13 (16%; 95% CI 8-24%) with atherothrombotic infarction had leuko-araiosis.

Patients with lacunar infarction had significantly more often leuko-araiosis than patients with infarction involving the cortex (OR 1.82; 95% CI 1.00-3.45; $p=0.05$). Leuko-araiosis was significantly more frequent in lacunar infarct patients than in atherothrombotic infarct patients (OR 2.24; 95% CI 1.08-4.65; $p<0.05$), whereas lacunar infarct patients had no more leuko-araiosis than cardioembolic infarct patients (OR 1.40; 95% CI 0.63-3.13). The frequency of leuko-araiosis did not differ significantly between cardioembolic and atherothrombotic cortical infarct patients (OR 1.60; 95% CI 0.65-3.93).

Most patients (60%) had grade 1 leuko-araiosis (Table 5.1). Grade 3 leuko-araiosis was only present in the lacunar infarction group. Risk factor-analysis is shown in Table 5.2. Overall, patients with leuko-araiosis were significantly older ($p<0.001$), and

Table 5.2 Clinical features and frequency of risk factors in patients with and without leuko-araiosis (LA). An OR greater than 1 indicates that the risk factor is more prevalent in the group with LA.

Clinical features/ risk factor	LA present n=54 (%)	LA absent n=174 (%)	OR	95% CI	p*
Mean age	74	67			<0.001
Female	32 (58)	75 (43)	1.92	1.03-3.57	<0.05
Hypertension	26 (48)	77 (44)	1.17	0.64-2.15	NS
Diabetes Mellitus	11 (20)	49 (28)	0.65	0.31-1.36	NS
History of ischemic heart disease	19 (35)	58 (33)	1.09	0.57-2.07	NS
Significant ICA stenosis**:					
unilateral	6 (15)	30 (21)	0.66	0.25-1.72	NS
bilateral	3 (8)	7 (5)	1.56	0.38-6.34	NS
uni- or bilateral	9 (23)	37 (26)	0.82	0.35-1.91	NS

* two sample t test (mean age) or chi-squared test with Yates correction

** LA present n=40; LA absent n=142

more were female (59%; OR 1.92; 95% CI 1.03-3.57; $p<0.05$). There were no significant differences in frequency of risk factors between patients with and without leuko-araiosis.

Discussion

The frequency of leuko-araiosis in consecutive CT series of all kinds of patients ranged from 0.1% to 8%.^{87,124,139,145,170,212} Leuko-araiosis was found in 24% (95% CI 19-30%) of our patients with cerebral infarction, which confirms the prior suggested relationship of leuko-araiosis with stroke.^{111,113}

Our analysis showed that leuko-araiosis is associated with increasing age and female sex, whereas the frequency of vascular risk factors did not differ between patients with and without leuko-araiosis. Other studies also demonstrated that the frequency of leuko-araiosis increases with age.^{79,104,124} We have no explanation for the fact that the leuko-araiosis group contained more females. Although most studies reported a high frequency of hypertension in patients with leuko-araiosis,^{22,32,87,104,123,124} we did not find that hypertension was associated with leuko-araiosis in stroke patients. An explanation might be that hypertension as a risk factor for leuko-araiosis is not detected in a group of patients, like stroke patients, in whom hypertension is already highly prevalent.

Our finding that leuko-araiosis was significantly more frequent in patients with lacunar infarction than in those with infarction involving the cortex, particularly the

patients suffering from atherothrombotic infarction, supports the hypothesis that leuko-araiosis like lacunar infarction is mainly caused by small vessel disease. Other authors also reported an association between leuko-araiosis and small vessel disease in stroke patients.¹⁰⁴ In previous reports, lacunar infarcts were seen on CT in patients with leuko-araiosis.^{22,111,113,123} Small vessel disease was found at autopsy by Fisher in patients with lacunar infarction.^{64,69} Autopsy in patients with leuko-araiosis showed a small vessel disease with hyalinization and segmental fibrinoid arterial degeneration of the small perforating arteries, lacunes, cystic lesions and demyelination.^{32,50,79,87,124,140,178} Small vessel disease probably leads to chronic ischemia in the arterial border zones between the diseased penetrating arteries and the small cortical vessels, resulting in demyelination and gliosis of this periventricular white matter, visible as leuko-araiosis on CT. Fazekas *et al.* found indeed a reduced white matter blood flow, measured with a Xenon-133 method, in patients with white matter lesions on MRI.⁵⁶

The frequency of leuko-araiosis in our study did not differ between the patients with cardioembolic infarction and those with lacunar infarction. An explanation might be that these patients have chronic hemodynamic disorders caused by the cardiac disease, leading to hypoperfusion of the periventricular white matter. This last explanation is supported by the studies of De Reuck *et al.*, who hypothesized that hypoperfusion of the periventricular arterial border zones can result from hemodynamic disorders, probably in an already compromised circulation in the territory of the deep perforating vessels.⁴⁸⁻⁵⁰

In conclusion, small vessel disease causing lacunar infarction might also lead to leuko-araiosis. Leuko-araiosis is associated with mental impairment and dementia.¹⁹⁷ More studies on small vessel disease are therefore important because this could provide the possibility of prevention of multiple lacunar infarcts and dementia.

Two clinically distinct lacunar stroke entities

6

Introduction

Lacunar infarcts are small infarcts located deeply in the brain, or in the brainstem.⁵⁹ They are caused by small vessel disease occluding a small perforating artery.^{64,69,70} At autopsy, Fisher distinguished two types of small vessel disease: lipohyalinosis, mainly found in hypertensive patients with small, multiple, and usually asymptomatic lacunes; and microatheromatous disease, which mainly occurred in cases with larger, usually single symptomatic lacunes.^{64,69,70} Also related to small vessel lipohyalinosis are periventricular white matter hypodensities visible on CT, so called leuko-araiosis, which are associated with mental impairment and dementia.^{32,50,79,87,91,197,212} Because lipohyalinosis is an important cause of both multiple lacunar infarcts and leuko-araiosis,^{32,50,64,69,87} it would be most important to distinguish this vasculopathy from microatheromatous disease during life.

We hypothesize that if these two types of small vessel disease also manifest themselves separately during life, we should be able to recognize two lacunar stroke entities. We therefore investigated, in a prospective stroke registry using clinical and CT findings, whether lacunar stroke patients with one or more asymptomatic lacunar infarcts, and those with only one symptomatic lacunar infarction represent two distinct lacunar stroke entities, probably reflecting lipohyalinosis and microatheromatous disease, by comparing the frequency of vascular risk factors and leuko-araiosis between both these groups. Furthermore, if indeed two lacunar stroke entities can be distinguished, we determined whether location, involved vascular territory, and volume differed between the asymptomatic and symptomatic lacunar infarcts.

Patients and methods

The patients were registered between July 1987 and August 1989 in a prospective registry of all patients with a first-ever supratentorial brain infarct with symptoms lasting longer than 24 hours. All patients had an axial CT examination, which was made with a Philips Tomoscan 350 or a Siemens Somatom Plus with consecutive slices of 9 or 10 mm thickness, parallel to the orbito-meatal line.

Symptomatic lacunar infarction was defined as a case of a lacunar syndrome in which CT findings were compatible with cerebral infarction due to occlusion of one single perforating artery,⁷ i.e. a subcortical, small, sharply margined hypodense lesion with diameter smaller than 20 mm, or if no specific lesion was visible on CT.

In asymptomatic lacunar infarction, the lacunar infarct was not considered compatible with the clinical signs and symptoms: that is, either at least one lacunar infarct in the contralateral (clinical asymptomatic) hemisphere, or at least two ipsilateral lacunar infarcts, or both.

The following risk factors were recorded: hypertension (known hypertension treated with anti-hypertensive medication; two or more blood pressure-recordings of higher than 160/90 mm Hg before stroke or at least one week after stroke), diabetes mellitus (known treated diabetes; fasting serum glucose higher than 6 mmol/l at least measured at two occasions), and history of ischemic heart disease (myocardial

Table 6.1 Clinical features, vascular risk factors, and leuko-araiosis in lacunar infarct patients with and without asymptomatic lacunar infarcts (AS LACI). An OR greater than 1 indicates that the risk factor is more frequent in the AS LACI group.

Clinical features/ Risk factor	Patients with AS LACI n = 21 (%)	Patients without AS LACI n = 79 (%)	OR	95% CI	p*
Mean age (yr)	69	67			NS
Men	10 (48)	42 (53)	0.80	0.31 - 2.09	NS
Hypertension	15 (72)	34 (43)	3.31	1.16 - 9.43	<0.05
Diabetes mellitus	6 (29)	21 (27)	1.11	0.38 - 3.24	NS
History of ischemic heart disease	8 (38)	19 (24)	1.94	0.70 - 5.39	NS
Leuko-araiosis	15 (72)	15 (19)	10.67	3.81 - 32.10	<0.001

* two sample t test (mean age) or chi-squared test with Yates correction

infarction, angina pectoris).

The lacunar infarcts were localized by means of an atlas comparing anatomic slices with standard CT slices.¹²⁸ We distinguished the following locations: internal capsule (anterior limb (ICAL), posterior limb (ICPL)), corona radiata (CR), lentiform nucleus (LN), thalamus (Th), and caudate nucleus (CN).

We distinguished four vascular territories using Damasio's brain templates⁴³: medial striate arteries (MSA), lateral striate or lenticulostriate arteries (LSA), anterior choroidal artery (ACA), and thalamoperforant arteries (TPA).

Infarct volume was estimated according to Nelson *et al.*¹⁶¹: the length and width of the infarct was measured at right angles. The product was multiplied by thickness and number of affected slices, and divided by two.

Leuko-araiosis was defined as focal or diffuse hypodensities in the periventricular or deep white matter, without involving the cortex, and not compatible with infarction.¹⁹⁸

CT scans were reviewed independently by two neurologists. The presence of lacunar infarcts, and of leuko-araiosis on CT was determined separately in two sessions. Interobserver agreement for the assessment of leuko-araiosis on CT was determined and the results were analyzed using kappa-statistics.¹⁸⁶ In case of disagreement on the presence of an infarct or leuko-araiosis, CT was regarded as negative.

Dichotomous variables were analyzed by means of odds ratios (OR) with 95% CI,^{157,188} and chi-squared test with Yates correction. Two sample t test was used for analysis of continuous variables.

Table 6.2 Location, involved vascular territory, and volume of the asymptomatic (AS LACI) and symptomatic (S LACI) lacunar infarcts. For abbreviations, see text.

Parameter	AS LACI n=24 (%)	S LACI n=54 (%)	OR	95% CI	p*
Location					
ICPL	2 (8)	19 (35)	0.17	0.04 - 0.80	<0.05
ICAL/CN	11 (46)	5 (9)	8.29	2.45 -28.11	<0.001
LN	2 (8)	6 (11)	0.73	0.17 - 3.07	NS
CR	8 (33)	22 (41)	0.73	0.27 - 2.00	NS
Th	1 (4)	2 (4)	1.13	0.10 -13.10	NS
Vascularisation					
MSA	6 (25)	5 (9)	3.27	0.88 -12.19	NS
LSA	12 (50)	11 (20)	3.91	1.38 -11.05	<0.025
ACA	5 (21)	36 (67)	0.13	0.04 - 0.41	<0.001
TPA	1 (4)	2 (4)	1.13	0.10 -13.10	NS
Volume					
mean (ml)	0.20	1.12			<0.001
95% CI	0.12 - 0.28	0.87 - 1.37			
range	0.02 - 0.81	0.07 - 3.69			

* two sample t test (mean volume) or chi-squared test with Yates correction

Results

One hundred and three patients with lacunar infarction were registered. We excluded three patients because CT quality was insufficient. Interobserver agreement for the assessment of leuko-araiosis on CT was good with corresponding kappa of 0.84.

Twenty-one patients (21%; 95% CI 13-29%) also had one or more asymptomatic lacunar infarcts, whereas 79 patients had only one symptomatic lacunar infarct. Mean age and male/female ratio did not differ between the patients with and without asymptomatic lacunar infarction (Table 6.1). Patients with asymptomatic lacunar infarction had significantly more often leuko-araiosis and hypertension. Prevalence of the remaining risk factors did not differ between both groups.

For further analysis of location, involved vascular territory, and volume of the symptomatic and asymptomatic lacunar infarcts, three patients who had two lacunar infarcts on the symptomatic side, were excluded because it was not known which of the two infarcts was the symptomatic one. In 54 of the remaining 97 patients, CT showed one symptomatic lacunar infarct (43 patients had no symptomatic infarct visible on CT), and 24 asymptomatic lacunar infarcts in 21 patients. Locations of the 54 symptomatic lacunar infarcts differed from the 24 asymptomatic ones (Table 6.2): 19 (35%) of the symptomatic infarcts were located in the posterior limb of internal capsule versus 2 (8%) of the asymptomatic infarcts; 11 (46%) of the asymptomatic

infarcts were located in anterior limb of internal capsule and caudate nucleus versus 5 (9%) of the symptomatic infarcts. The frequency of the other involved locations did not differ between both groups. The frequency of the involved vascular territories in the symptomatic and asymptomatic lacunar infarcts did also differ (Table 6.2): anterior choroidal artery-territory was involved in almost 70% of the symptomatic infarcts, whereas the lateral and medial striate arteries were involved in 75% of the asymptomatic infarcts. Moreover, we found that the symptomatic lacunar infarcts were significantly larger than the asymptomatic lacunar infarcts (Table 6.2).

Discussion

The findings support our hypothesis that two distinct lacunar stroke entities can be broadly distinguished during life: lacunar stroke patients with the usual vascular risk factors and a single, symptomatic lacunar infarct without leuko-araiosis; and patients with multiple lacunar infarcts, a high frequency of hypertension and leuko-araiosis. Prior autopsy studies in a limited number of patients showed that leuko-araiosis and small, multiple, and usually asymptomatic lacunar infarcts were related to small vessel lipohyalinosis, whereas large, single, and usually symptomatic lacunar infarcts were caused by microatheromatous disease.^{32,50,64,69,87} Therefore, our two distinct lacunar stroke entities likely reflect indeed these two types of cerebral small vessel disease: patients with multiple lacunar infarcts and leuko-araiosis probably have lipohyalinosis, and those with a single, symptomatic lacunar infarct without leuko-araiosis probably have microatheromatous disease. Our finding that the asymptomatic lacunar infarcts were significantly smaller and differed from the symptomatic ones in location and involved vascular territory, further supports the notion that asymptomatic and symptomatic lacunar infarcts are caused by two different types of cerebral small vessel disease.

However, our hypothesis, which is based on clinical and radiological data, has to be confirmed in autopsy studies, but regarding the low early case fatality rate of lacunar stroke patients such studies will remain difficult to perform. Fisher found both types of small vessel disease at autopsy in one patient.⁶⁴ This might also have been the case in some of our patients because the patients with asymptomatic lacunar infarcts also had one symptomatic lacunar infarct. Therefore, this group with presumed lipohyalinosis is probably mixed with some patients with presumed microatheromatous disease. Not every patient in the asymptomatic lacunar infarct group had hypertension or leuko-araiosis, which may indicate that some asymptomatic lacunes may be caused by microatheromatous disease.

The asymptomatic lacunar infarcts in our study were predominantly located in the frontal parts of the deep regions. These findings are in accordance with those of Ishii *et al.*¹¹⁵ who found in 30 autopsy cases of vascular dementia with a lacunar state, diffuse softening of the white matter and multiple lacunes which were both found predominantly in the frontal lobes. This further supports the hypothesis that especially lipohyalinosis causes diffuse white matter softenings and multiple lacunar infarcts, with eventual development of subcortical vascular dementia, which may

ultimately result in an extreme stage in so-called Binswanger's disease. Therefore, differentiating between the two lacunar stroke entities is important because this could provide the possibility of recognizing those patients who are at risk to develop eventually subcortical vascular dementia.

The role of hypertension as major risk factor for lacunar stroke has been questioned frequently. In clinical studies many lacunar infarct patients were not hypertensive,^{81,137} whereas the frequency and degree of hypertension did not differ between lacunar infarct patients and those with infarction involving the cortex.¹³⁷ This could be explained by the fact that hypertension is a risk factor for all types of stroke, and by our finding that of all lacunar infarct patients only approximately 20 % will suffer from presumed lipohyalinosis. Therefore, the higher blood pressure values of the lipohyalinosis patients are lost in those of the lacunar infarct group as a whole. The varying frequencies of hypertension between different lacunar stroke studies could be due to a varying degree by which patients with either type of small vessel disease have been included.

In conclusion, we hypothesize that two distinct types of cerebral small vessel disease can be distinguished during life. Of all lacunar stroke patients, approximately 80% presumably have microatheromatous disease and approximately 20% lipohyalinosis. Hypertension seems to be the major important risk factor for lipohyalinosis, diligent treatment of which may substantially reduce the risk of multiple neurological deficits, mental impairment, and eventual subcortical vascular dementia.

Large subcortical infarcts are not lacunar

7

Introduction

Lacunar infarcts are small infarcts located in the deep parts of the brain, or in the brainstem.⁵⁹ They usually present with specific lacunar syndromes, and usually result from small vessel disease occluding one small perforating artery.^{7,8,64,69,70,152,153} Signs of cortical dysfunction (e.g. aphasia, visual field deficit, visual spatial disturbances, apraxia, neglect or agnosia) make a lacunar diagnosis very unlikely.^{7,70} It was shown that cardiac and carotid embolism are unlikely causes of lacunar infarction, supporting the hypothesis that lacunar infarcts are usually caused by small vessel disease (see also Chapter 4).^{119,137,163}

In his studies on lacunar infarction, Fisher described so-called "giant" or "super" lacunes, "putamino-capsulo-caudate infarcts", or "capsular infarcts",^{59,60,69} also called "striatocapsular infarcts" by others.¹⁶ Some other studies on lacunar syndromes contained also such giant lacunes or putamino-capsular-caudate infarcts.^{172,216} The terminology has led to confusion; terms like "giant" or "super" lacunes suggest that these large subcortical infarcts have similar clinical presentation and pathogenesis as lacunar infarcts. However, in studies on large subcortical infarcts, most patients had signs of cortical dysfunction, potential cardioembolic source, significant carotid or middle cerebral artery stenosis or occlusion, features that argue against small vessel disease as the usual cause of these infarcts.^{1,16,134,189,215} Pathogenesis of these large subcortical infarcts could be clarified by comparing them with the other two pathophysiologically defined distinct cerebral infarct subgroups, lacunar and cortical infarcts. Insofar these large subcortical infarcts were studied, clinical presentation and presumed pathology were not compared with that of lacunar or cortical infarct patients,^{1,16,134,189,215} whereas these reports were small,¹ or selected patients on the absence of known risk factors for a thrombotic disease,¹⁸⁹ or used selection criteria that were not clearly defined.²¹⁵

The aim of this study was to establish whether large subcortical infarcts resemble lacunar infarcts or infarcts involving the cortex, by comparing risk factor profile, frequency of potential cardiac sources of embolism and carotid occlusive disease, between patients with large subcortical infarcts and those with either lacunar infarction or infarction involving the cortex in a well-defined prospective series of patients with a first-ever brain infarct.

Patients and methods

The patients were registered between July 1987 and August 1989 in a prospective registry of all patients with a first-ever supratentorial brain infarct with symptoms lasting longer than 24 hours.

Lacunar infarction was defined as a case of a lacunar syndrome in which CT findings were compatible with cerebral infarction due to occlusion of one single perforating artery,⁷ i.e. a subcortical, small, sharply marginated hypodense lesion with diameter smaller than 20 mm, or if no specific lesion was visible on CT. All patients had a CT examination. We distinguished four lacunar syndromes: pure

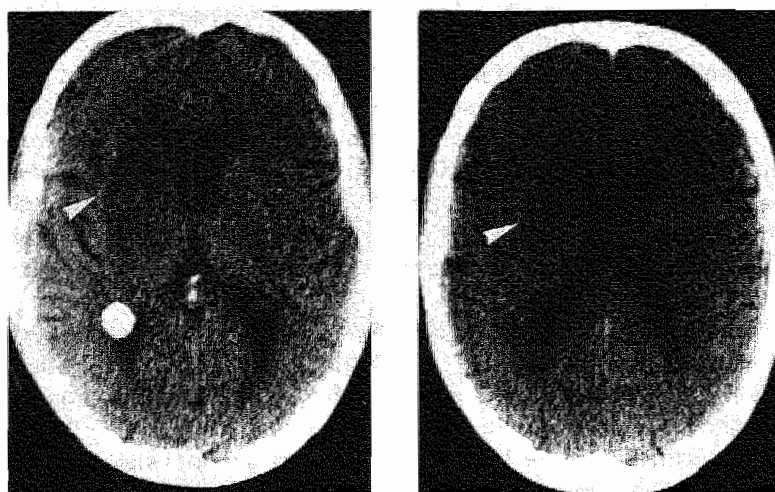

Figure 7.1a and 7.1b CT scan (two slices) showing a large subcortical infarct in the right hemisphere (arrow). There is slight compression of the lateral ventricle due to edema.

motor stroke (PMS), sensorimotor stroke (SMS), pure sensory stroke (PSS) and ataxic hemiparesis (AH; including dysarthria-clumsy hand cases)^{7,70} (see also Appendix).

Infarction involving the cortex was defined as a case of a cortical syndrome, i.e. a unilateral motor or sensory deficit, or both, in combination with signs of cortical dysfunction (e.g. aphasia, visual field deficit, visual spatial disturbances, apraxia, neglect or agnosia), in which CT findings or autopsy were compatible with infarction involving the cortex, or if no specific lesion was visible on CT. Seven patients (5%) had neither CT nor autopsy.

Large subcortical infarcts were defined as large infarcts (maximum diameter at least 20 mm) on CT, not involving the cortex and not compatible with occlusion of one single perforating artery. All patients had CT.

The infarcts were localized using an atlas which compared anatomic slices with standard CT slices.¹²⁸ The involved vascular territory was assessed using Damasio's brain templates,⁴³ and the studies of Takahashi.^{201,202} Axial CT scans were made with a Philips Tomoscan 350 or a Siemens Somatom Plus with consecutive slices of 9 or 10 mm thickness, parallel to the orbito-meatal line.

The following risk factors were recorded: hypertension (known hypertension treated with anti-hypertensive medication; two or more blood pressure-recordings higher than 160/90 mm Hg before stroke or at least one week after stroke), diabetes mellitus (known diabetes treated with diet and/or medication; fasting serum glucose greater than 6 mmol/l at least measured on two occasions), and history of ischemic heart disease (myocardial infarction, angina pectoris). Presence of one of the following cardiac sources of embolism was determined: atrial fibrillation (chronic, paroxysmal), recent myocardial infarction (less than 6 weeks), prosthetic aortic or mitral valve, endocarditis, cardiomyopathy, mitral stenosis, left ventricular aneurysm, and

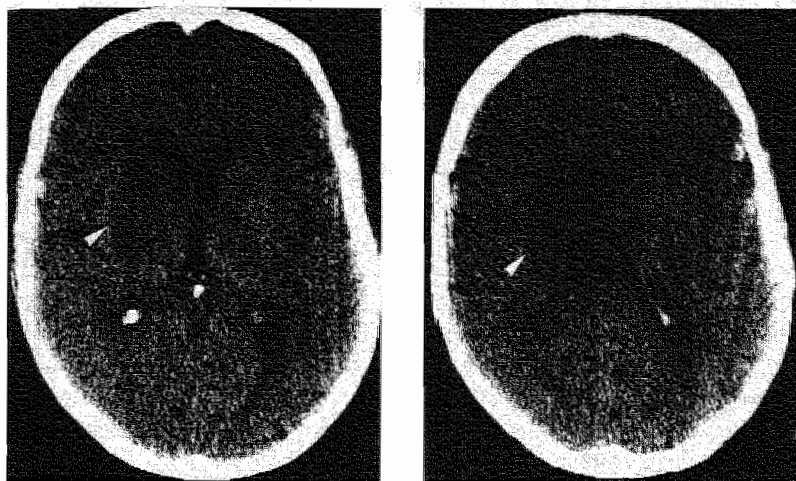

Figure 7. 2a and 7.2b CT scan (two slices) showing a large subcortical infarct in the right hemisphere (arrow).

intraventricular thrombus. Significant carotid stenosis was assessed using non-invasive carotid studies (86% of patients had either multi-gate pulsed Doppler or Duplex scanning, and 14% continuous-wave Doppler), or angiography.

Handicap was measured using the modified Rankin scale.^{171,206} Patients with Rankin grade 0, 1 and 2 were considered independent; grade 3, 4 and 5 were considered dependent. Hemiparesis was graded according to the MRC scale.¹⁴⁶ Hemiparesis grade 4 was called mild; grade 0 to 3 was called severe.

We compared the frequency of vascular risk factors, potential cardioembolic sources, and the frequency of significant stenosis of the ICA (diameter reduction of more than 50%) as a potential embolic source, between patients with large subcortical infarction, and those with lacunar infarction, or those with infarction involving the cortex.

Differences between the two groups were analyzed using odds ratios with 95% CI,^{76,157,188} and chi-squared test with Yates correction.

Results

From 1 July 1987 until 1 August 1989, 252 patients with a first-ever supratentorial brain infarct were registered. Fifteen patients (6%; 95% CI 3-9%) had a large subcortical infarct, 103 patients (41%; 95% CI 35-47%) had a lacunar infarct, and 129 patients (51%; 95% CI 45-57%) had an infarct involving the cortex. In the subcortical infarct group there were 10 males (67%) and 5 females, with a mean age of 69.2 (SD 8.5) years; in the lacunar infarction group there were 57 males (55.3%) and 46 females with a mean age of 67.2 (SD 10.3) years, whereas the cortical infarct group contained 68 males (53%) and 61 females with a mean age of 71 (SD 12.7) years.

Table 7.1 Clinical features of the 15 patients with a large subcortical infarct (percentage between brackets).

Clinical feature	Number of patients	
Sex		
male	10	(67)
female	5	(33)
Mean age (years)	69.2	(SD 8.5)
Consciousness		
normal	11	(73)
slightly depressed (transient)	4	(27)
Lacunar syndrome	3	(20; 2 SMS, 1 PMS)
Cortical dysfunction		
dysphasia	7	(48)
visual field deficit	7	(47)
contralateral neglect	4	(27)
Hemiparesis		
mild	4	(27)
severe	10	(67)
Hemisensory deficits	10	(67)
Handicap on admission		
ADL-independent	1	(7)
ADL-dependent	14	(93)

Angiography was performed in 1 patient of the large subcortical infarction group, in 9 patients of the cortical infarction group, and in 17 patients of the lacunar infarction group. Non-invasive carotid studies were not performed in 17% of patients with lacunar infarction, and in 34% of patients with cortical infarction, because they were too ill to cooperate adequately.

The subcortical infarcts had characteristic size and shape on CT, which distinguished them easily from lacunar infarcts (*Figs. 7.1 and 7.2*). The infarct was visible on at least two CT slices. They were typically comma-shaped or lens-shaped, and involved usually the head of the caudate nucleus, the anterior limb of the internal capsule, the lentiform nucleus and corona radiata. In 10 patients, the posterior limb of the internal capsule was also involved. CT showed also compression of the lateral ventricle due to edema in 5 patients (*Fig.7.1*). The infarcts were located in the territory of the lenticulostriate (lateral striate) arteries. Medial striate arteries including recurrent artery of Heubner or anterior choroidal artery were also involved in 6 and 7 patients, respectively.

Table 7.1 shows the clinical features of the 15 patients with a subcortical infarct; 3 patients (20%) presented with a lacunar syndrome (2 SMS and 1 PMS). The other 12 patients had signs of cortical dysfunction: 7 patients had dysphasia, 7 had visual

Table 7.2 Frequency of vascular risk factors, significant carotid stenosis, and potential cardioembolic sources in large subcortical and lacunar infarcts. An OR greater than 1 indicates that the risk factor is more frequent in large subcortical infarction.

Risk factor	Large subcortical infarction n=15 (%)	Lacunar infarction n=103 (%)	OR	95% CI	p*
Hypertension	8 (53)	51 (50)	1.17	0.40- 3.44	NS
Diabetes mellitus	2 (13)	28 (27)	0.41	0.09- 1.93	NS
History of ischemic heart disease	8 (53)	27 (26)	3.22	1.07- 9.65	<0.05
Significant ICA stenosis**	4 (27)	11 (13)	2.48	0.67- 9.22	NS
Cardiac source of embolism	7 (47)	15 (15)	5.13	1.61-16.31	<0.01

* chi-squared test with Yates correction

** lacunar infarction n=86

Table 7.3 Frequency of vascular risk factors, significant carotid stenosis, and potential cardioembolic sources in large subcortical infarction and infarction involving the cortex.

Risk factor	Large subcortical infarction n=15 (%)	Infarction involving the cortex n=129 (%)	OR	95% CI	p*
Hypertension	8 (53)	49 (38)	1.87	0.64-5.50	NS
Diabetes mellitus	2 (13)	38 (29)	0.37	0.08-1.71	NS
History of ischemic heart disease	8 (53)	48 (37)	1.93	0.66-5.67	NS
Significant ICA stenosis**	4 (27)	26 (31)	0.83	0.24-2.85	NS
Cardiac source of embolism	7 (47)	43 (33)	1.75	0.60-5.14	NS

* chi-squared test with Yates correction

** infarction involving the cortex n=85

field deficit and 4 patients exhibited contralateral neglect. Ten patients had severe hemiparesis, and were ADL-dependent, and only 1 patient was ADL-independent on admission. Ten patients had hemisensory deficits. Transient, slightly depressed consciousness was found in 4 patients.

A history of ischemic heart disease was more frequent in the subcortical infarction group (Table 7.2). Prevalence of the other two vascular risk factors did not differ between patients with subcortical and lacunar infarction. Significant carotid stenosis was twice more frequent in the patients with subcortical infarction, but the difference was not statistically significant. Almost half of the patients with a subcortical infarct had a potential cardioembolic source, which was significantly higher than in the patients with a lacunar infarct. Vascular risk factors, significant carotid stenosis, and potential cardioembolic sources did not differ between patients with subcortical and cortical infarction (Table 7.3).

Discussion

Of all our registered patients with a first-ever supratentorial brain infarct, 6% (95% CI 3-9%) had a large subcortical infarct. This is more frequent than in the two other prospective series, where 1% of all registered stroke patients had such infarcts.^{16,134} However, in these studies besides all patients with stroke, those with TIA¹⁶ were also registered.

Patients with lacunar infarction have no signs of cortical dysfunction, although rarely they may have dysphasia or neglect.^{57,70,203,209} Eighty percent of our patients with large subcortical infarction had dysphasia, visual field deficit and/or contralateral neglect. Other authors also described dysphasia^{1,16,42,134,160,165,189,215} and neglect^{16,58,96,134,189,196,215} in such patients. Rarely, these patients present with dystonia⁴⁶ or ballism.¹³⁶ Signs of cortical dysfunction (dysphasia, neglect, visual field deficit) can be caused by interruption of the subcortical arcuate fibers, or by dysfunction of the cerebral cortex itself caused by low regional cerebral blood flow areas in the cortex overlying the deep lesions, being sufficient for tissue viability, but insufficient for normal tissue function.^{165,215} Most of our patients had severe neurological deficit; only one (7%) was ADL-independent on admission, compared with 31% of lacunar infarction patients, and 16% of cortical infarction patients (Chapter 2). Obviously, clinical features and the degree of initial neurological deficit in patients with subcortical infarction differ from those found in patients with lacunar infarction, but resemble those in patients with infarction involving the cortex.

Do large subcortical infarcts resemble lacunar infarcts with regard to pathogenesis? Like others,^{1,16} we found that the large subcortical infarcts were located in the territory of the lenticulostriate arteries, but in some of our patients medial striate arteries including the recurrent artery of Heubner, or the anterior choroidal artery, or both, were also involved. However, the fact that the infarcts were confined to the territory of the small penetrating arteries does in itself not prove that they resulted primarily from small vessel disease. It is highly unlikely that several separate penetrators occlude at the same time. It is therefore more likely that the subcortical

infarct results from occlusion of a large, common feeding artery due to local atherothrombosis, or cardiac or carotid embolism. Large subcortical infarcts have been described in angiographically proven occlusion or severe stenosis of the middle cerebral artery^{1,5,33,175} or internal carotid artery.^{16,19,134} We found severe occlusive carotid disease to be twice more frequent in subcortical infarcts than in lacunar infarcts. Due to the small number of patients in the subcortical infarct group, the difference did not reach the level of statistical significance. Cardiac embolism may cause subcortical infarction by occluding the middle cerebral or internal carotid artery.^{33,189} Most of our patients with large subcortical infarction had a potential cardiac or large vessel embolic source. One patient with atrial fibrillation developed subcortical infarction a few hours following cardiac conversion. Thus, large subcortical infarction results from interruption of blood flow to the area supplied by the deep penetrators due to local occlusive disease, or embolism obstructing the common feeding artery at the orifices of several small perforating arteries (lenticulostriate, anterior choroidal and/or medial striate arteries),³⁵ whereas the cortical territories are spared by collateral circulation, which is absent in the deep territories. Obviously, the pathogenesis of subcortical infarction differs from that of lacunar infarction, whereas it resembles that of infarcts involving the cortex. Therefore, therapy in patients with large subcortical infarction should be similar to that in patients with infarcts involving the cortex: depending on the type of cardioembolic source if present, they should be considered for anticoagulation, and they should also be included in the ongoing trials on the value of carotid surgery.

The terminology of these infarcts in the literature is confusing. We object to terms like "capsular", "striatocapsular", or "putamino-capsulo-caudate" infarcts, because the infarcts are not always confined to these structures, but often extend into the corona radiata. Terms like "giant lacune", and "super lacune" incorrectly suggest small vessel disease as usual underlying vascular cause as it is in lacunar infarcts. However, our data and those from others indicate the opposite: subcortical infarcts are usually caused by cardioembolism or large vessel disease. Moreover, their presenting signs and symptoms resemble that of infarcts involving the cortex rather than lacunar infarcts. Therefore, we suggest these lesions to be called "large subcortical infarcts".

**The course of corticospinal,
thalamocortical, and cerebellar
pathways in man inferred from lacunar
infarct patients**



Introduction

Lacunar infarcts are small infarcts located deeply in the brain. Many case reports and some larger studies^{52,110,161,169,172,216,217} have described CT findings in patients with lacunar infarcts, but most of these studies did not relate clinical symptoms to infarct localization. Lacunar infarcts could be considered as "experiments of nature": small lesions confined to certain structures in the brain presenting with well defined clinical syndromes, enabling to study functional anatomy of central motor, sensory, and cerebellar pathways in living humans. Correlating the location of the small infarct with the clinical syndrome can yield important information about the precise course of these different pathways.

The aim of our study is, therefore, to report on the detailed CT findings in a large well-defined prospective series of patients presenting with lacunar infarction, allowing determination of the precise course of the corticospinal, thalamocortical and cerebellar-cortical or corticocerebellar pathways at the level of internal capsule and corona radiata, by correlating the infarct localization with the clinical symptoms.

Patients and methods

The patients were registered between July 1987 and August 1989 in a prospective registry of all patients with a first-ever supratentorial brain infarct with symptoms lasting longer than 24 hours.

Lacunar infarction was defined as a case of a lacunar syndrome in which CT findings were compatible with cerebral infarction due to occlusion of one single perforating artery,⁷ i.e. a subcortical, small, sharply marginated hypodense lesion with diameter smaller than 20 mm, or if no specific lesion was visible on CT. All patients had CT examination. We distinguished four lacunar syndromes: pure motor stroke (PMS), sensorimotor stroke (SMS), pure sensory stroke (PSS) and ataxic hemiparesis (AH; including dysarthria-clumsy hand cases)^{7,70} (see also Appendix).

Distribution of motor deficit (faciobrachial, brachiorucral or faciobrachiorucral) and presence of dysarthria (not attributable to eventual facial paresis) were recorded in patients with PMS and SMS.

The lacunar infarcts were localized using an atlas comparing anatomic slices with standard CT slices.¹²⁸ We distinguished the following locations (*Fig. 8.1*): internal capsule (genu, anterior limb (ICAL), posterior limb (ICPL)), corona radiata (CR), lentiform nucleus (LN), thalamus (Th), and caudate nucleus (CN). The posterior limb of the internal capsule was divided into three parts (anterior part (ICPL-AP), medial part (ICPL-MP) and posterior part (ICPL-PP)). Corona radiata was divided into an anterior (CRA) and posterior (CRP) part. Overlap between locations was also noted.

The involved vascular territory was assessed using Damasio's brain templates.⁴³ For terminology, we also used the studies of Takahashi.^{201,202} We distinguished four vascular territories:

- I. Medial striate arteries (MSA) with recurrent artery of Heubner from anterior cerebral artery.

Table 8.1 CT findings in the 50 patients with a lacunar syndrome and a compatible lacunar infarct (percentage between brackets).

	PMS	SMS	AH	PSS
Number of infarcts	18 (36)	18 (36)	13 (26)	1 (2)
Mean volume (ml)	1.32	0.93	0.91	0.09*
(95% CI)	0.84-1.80	0.56-1.30	0.48-1.38	--
Range of volumes	0.07-3.69	0.07-2.92	0.28-2.45	--

* volume of one infarct

II. Lateral striate or lenticulostriate arteries (LSA) from middle cerebral artery.

III. Anterior choroidal artery (ACA) and additional small branches from internal carotid artery.

IV. Thalamotuberal, thalamoperforate, thalamogeniculate and posterior choroidal arteries (TPA) from posterior cerebral artery.

Infarct volume was estimated according to Nelson *et al.*¹⁶¹: the length and width of the infarct was measured at right angles. The product was multiplied by thickness and number of affected slices, and divided by two.

CT scans were independently reviewed by two neurologists without knowledge of the clinical syndrome. In case of disagreement on the presence of an infarct, CT was regarded as negative. Axial CT scans were made with a Philips Tomoscan 350 or a Siemens Somatom Plus with consecutive slices of 9 or 10 mm thickness, parallel to the orbito-meatal line.

Results

From 1 July 1987 until 1 August 1989, 98 patients with lacunar infarction were registered. There were 55 men (56%) and 43 women with a mean age of 67.2 (SD 10.3) years. Fifty-seven patients had compatible lacunar infarction on CT (58%; 95% CI 48-68%). Two positive CT scans could not be analyzed in detail because of insufficient quality. Three patients, who had two lacunar infarcts on the symptomatic side, were excluded from further analysis because it was not known which of the two infarcts was the symptomatic one. For further analysis of supratentorial location and involved vascular territory, two patients with lacunar infarction in the pons were excluded. Therefore, 50 patients with a compatible lacunar infarct on CT entered the study. Fourteen patients had an asymptomatic lacunar infarct in the contralateral hemisphere. Table 8.1 shows the CT findings of these 50 patients. Infarct volume did not differ between the different lacunar syndromes. Volumes ranged from 0.07 to 3.69 ml. All infarcts but one were smaller than 3 ml. The 50 infarcts were located as follows (Table 8.2; Fig. 8.1): internal capsule: 21 (42%), corona radiata: 22 (44%), lentiform nucleus: 4 (8%), thalamus: 2 (4%), and caudate nucleus: 1 (2%). The involved vascular

Table 8.2 Locations of the infarcts in the patients with a lacunar syndrome and a compatible lacunar infarct. See text for abbreviations.

Location	PMS	SMS	AH	PSS	Total
ICAL	-	-	-	-	-
ICAL-CN	2	1	-	-	3
ICPL	3	3	2	-	8
ICPL-Th	-	2	1	-	3
ICPL-LN	-	1	1	-	2
ICPL-CR	3	1	1	-	5
CRA	-	3	1	-	4
CRP	6	6	3	-	15
CR-LN	3	-	-	-	3
CN	1	-	-	-	1
LN	-	1	3	-	4
Th	-	-	1	1	2

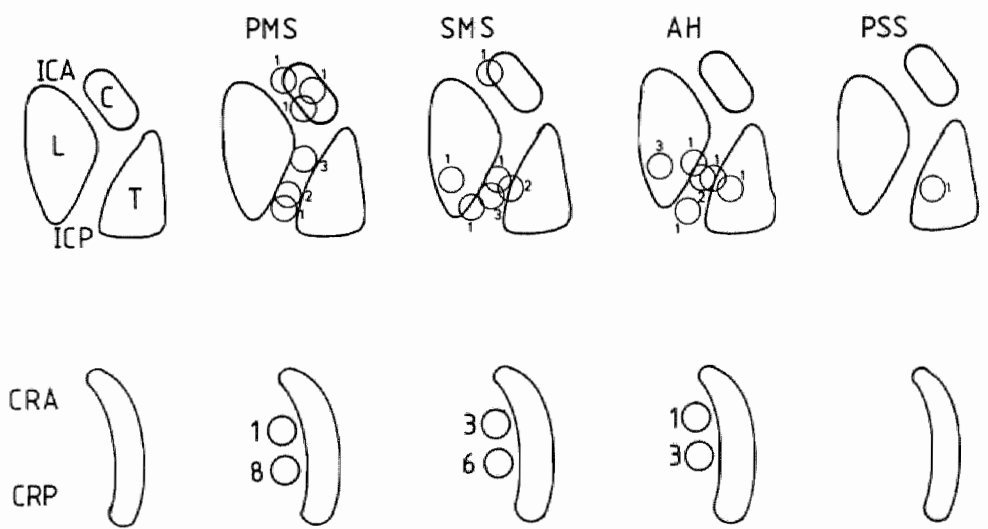

Figure 8.1 Locations of the infarcts in the patients with a lacunar syndrome and a symptomatic lacunar infarct. The upper part of the figure reflects the level of the internal capsule and the lower part of the figure the level of the corona radiata. The number of patients is given at every location. See text for abbreviations.

territories were (Table 8.3): anterior choroidal artery-territory: 34 (68%), lenticulostriate-territory: 10 (20%), and the other territories: 6 (12%). The frequency in which different vascular territories were involved did not differ between PMS, SMS and AH.

Table 8.3 *The involved vascular territories in the 50 patients with a lacunar syndrome and a compatible lacunar infarct. See text for abbreviations.*

Vascular territory	PMS	SMS	AH	PSS	Total
MSA	3	1	-	-	4
LSA	3	4	3	-	10
ACA	12	13	9	-	34
TPA	-	-	1	1	2

Table 8.4 *Correlation between infarct localization and type of motor deficit and dysarthria in patients with PMS and SMS. See text for abbreviations.*

Localization	Faciobrachio-crural deficit	Faciobrachial deficit	Brachio-crural deficit	Dysarthria
ICAL	1	0	2	1
CN	-	1	-	1
ICPL-AP	2	1	-	2
ICPL-MP	2	-	2	1
ICPL-PP	5	-	1	1
CRA	4	-	-	2
CRP	8	1	5	2
LN	0	-	1	-

Table 8.4 shows the correlation between infarct localization, and type of motor deficit and dysarthria. There were no clear correlations.

PMS (Fig. 8.1, Table 8.2)

Six lacunar infarcts causing PMS were located throughout the posterior limb of the internal capsule. The three infarcts in the anterior part of posterior limb extended into the corona radiata. Two infarcts were located in the anterior limb, extending into the caudate nucleus. One infarct was confined to the caudate nucleus. Nine infarcts were situated in the corona radiata (three continuing into the lentiform nucleus), eight of which were located in the posterior part.

SMS (Fig. 8.1, Table 8.2)

Seven infarcts were located in the posterior limb of the internal capsule, one continuing in the corona radiata. All these seven infarcts were located in the posterior two thirds of the posterior limb. There was some thalamic involvement in two of

them (thalamocapsular infarct). One infarct was located in the anterior limb of the internal capsule, extending into the caudate nucleus. Nine infarcts were situated in the corona radiata; six of these were located in the posterior part of the corona radiata. One infarct was confined to the lentiform nucleus.

AH (Fig. 8.1, Table 8.2)

Five infarcts were located in the posterior limb of the internal capsule; in three of these, either the thalamus, lentiform nucleus or corona radiata was also involved. Four infarcts were situated in the corona radiata, three of which in the posterior part. One infarct was located in the thalamus and three in the lentiform nucleus.

PSS (Fig. 8.1, Table 8.2)

One patient had thalamic infarction.

Discussion

One might expect that patients with SMS have a higher positive CT rate and a larger volume of the infarcts than patients with PMS, because neurological signs are more extensive in patients with SMS. However, there was no difference in the frequency of positive CT amongst our patients with PMS and SMS, nor were there significant differences in infarct-volume between the different lacunar syndromes. Others did not find a correlation between the lacunar syndromes and detection rate on CT or volume of the infarcts either.^{80,120}

Most infarcts (68%) were located in the territory of the anterior choroidal artery. Two previous studies, also using Damasio's brain templates, reported involvement of the anterior choroidal artery territory in a minority (23%) of the patients with lacunar infarcts.^{80,138} Patients with anterior choroidal artery infarction are reported to present with hemiparesis, hemisensory loss and often visual field deficit.^{30,97,98} We found that they can present with PMS, SMS or AH.

PMS

PMS, the syndrome of unilateral pure motor deficit, can be caused by lacunar infarction anywhere along the corticospinal pathway from the cerebral cortex to the medullary pyramid.⁶⁰ The syndrome is usually caused by lacunes in internal capsule,^{52,60,161,172,216,217} corona radiata^{52,161,216} or pons,^{60,199} but lacunes in lentiform nucleus,^{161,217} cerebral peduncle¹⁰⁵ and medullary pyramid^{39,133,177} have been described. Nine of our patients with PMS had an infarct in the corona radiata, eight of which were located in the posterior part close to the centre. This means that the corticospinal pathway runs in the posterior part close to the centre of the corona radiata. This clinical finding concurs with a post-mortem dissection study.¹⁸¹

It was demonstrated that the corticospinal tract runs through the posterior half of the posterior limb of the internal capsule.^{14,26,37,54,93,103,149} We found seven infarcts located in the posterior limb of the internal capsule. However, the lesions were not only situated in the posterior part of the posterior limb: three infarcts were located in the

anterior part of the posterior limb, rostral at the junction of corona radiata and internal capsule. Obviously, the corticospinal pathway has an oblique course in the internal capsule: it runs from the sensorimotor cortex, via the posterior part of the corona radiata, to the anterior half of the posterior limb and then progressively shifts into the posterior half of the posterior limb in the more caudal part of the internal capsule. This clinical finding is in agreement with the post-mortem findings of Ross.¹⁸¹

Fibers in the corticospinal tract are said to show somatotopical arrangement in the posterior limb of the internal capsule which, however, is not sharp.^{26,37,141} Fibers to the motor cells of the face and arm lie more anteriorly, while those supplying the trunk and leg lie more posteriorly in the capsule. However, it is not possible to demonstrate somatotopical arrangement in clinical studies due to the oblique course of the corticospinal pathway in the internal capsule.

Two patients with PMS had lacunar infarction in the anterior limb of the internal capsule, extending into the caudate nucleus. One patient had an infarct confined to the caudate nucleus. These anterior capsulo-caudate or caudate infarcts were also found by others in patients with PMS.^{52,172,201} Fisher reported three patients with PMS in whom autopsy revealed lacunes in genu or anterior limb.⁶⁹ Weakness of the right arm with sudden loss of speech after infarction of the head of putamen and caudate nucleus and anterior half of the anterior limb of the internal capsule, was described by Critchley.⁴¹ The infarct was caused by occlusion of Heubner's artery. Caplan *et al.*³⁶ reported on 18 patients with caudate nucleus infarcts, extending into the anterior limb in 9 patients. Motor dysfunction was present in 13 of 18 patients. How can these infarcts cause motor dysfunction? The anterior limb of the internal capsule contains the frontal corticopontine (frontopontine) tract, the corticostriatal projection, and the anterior thalamic radiation.^{26,37} The anterior thalamic radiation is not involved in motor control.^{26,37} The fibers of the corticopontine tract arise from the frontal, temporal, parietal and occipital regions of the cerebral cortex and terminate in the ipsilateral pons.^{26,37} From here fibers go mainly to the contralateral cerebellum. The corticopontine tract has an important function in motor control.²⁶ It was shown in the monkey that all major cortical areas project upon the caudate nucleus and putamen by the corticostriatal projection,²⁶ relating the sensorimotor cortex to the head of the caudate nucleus and putamen. Caudate nucleus and putamen project to the substantia nigra (striato-nigral fibers) and to globus pallidus. Globus pallidus sends fibers to substantia nigra (pallidonigral projection), which influences the sensorimotor cortex via two pathways: the nigrothalamic projection to the ventrolateral thalamus, and the nigrostriatal projection via striatum and globus pallidus to the ventroanterior thalamus. The ventrolateral and ventroanterior thalamus project to the sensorimotor cortex by way of the superior thalamic radiation, that runs in the posterior limb of internal capsule. This circuit is supposed to be involved in motor control. Therefore, paresis in our patients with anterior capsulo-caudate or caudate infarction could be caused by interruption of the frontopontine tract, the corticostriatal projection, or both. Another possibility is that these infarcts were asymptomatic while the symptomatic infarcts were too small to be visible on CT. This last explanation seems unlikely because these infarcts were also reported by others,^{36,52,172,201}

and found by Fisher at autopsy.⁶⁹

SMS

SMS, the syndrome of unilateral motor and objective sensory loss,^{7,150} can be caused by lacunar infarction interrupting corticospinal together with sensory thalamocortical pathways. In our study, SMS occurred with lacunar infarction in the anterior or posterior limb of internal capsule, thalamocapsular region, corona radiata and lentiform nucleus. Previous reports on SMS described lacunes in anterior and posterior limb of the internal capsule,¹¹⁰ corona radiata,¹¹⁰ thalamus (ventral posterior nucleus with capsular pallor),¹⁵⁰ thalamocapsular region,^{110,176} lentiform nucleus extending up to the corona radiata,⁵² and in the caudatoputamen-capsular region.²¹⁷ Nine of our patients with SMS had an infarct in the corona radiata, of which three were located in the anterior part and six in the posterior part, all close to the centre. This means that the sensory thalamocortical pathway is located around the centre of the corona radiata, close to the corticospinal pathway.

The sensory part of the thalamocortical pathway is supposed to run in the posterior limb of the internal capsule but the precise localization is not clear.^{26,37} Groothuis *et al.* suggested, from one case of a small capsular hemorrhage causing a PSS, that the thalamocortical pathway runs posteriorly in the posterior limb adjacent to the thalamus.⁸⁸ We found that seven patients had an infarct in the posterior limb of the internal capsule. All these infarcts were situated in the posterior part of the posterior limb; in two patients the infarct extended into the thalamus (thalamocapsular infarct). Our findings indicate that the thalamocortical pathway is indeed located in the posterior part of the posterior limb of the internal capsule. In the patients with thalamocapsular infarction, the thalamocortical pathway could also have been interrupted at the ventral posterolateral nucleus. The occurrence of sensory loss after infarction of the anterior limb of the internal capsule in one patient is hard to understand. The anterior limb contains the anterior thalamic radiation, connecting the frontal lobe with the medial and anterior thalamic nuclei.³⁷ These nuclei are supposed to be involved mainly in the limbic system and not in the sensory system, but, according to our finding (one patient), the anterior thalamic radiation, although unlikely, might contain sensory fibers. Local edema compressing the thalamocortical pathway in the posterior limb is possible but unlikely. Another possibility is that the infarct was asymptomatic, and that the symptomatic one was small and not visible on CT. In the series of Huang *et al.*, one patient had SMS after anterior limb infarction but a neuro-anatomical explanation was not given.¹¹⁰ The infarct in the lentiform nucleus was located adjacent to the posterior limb of the internal capsule. Probably, local edema compressed the corticospinal and thalamocortical pathways in the posterior limb in this case.

AH

AH consists of hemiparesis and so-called "cerebellar-like" ataxia on the same side of the body.^{7,62,63,68} It includes also dysarthria-clumsy hand syndrome cases.^{7,70} AH may be caused by lacunar infarction in the contralateral posterior limb of the internal capsule, the pons or in the corona radiata.^{28,45,47,52,68,99,100,108,112,114,116,117,127,161,167,187,195,217}

Hemiparesis is due to interruption of the corticospinal pathway. Some mechanisms may be responsible for the cerebellar-like ataxia: interruption of cerebellarcortical (dentato(rubro)thalamocortical) or corticocerebellar (corticopontocerebellar) pathways, or impaired proprioception. Impaired proprioception is unlikely because only two of our patients had impaired proprioception on clinical testing; furthermore, only 2 of 16 patients with AH had a disturbed somatosensory evoked potential (unpublished data). It is most likely that the ataxia was caused by supratentorial interruption of cerebellarcortical or corticocerebellar pathways. This is supported by cerebral blood flow studies showing functional hypometabolism of the contralateral cerebellar hemisphere in supratentorial infarcts, the so-called crossed cerebellar diaschisis.^{78,166} This phenomenon is ascribed to interruption of corticocerebellar pathway, leading to a loss of excitatory input in the contralateral cerebellar hemisphere.

One of our patients had AH following lacunar infarction strictly confined to the ventrolateral part of the thalamus, involving the ventrolateral nucleus. This patient is reported in detail in Chapter 9. Cerebellar ataxia in this patient could have been caused only by interruption of the dentato(rubro)thalamocortical fibers at the level of the injured ventrolateral nucleus. Hemiparesis was probably caused by initial local edema compressing the adjacent corticospinal tract in the posterior limb of the internal capsule. However, it is clinically not possible to determine whether cerebellar symptomatology is caused by interruption of cerebellarcortical or corticocerebellar pathways, or both.

Our study showed lacunes in posterior limb of internal capsule, thalamocapsular region, corona radiata, lentiform nucleus and thalamus. Four patients with AH had lacunar infarction in the corona radiata, close to the centre. This means that the cerebellar pathways are localized around the centre of the corona radiata. The exact locations of these cerebellar pathways in the posterior limb of the internal capsule are not known.^{26,37} An infarct in the posterior limb of the internal capsule was shown in four patients and one patient had a thalamocapsular infarct. The infarcts were located in the posterior part of the posterior limb. According to these findings, the cerebellar pathways are located in the posterior part of the posterior limb. The thalamocapsular infarct probably injured the dentato(rubro)thalamocortical fibers at the level of the ventrolateral thalamic nucleus. Three infarcts were located in the lentiform nucleus, rather close to the posterior limb of the internal capsule. An explanation for AH following these infarcts is initial local edema compressing the adjacent corticospinal and cerebellar pathways in the posterior limb of the internal capsule. Neurological signs resolved in a few days in these three patients, which supports this assumption.

PSS

One patient with PSS had lacunar infarction of the thalamus. PSS consists of a unilateral sensory deficit.^{7,61} Originally, Fisher found lacunes in the posteroventral thalamus at autopsy.^{61,67} Usually, CT shows no lacunar infarction in patients with PSS, because the infarcts are probably too small to be visualized by CT,⁷¹ but lacunes on CT or MRI have been shown in thalamus,^{86,131,176,185} in thalamocapsular region²¹⁷ and in the pons.¹⁰⁶ Thalamic infarction in our patient caused a PSS by interrupting the sensory pathway at the level of the nucleus ventralis posterolateralis.

Ataxic hemiparesis following thalamic infarction



Introduction

Ataxic hemiparesis (AH), first described by Fisher and Cole⁶² in 1965, consists of hemiparesis and cerebellar ataxia on the same side of the body.⁶⁸ AH is usually caused by lacunar infarction in the contralateral posterior limb of the internal capsule, in the pons, or in the corona radiata,^{62,68,108,187} but may also be caused by a hemorrhage or a tumor.^{13,100,156}

We report a case of ataxic hemiparesis in which CT and MRI showed an infarct in the contralateral ventrolateral nucleus of the thalamus.

Case report

A 73-year-old man suddenly developed dysarthria and weakness of right arm and leg with unsteadiness of gait. There was no history of hypertension, diabetes, cardiac disease or peripheral vascular disease. On examination the next day, he had a regular pulse of 76/min. Blood pressure was 150/80 mm Hg. There were no carotid bruits, and cardiac examination was normal. He was alert and fully oriented. Neurological examination showed a slight rightsided hemiparesis with extensor plantar response. Finger-to-nose and heel-to-shin tests showed cerebellar type right-sided dysmetria, hypermetria and intention tremor out of proportion to the degree of weakness. Sensation was normal. His hemiparesis disappeared after 4-5 days, while his ataxia persisted. After 4 weeks there was only clumsiness of his right hand, with slight ataxia on the finger-to-nose test. Results of electrocardiography, 24 hour-electrocardiographic (Holter) monitoring, echocardiography and duplex carotid sonography were normal. Serum cholesterol concentration was slightly elevated.

CT scan on day 4 revealed a hypodense lesion in the ventrolateral nucleus of the contralateral thalamus, compatible with a recent infarction (*Fig. 9.1*). MRI 1 year later showed the same infarct in the left thalamus (*Fig. 9.2*). There were no other lesions visible in the internal capsule, corona radiata, brainstem, or cerebellum.

Discussion

"Painful ataxic hemiparesis" following thalamic infarction and "hypesthetic ataxic hemiparesis" in thalamic hemorrhage and infarction have been reported.^{18,132,213} Sole unilateral cerebellar ataxia has been described following contralateral thalamic infarction.^{74,75} Murthy¹⁵⁸ described a case of ataxic hemiparesis following thalamic infarction, but the lesion appeared to be located in the head of the caudate nucleus instead of the thalamus.⁸⁴ CT and MRI in our patient showed an infarct in the contralateral thalamus. To our knowledge, this is the first reported case of classical ataxic hemiparesis following infarction strictly confined to the thalamus.

The lesion was located in the ventrolateral part of the thalamus, with involvement of the ventrolateral nucleus. From experimental evidence it was concluded that the ventrolateral nucleus receives fibers from the contralateral cerebellar dentate nucleus

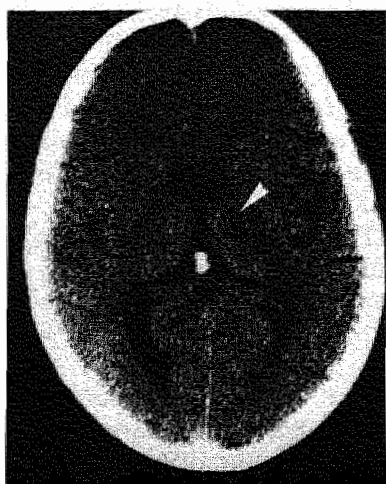

Figure 9.1 CT scan showing a hypodense lesion in the ventrolateral part of the thalamus, with involvement of the ventrolateral nucleus (arrow).



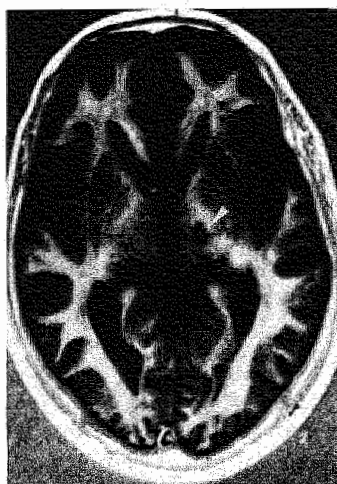

Figure 9.2 MRI after one year showing the same lesion in the left thalamus (arrow).

(the dentatorubrothalamic projection).²⁶ From the ventrolateral nucleus, fibers run to the sensorimotor cortex.²⁶ Cerebellar ataxia in our patient was most likely caused by interruption of the dentatorubrothalamocortical fibers at the level of the injured ventrolateral nucleus. Hemiparesis was probably caused by initial local edema compressing the adjacent corticospinal tract in the posterior limb of the internal capsule because MRI did not reveal involvement of the internal capsule. The hemiparesis clearing much more rapidly than the hemiataxia, supports this assumption. Our case illustrates that the ventrolateral part of the thalamus takes part in the cerebellar projection to the sensorimotor cortex, disruption of which at different levels can induce the classic lacunar syndrome of ataxic hemiparesis.

General discussion

Lacunar infarcts represent a numerically important subgroup of ischemic strokes because 41% (95% CI 35-47%) of all our patients with a first-ever supratentorial brain infarct had lacunar infarction.

We used CT as gold standard in our definition of lacunar infarction, although CT has the limitation that small lacunes may not be visualized. Autopsy and MRI are likely to be superior to CT in detecting lacunar infarcts. However, due to the low early case fatality rate, autopsy is not a feasible method to study lacunar stroke. The low availability of MRI at present limits its use in large clinical studies.

We defined lacunar infarction with or without a lesion on CT images in a patient presenting with a lacunar syndrome. One could criticize this definition because patients without a lesion on CT might not have had a lacunar infarct. However, risk factor profile did not differ between lacunar infarct patients with and without a CT lesion in a large series from the Oxfordshire Community Stroke Project. Moreover, it was shown that patients with a lacunar syndrome and normal CT often had lacunar infarction on MRI. Therefore, lacunar stroke patients with and without a lesion on CT are not qualitatively different. Defining lacunar infarction based on the presence of a CT lesion would create a bias towards inclusion of larger lacunes.

This study supports the lacunar hypothesis: the four lacunar syndromes of PMS, PSS, AH and SMS are a good or even excellent clinical test to diagnose lacunar infarction. The other reported lacunar syndromes are uncommon, and the lack of clinicopathologic correlation makes them less suitable for clinical studies on lacunar infarction. Our findings show that cardiac and carotid embolism are unlikely causes of lacunar infarction, supporting the second part of the lacunar hypothesis, which is that lacunar infarcts are usually caused by small vessel disease.

According to our findings, a third element should be added to the lacunar hypothesis, namely that two distinct lacunar stroke entities can be distinguished: firstly, the group of patients with multiple lacunar infarcts and a high frequency of hypertension and leuko-araiosis who presumably have lipohyalinosis, and secondly, those with a single symptomatic lacunar infarct without leuko-araiosis who presumably have microatheromatous disease. Leuko-araiosis and progressive cognitive dysfunction are therefore related to the lipohyalinosis type of small vessel disease rather than to microatheromatous disease.

In our prospective clinical study, approximately 80% of all lacunar stroke patients presumably have microatheromatous disease and approximately 20% lipohyalinosis. Most clinical studies deal with symptomatic lacunar stroke, and therefore include mainly patients suffering from microatheromatous disease rather than from lipohyalinosis. This could explain that a significant number of lacunar stroke patients

in clinical studies were without hypertension. The fact that hypertension is not more prevalent in lacunar stroke patients than in cortical stroke patients may merely reflect the low number of patients with lipohyalinosis in clinical studies.

This study clearly shows that lacunar infarction should be considered a separate subgroup among cerebral infarction. First, the natural history of patients with lacunar infarction was different from that in patients with atherothrombotic infarction involving the cortex. Second, almost 90% of recurrent infarcts in patients with lacunar infarction were again lacunar, supporting a distinct underlying vasculopathy. Third, potential cardiac and carotid sources of embolism were significantly less frequent in patients with lacunar infarction than in patients with infarction involving the cortex. Fourth, leuko-araiosis was more common in patients with lacunar infarction than in patients with cortical infarction.

The conclusion of lacunar infarcts being a separate subgroup caused by small vessel disease has consequences for their management and therapy. Our finding that potential cardiac and carotid sources of embolism are unlikely causes of lacunar infarction, and probably only coincidental in these patients means that they should, in general, not undergo extensive cardiac examination or angiography, and that they should not be treated with anticoagulation or carotid endarterectomy to prevent further strokes.

Platelet antiaggregating drugs are part of the current treatment to prevent further strokes in patients with atherothrombotic infarcts, including lacunar infarcts. However, to demonstrate the efficacy of these drugs in lacunar infarct patients, they should be studied separately in future cerebral infarct treatment trials. These antithrombotic drugs may be useful in patients suffering from the microatheromatous type of small vessel disease, but may be less useful in those suffering from the lipohyalinosis type. Therefore, if the two distinct lacunar stroke entities reflect indeed the two types of small vessel disease, patients belonging to the two lacunar stroke entities should also be distinguished in these treatment trials.

This study presents evidence that lacunar stroke patients who suffer from lipohyalinosis can probably be recognized during life. This is important because this could provide the possibility of recognizing those patients who are at risk to develop eventually subcortical vascular dementia. Hypertension seems to be the major important risk factor for lipohyalinosis, treatment of which may substantially reduce the risk of eventual subcortical vascular dementia. However, more, especially long-term, studies are needed to support these findings.

Summary

The aim of this thesis has been to describe some clinical and radiological aspects of lacunar infarction in a well-defined prospective series.

In Chapter 1, the relevant literature on lacunar infarcts is reviewed. After some general remarks, the lacunar hypothesis, pathogenesis of lacunar infarction, the lacunar syndromes, and leuko-araiosis are discussed. Lacunar infarcts are small infarcts located in the deep parts of the brain, or in the brainstem, which are caused by occlusion of one small perforating artery. The lacunar hypothesis suggests that lacunar syndromes usually result from lacunar infarcts, and that these infarcts are usually caused by a distinct vasculopathy of the small perforating arteries. There is a good clinicopathological correlation: autopsy confirmed the presence of lacunar infarcts in PMS, PSS, AH, and SMS. Although a good positive predictive value of these four syndromes in diagnosing lacunar infarction has been reported, the overall clinical usefulness of the lacunar syndromes has not definitely been established until now. Furthermore, due to the scarcity of neuropathological studies, large clinical studies are needed to confirm the probability that lacunar infarcts are caused by small vessel disease. Periventricular diffuse white matter lucencies on CT are called leuko-araiosis. Autopsy showed possible small vessel disease in patients with leuko-araiosis, but clinical studies have to show that leuko-araiosis is related to lacunar infarction.

In Chapter 2, we have studied in a prospective series of 103 patients with a first-ever lacunar infarct and 144 patients with a first-ever infarct involving the cortex, the validity of the lacunar syndromes in diagnosing lacunar infarction, and we have compared the natural history in patients with a lacunar infarct, with that in patients with a cortical infarct. The pretest probability of lacunar infarction was 41%. Positive and negative predictive values of diagnosing lacunar infarction in patients with lacunar syndromes were 90% and 97%, respectively. Obviously, the lacunar syndromes are a good or even excellent clinical test to diagnose lacunar infarction. Kaplan-Meier analysis showed that patients with lacunar infarction had better survival during mean follow-up of 11 months than patients with atherothrombotic infarction involving the cortex ($p=0.0002$), whereas the risk of recurrent infarction did not differ between the two groups ($p=0.08$). Patients with lacunar infarction had better survival free of recurrent infarction than patients with atherothrombotic infarction ($p=0.002$). Six of the seven (86%) recurrent infarcts in the lacunar infarction group were lacunar again, supporting the hypothesis that lacunar infarcts are usually caused by small vessel disease, occluding the small perforating arteries.

In Chapter 3, seven of 252 patients (3%; 95% CI 1-5%) with a first-ever supratentorial brain infarct had acute isolated monoparesis without signs of cortical dysfunction. Prognosis was favourable with complete recovery within two to four weeks. In six patients, CT showed a small infarct involving the cortex and adjacent subcortex in the territory of the middle cerebral artery, whereas no lesion was visualized in one patient. None of the patients had lacunar infarction on CT. These findings show that isolated monoparesis is usually caused by small infarcts involving the cortex. Isolated monoparesis, therefore, is not a lacunar syndrome.

In Chapter 4, we have tested the hypothesis that if lacunar infarction is usually caused by small vessel disease, the frequency of potential cardiac and carotid sources of embolism would be lower in patients with lacunar infarcts than in patients with infarcts involving the cortex. We have also determined the frequency of vascular risk factors (hypertension, diabetes mellitus and history of ischemic heart disease). Risk factor analysis showed no differences between both infarct groups. A cardiac source of embolism was significantly less common in patients with lacunar infarction (OR 0.32; 95% CI 0.17-0.61 ; $p<0.001$). Significant stenosis of the ICA was also less common in patients with lacunar infarction (OR 0.35; 95% CI 0.16-0.76; $p<0.001$). These findings strongly suggest that cardiac and carotid embolism are unlikely causes of lacunar infarction, supporting the hypothesis that lacunar infarcts are usually caused by small vessel disease.

In Chapter 5, we have tested the hypothesis that if lacunar infarction and leuko-araiosis are both caused by small vessel disease, leuko-araiosis would be more frequent in patients with lacunar infarction than in patients with infarction involving the cortex. We have also determined the frequency of vascular risk factors in patients with and without leuko-araiosis. Leuko-araiosis was significantly more common in patients with lacunar infarction (OR 1.82; 95% CI 1.00-3.45; $p=0.05$). Patients with leuko-araiosis were significantly older, whereas frequency of vascular risk factors did not differ in patients with and without leuko-araiosis. Our findings show that leuko-araiosis is associated with small vessel disease in stroke patients.

In Chapter 6, we investigated in 100 lacunar stroke patients whether patients with one or more asymptomatic lacunar infarcts, and those with only symptomatic lacunar infarction represent two distinct clinical entities, probably reflecting lipohyalinosis and microatheromatous disease. Seventy-nine patients had one symptomatic lacunar infarct and 21 patients also had one or more asymptomatic lacunar infarcts. Patients with asymptomatic lacunar infarcts had significantly more often hypertension (OR 3.31; 95% CI 1.16-9.43; $p<0.05$) and leuko-araiosis (OR 10.67; 95% CI 3.81-32.10; $p<0.001$) than those with a single, symptomatic lacunar infarct. The asymptomatic lacunar infarcts differed in location, involved vascular territory and volume from the symptomatic ones. We hypothesize that indeed two distinct lacunar stroke entities can be distinguished during life: lacunar stroke patients with a single, symptomatic lacunar infarct who presumably have microatheromatous small vessel disease, whereas patients with multiple lacunar infarcts, and a high

frequency of hypertension and leuko-araiosis probably have small vessel lipohyalinosis. Differentiating between the two lacunar stroke entities is important because this could provide the possibility of recognizing those patients who are at risk to develop eventually subcortical vascular dementia. Hypertension seems to be the major important risk factor for lipohyalinosis, treatment of which may substantially reduce the risk of eventual subcortical vascular dementia.

In Chapter 7, fifteen of 252 patients (6%; 95% CI 3-9%) with a first-ever supratentorial brain infarct, had a large subcortical infarct. Twelve (80%; 95% CI 20-100%) had signs of cortical dysfunction, whereas risk factor profile, frequency of significant carotid stenosis, and frequency of potential cardioembolic sources did not differ from those with cortical infarction. Compared with lacunar infarct patients, they more frequently had a potential cardioembolic source and significant carotid stenosis. These findings show that large subcortical infarcts differ from lacunar infarcts with regard to both presenting signs and symptoms, and pathogenesis, whereas they resemble infarcts involving the cortex. Obviously, large subcortical infarcts are not lacunar.

In Chapter 8, detailed CT findings in a prospective series of 98 patients with a first-ever lacunar infarction are reported, allowing determination of the course of the corticospinal, thalamocortical and cerebellar pathways at the level of internal capsule and corona radiata, by correlating the infarct localization with the clinical symptoms. Approximately 60% of the patients had a lacunar infarct on CT. Eighty-six percent of the infarcts were located in internal capsule and corona radiata. Most infarcts (68%) were located in the territory of the anterior choroidal artery. Our findings demonstrate that the corticospinal (pyramidal) tract runs from the sensorimotor cortex through the posterior part of the corona radiata, to the anterior half of the posterior limb and then progressively shifts into the posterior half of the posterior limb in the more caudal part of the internal capsule. Paresis after anterior capsulo-caudate or caudate infarction is probably caused by interruption of the frontopontine tract or the corticostriatal projection, or both. Both thalamocortical and cerebellar pathways (dentato(rubro)thalamocortical and corticopontocerebellar pathways) are located around the centre of the corona radiata and in the internal capsule in the posterior part of the posterior limb.

In Chapter 9, the first reported case of classic ataxic hemiparesis following thalamic infarction is described, illustrating that the ventrolateral part of the thalamus takes part in the cerebellar projection to the sensorimotor cortex.

In the General discussion, we conclude that this study supports the lacunar hypothesis by demonstrating that the lacunar syndromes are a good or even excellent clinical test to diagnose lacunar infarction, and that lacunar infarcts are usually caused by small vessel disease. Furthermore, a third element should be added to the lacunar hypothesis, namely that two distinct lacunar stroke entities can be distinguished. It is obvious that lacunar infarcts should be considered a separate subgroup among cerebral infarction, which has consequences for their management and therapy.

Samenvatting

In dit proefschrift worden bij een prospectieve serie patiënten enkele klinische en radiologische aspecten van lacunaire herseninfarcten beschreven.

In hoofdstuk 1 wordt een overzicht gegeven van de relevante literatuur over lacunaire infarcten. Na enkele algemene opmerkingen over lacunaire infarcten, worden achtereenvolgens de lacunaire hypothese, de pathogenese van lacunaire infarcten, de lacunaire syndromen en leuko-araiosis besproken. Lacunaire infarcten zijn kleine infarcten die diep in de hersenen of in de hersenstam zijn gelokaliseerd en die worden veroorzaakt door een afsluiting van één der kleine perforerende hersenarteriën. De lacunaire hypothese stelt dat de lacunaire syndromen meestal het gevolg zijn van lacunaire infarcten, en dat deze lacunaire infarcten meestal worden veroorzaakt door een vaataandoening van de kleine perforerende hersenarteriën. Lacunaire syndromen zijn de complexen van neurologische uitvalsverschijnselen die veroorzaakt kunnen worden door een lacunair infarct. Er bestaat een goede klinisch-pathologische correlatie: pathologisch-anatomisch onderzoek heeft lacunaire infarcten aangetoond bij patiënten met een zuiver motorisch syndroom, een zuiver sensibel syndroom, een motorisch-sensibel syndroom of een atactisch-motorisch syndroom. Ofschoon er een goede positieve voorspellende waarde van deze vier lacunaire syndromen met betrekking tot het diagnostiseren van lacunaire infarcten is beschreven, is de klinische bruikbaarheid van deze lacunaire syndromen nog steeds niet definitief vastgesteld. Bovendien moet in klinische studies bevestigd worden dat lacunaire infarcten meestal worden veroorzaakt door een aandoening van de kleine perforerende hersenarteriën. Diffuse hypodensiteit van de witte stof op een CT scan wordt leuko-araiosis genoemd. Weliswaar werd bij pathologisch-anatomisch onderzoek een aandoening van de kleine perforerende hersenarteriën gevonden bij patiënten met leuko-araiosis, maar ook in klinische studies zal onderzocht moeten worden of leuko-araiosis en lacunaire infarcten inderdaad aan elkaar gerelateerd zijn.

In hoofdstuk 2 wordt in een prospectieve studie bij 103 patiënten met een eerste lacunair infarct en 144 patiënten met een eerste corticaal infarct de diagnostische waarde van de lacunaire syndromen met betrekking tot het diagnostiseren van lacunaire infarcten onderzocht. Daarnaast werd het klinisch beloop en de prognose van de patiënten met een lacunair infarct vergeleken met die van patiënten met een corticaal infarct. De prevalentie van lacunaire infarcten was 41%. De positieve en negatieve voorspellende waarde van het diagnostiseren van lacunaire infarcten bij patiënten met een lacunair syndroom was respectievelijk 90% en 97%. De lacunaire syndromen zijn dus een goede diagnostische test om lacunaire infarcten te dia-

gnostiseren. Kaplan-Meier analyse liet zien dat patiënten met een lacunair infarct een betere overleving hebben dan patiënten met een atherothrombotisch corticaal infarct gedurende een gemiddelde follow-up van 11 maanden ($p=0.0002$), terwijl het aantal recidief infarcten niet verschilde tussen beide groepen ($p=0.08$). Patiënten met een lacunair infarct hadden een betere overleving zonder recidief infarct dan patiënten met een atherothrombotisch corticaal infarct ($p=0.002$). Opmerkelijk was dat zes van de zeven (86%) recidiefinfarcten in de groep van patiënten met een lacunair infarct opnieuw lacunair waren. Dit gegeven ondersteunt de hypothese dat lacunaire infarcten meestal worden veroorzaakt door een aandoening van de kleine perforerende hersenarteriën.

In hoofdstuk 3 bleken 7 van de 252 patiënten (3%; 95% BI 1-5%) met een eerste, supratentoriëel gelokaliseerd herseninfarct een acute monoparese te hebben zonder tekenen van corticale dysfunctie. In zes van deze patiënten liet de CT scan een klein corticaal infarct zien in het stroomgebied van de a.cerebri media. Bij één patiënt toonde de CT scan geen afwijkingen. Geen enkele patiënt had een lacunair infarct. Deze bevindingen laten zien dat een acute monoparese meestal wordt veroorzaakt door een klein corticaal infarct. Acute monoparese is daarom geen lacunair syndroom.

In hoofdstuk 4 hebben we de volgende hypothese onderzocht: als lacunaire infarcten meestal worden veroorzaakt door een aandoening van de kleine perforerende hersenarteriën, dan zullen potentiële cardiale en carotis emboliebronnen bij patiënten met een lacunair infarct minder vaak voorkomen dan bij patiënten met een corticaal infarct. Tevens onderzochten we het voorkomen van de vasculaire risicofactoren (hypertensie, diabetes mellitus en ischemische hartziekte in de voorgeschiedenis). Deze risicofactoren kwamen evenveel voor in beide infarctgroepen. Een potentiële cardiale emboliebron kwam significant minder vaak voor bij patiënten met een lacunair infarct (OR 0.32; 95% BI 0.17-0.61; $p<0.001$). Een significante stenose van de a. carotis interna (diameter reductie groter of gelijk aan 50%) kwam eveneens minder vaak voor bij patiënten met een lacunair infarct (OR 0.35; 95% BI 0.16-0.76; $p<0.001$). Deze bevindingen suggereren dat cardiale en carotis embolieën een onwaarschijnlijke oorzaak zijn van lacunaire infarcten, hetgeen de hypothese ondersteunt dat lacunaire infarcten meestal worden veroorzaakt door een aandoening van de kleine perforerende hersenarteriën.

De hypothese dat indien lacunaire infarcten en leuko-araiosis beide veroorzaakt worden door een aandoening van de kleine perforerende hersenarteriën, leuko-araiosis meer zal voorkomen bij patiënten met een lacunair infarct dan bij patiënten met een corticaal infarct, werd onderzocht in hoofdstuk 5. Tevens werd het voorkomen van vasculaire risicofactoren bij patiënten met en zonder leuko-araiosis onderzocht. Leuko-araiosis kwam significant vaker voor bij patiënten met een lacunair infarct dan bij patiënten met een corticaal infarct (OR 1.82; 95% BI 1.00-3.45; $p=0.05$). Patiënten met leuko-araiosis waren significant ouder, terwijl het voorkomen van vasculaire risicofactoren niet verschilde bij patiënten met en zonder leuko-araiosis. Hieruit blijkt dat leuko-araiosis samenhangt met een aandoening van de kleine

perforerende hersenarteriën bij patiënten met een herseninfarct.

In hoofdstuk 6 hebben we in 100 patiënten met een lacunair infarct onderzocht of de patiënten met meerdere lacunaire infarcten en degenen met één symptomatisch lacunair infarct, twee verschillende lacunaire infarct entiteiten vertegenwoordigen, die de klinische representanten zouden kunnen zijn van respectievelijk lipohyalinose en (micro-)atherosclerose van de kleine perforerende hersenarteriën. Negenenzeventig patiënten hadden één symptomatisch lacunair infarct en 21 patiënten hadden ook één of meerdere asymptomatische lacunaire infarcten. De patiënten met asymptomatische lacunaire infarcten hadden significant vaker hypertensie (OR 3.31; 95% BI 1.16-9.43; $p < 0.05$) en leuko-araiosis (OR 10.67; 95% BI 3.81-32.10; $p < 0.001$) dan degenen met één symptomatisch lacunair infarct. De asymptomatische infarcten hadden een andere lokalisatie, aangedaan vaatterritorium en volume dan de symptomatische infarcten. Onze hypothese is dat er inderdaad twee verschillende lacunaire infarct entiteiten klinisch kunnen worden onderscheiden: lacunaire infarct patiënten met één symptomatisch lacunair infarct, die waarschijnlijk (micro-)atherosclerose van de kleine perforerende hersenarteriën hebben; en patiënten met meerdere lacunaire infarcten en een hoge frequentie van hypertensie en leuko-araiosis, die waarschijnlijk lipohyalinose van de kleine perforerende hersenarteriën hebben. Het klinisch kunnen onderscheiden van deze twee lacunaire infarct entiteiten is belangrijk omdat dit de mogelijkheid geeft de patiënten te kunnen herkennen die een hoog risico hebben op het ontwikkelen van een subcorticale vasculaire dementie. Hypertensie is waarschijnlijk de belangrijkste risicofactor voor lipohyalinose. Behandeling van de hypertensie kan het risico op mogelijke subcorticale vasculaire dementie verkleinen.

In hoofdstuk 7 bleken vijftien van de 252 patiënten (6%; 95% BI 3-9%) met een eerste supratentoriëel gelokaliseerd herseninfarct een groot subcorticaal infarct te hebben. Twaalf van deze patiënten (80%; 95% BI 20-100%) hadden klinisch corticale uitvalsverschijnselen, terwijl de vasculaire risicofactoren en het voorkomen van significante carotisstenose en potentiële cardiale emboliebron niet verschilden van patiënten met corticale herseninfarcten. Vergeleken met lacunaire infarct patiënten, hadden zij vaker een potentiële cardiale emboliebron en een significante carotisstenose. Deze bevindingen laten zien dat grote subcorticale infarcten verschillen van lacunaire herseninfarcten met betrekking tot zowel klinische verschijnselen als pathogenese, terwijl ze lijken op corticale herseninfarcten. Grote subcorticale infarcten zijn duidelijk niet lacunair.

In hoofdstuk 8 worden de CT scan bevindingen bij 98 prospectief geregistreerde patiënten met een lacunair infarct beschreven. Het verloop van de corticospinale, thalamocorticale en cerebellaire baansystemen werd bepaald op het niveau van de capsula interna en corona radiata door het correleren van de lokalisatie van het infarct met de klinische symptomen. Ongeveer 60% van de patiënten had een lacunair infarct op de CT scan. Achteenzeventig procent van de infarcten waren gelegen in capsula interna en corona radiata. De meeste infarcten (68%) bevonden zich in het stroomgebied van de a. choroïdea anterior. Onze bevindingen laten zien dat de tractus

corticospinalis loopt van de sensomotorische cortex door het achterste gedeelte van de corona radiata naar het voorste gedeelte van het achterste been van de capsula interna, en vervolgens naar het achterste gedeelte van het achterste been in het meer caudale gedeelte van de capsula interna. Parese na infarctering van het voorste been van de capsula interna en/of nucleus caudatus wordt waarschijnlijk veroorzaakt door onderbreking van de tractus frontopontinus of de corticostriatale projectiesystemen, of beide. Zowel de thalamocorticale als de cerebellaire (dentato(rubro)thalamocorticale en corticopontocerebellaire) banen zijn gelokaliseerd in het centrum van de corona radiata en in het achterste gedeelte van het achterste been van de capsula interna.

In hoofdstuk 9 wordt het eerste gepubliceerde geval van klassieke atactische hemiparese na infarctering van de thalamus beschreven, waaruit blijkt dat bij de mens de cerebellaire projectie naar de sensomotorische cortex via het ventrolaterale gedeelte van de thalamus verloopt.

In de algemene discussie concluderen we dat onze studie de lacunaire hypothese ondersteunt omdat de lacunaire syndromen een goede diagnostische test zijn om lacunaire infarcten te diagnostiseren, terwijl bovendien lacunaire infarcten meestal blijken te worden veroorzaakt door een aandoening van de kleine perforerende hersenarteriën. Bovendien zou een derde element aan de lacunaire hypothese moeten worden toegevoegd, namelijk dat er klinisch twee verschillende lacunaire infarct entiteiten kunnen worden onderscheiden. Het is duidelijk dat lacunaire infarcten beschouwd moeten worden als een aparte subgroep van de herseninfarcten, hetgeen consequenties heeft voor beleid en behandeling.

Appendix

Definition of lacunar syndromes*

A constellation of clinical symptoms and signs present at the time of maximal deficit following a single cerebrovascular event. The presence of a visual field defect, evidence of higher cerebral dysfunction (e.g. dysphasia, visuospatial disturbance, predominantly proprioceptive sensory loss) on standard clinical testing, or features that clearly localize the lesion in the vertebrobasilar distribution (e.g. gaze palsies or crossed deficits, though not nystagmus or dysarthria) exclude the diagnosis of lacunar syndrome.

Pure motor stroke

A unilateral, pure motor deficit involving at least 2 of 3 areas (face, arm, leg) and in patients with faciobrachial or brachiorural weakness, affecting the whole limb. Sensory symptoms may be present at the time of onset, but there should not be any objective sensory loss on standard clinical testing.

Pure sensory stroke

A sensory deficit (which may be diagnosed even when there is no objective sensory loss on standard clinical testing) involving at least 2 of 3 areas (face, arm, leg). In patients with faciobrachial and brachiorural symptoms, the whole limb should be affected. The sensory deficit may include all modalities equally or may spare proprioception.

Ataxic hemiparesis

A syndrome of ipsilateral corticospinal and cerebellar-like dysfunction without other features that clearly localize to the posterior circulation. This includes cases with predominantly dysarthria and clumsiness of the hand.

Sensorimotor stroke

A syndrome of ipsilateral motor and objective sensory loss, involving at least 2 of 3 areas (face, arm, leg). In patients with brachiofacial or brachiorural deficit, the whole limb must be involved. The sensory deficit may involve all modalities equally or may spare proprioception.

* With permission from Bamford *et al.*, Stroke 1987;18:545-551.

References

1. Adams HP, Damasio HC, Putman SF, Damasio AR. Middle cerebral artery occlusion as a cause of isolated subcortical infarction. *Stroke* 1983;14:948-952.
2. Allen CMC. Clinical diagnosis of the acute stroke syndrome. *Q J Med* 1983;208:515-523.
3. Allen CMC, Harrison MJG, Wade DT. The management of acute stroke. Tunbridge Wells, Castle House Publications Ltd: 1988: 128-139.
4. Anzalone N, Landi G. Non ischaemic causes of lacunar syndromes: prevalence and clinical findings. *J Neurol Neurosurg Psychiatry* 1989;52:1188-1190.
5. Araki G, Mihara H, Shizuka M, Yunoki K, Nagata K, Yamaguchi K, Mizukami M, Kawase T, Tazawa T. CT and arteriographic comparison of patients with transient ischemic attacks. Correlation with small infarction of basal ganglia. *Stroke* 1983;14:276-280.
6. Arboix A, Marti-Vilalta JL, Pujol J, Sanz M. Lacunar cerebral infarct and nuclear magnetic resonance. A review of sixty cases. *Eur Neurol* 1990;30:47-51.
7. Bamford J, Sandercock P, Jones L, Warlow C. The natural history of lacunar infarction: the Oxfordshire Community Stroke Project. *Stroke* 1987;18:545-551.
8. Bamford JM, Warlow CP. Evolution and testing of the lacunar hypothesis. *Stroke* 1988;19:1074-1082.
9. Bamford J, Sandercock P, Dennis M, Warlow C, Jones L, McPherson, Vessey M, Fowler G, Molyneux A, Hughes T, Burn J, Wade D. A prospective study of acute cerebrovascular disease in the community: the Oxfordshire Community Stroke Project 1981-86.1. Methodology, demography and incident cases of first-ever stroke. *J Neurol Neurosurg Psychiatry* 1988;51:1373-1380.
10. Bamford JM, Sandercock PAG, Warlow CP, Slattery J. Interobserver agreement for the assessment of handicap in stroke patients (letter). *Stroke* 1989;20:828.
11. Bamford J, Sandercock P, Dennis M, Burn J, Warlow C. A prospective study of acute cerebrovascular disease in the community: the Oxfordshire Community Stroke Project-1981-86.2. Incidence, case fatality rates and overall outcome at one year of cerebral infarction, primary intracerebral and subarachnoid haemorrhage. *J Neurol Neurosurg Psychiatry* 1990;53:16-22.
12. Basso A, Della Salla S, Farabola M. Aphasia arising from purely deep lesions. *Cortex* 1987;23:29-44.
13. Bendheim PE, Berg BO. Ataxic hemiparesis from a midbrain mass. *Ann Neurol* 1981;9:405-407.
14. Bertrand G, Blundell J, Musella R. Electrical exploration of the internal capsule and neighbouring structures during stereotaxic procedures. *J Neurosurgery* 1965;22:333-343.

15. Biller J, Scardigli K. Ataxic hemiparesis from lesions of the corona radiata. *Arch Neurol* 1984;41:136-137.
16. Bladin PF, Berkovic SF. Striatocapsular infarction: large infarcts in the lenticulostriate arterial territory. *Neurology* 1984;34:1423-1430.
17. BMDP Statistical Software, Berkely: University of California Press: 1981.
18. Bogousslavsky J, Regli F, Ghika J, Feldmeyer JJ. Painful ataxic hemiparesis. *Arch Neurol* 1984; 41: 892-893.
19. Bogousslavsky J, Regli F. Unilateral watershed cerebral infarcts. *Neurology* 1986;36:373-377.
20. Bogousslavsky J, Miklossy J, Deruaz JP, Regli F. Thalamic aphasia. *Neurology* 1986;38:1662.
21. Bogousslavsky J, Fox AJ, Barnett HJM, Hachinski VC, Vinitski S, Carey LS. Clinico-topographic correlation of small vertebrobasilar infarct using magnetic resonance imaging. *Stroke* 1986;17:929-938.
22. Bogousslavsky J, Regli F, Uske A. Leukoencephalopathy in patients with ischemic stroke. *Stroke* 1987;18:896-899.
23. Bogousslavsky J, van Melle G, Regli F. The Lausanne Stroke Registry: analysis of 1000 consecutive patients with first stroke. *Stroke* 1988;19:1083-1092.
24. Bogousslavsky J, Van Melle G, Regli F. Middle cerebral artery pial territory infarcts: a study of the Lausanne Stroke Registry. *Ann Neurol* 1989;25:555-560.
25. Bonke B, Koudstaal PJ, Dijkstra G, Hilligersberg R van, Knippenberg FCE van, Duivenvoorden HJ, Kappelle LJ. Detection of lacunar infarction in brain CT-scans: no evidence of bias from accompanying patient information. *Neuroradiology* 1989;31:170-173.
26. Brodal A. Neurological anatomy in relation to clinical medicin. New York, Oxford University Press: 1981.
27. Brown JJ, Hesselink JR, Rothrock JF. MR and CT of lacunar infarcts. *AJNR* 1988;9:477-482.
28. Bruggenhout E van, Dehaene I, Zandijcke M van. Pontine ataxic hemiparesis. *Arch Neurol* 1984;41:16.
29. Brun A, Englund E. A white matter disorder in dementia of the Alzheimer type: a pathoanatomical study. *Ann Neurol* 1986;19:253-262.
30. Bruno A, Graff-Radford NR, Biller J, Adams Jr HP. Anterior choroidal artery territory infarction: a small vessel disease. *Stroke* 1989;20:616-619.
31. Bruyn RPM. Thalamic aphasia. A conceptional critique. *J Neurol* 1989;236:21-25.
32. Caplan LR, Schoene WC. Clinical features of subcortical arteriosclerotic encephalopathy (Binswanger disease). *Neurology* 1978;28:1206-1215.
33. Caplan L, Babikian V, Helgason C, Hier DB, DeWitt D, Patel D, Stein R. Occlusive disease of the middle cerebral artery. *Neurology* 1985;35:975-982.
34. Caplan LR. Carotid-artery disease. *N Engl J Med* 1986;315:886-888.
35. Caplan LR. Intracranial branch atheromatous disease: a neglected, understudied, and underused concept. *Neurology* 1989;39:1246-1250.
36. Caplan LR, Schmahmann JD, Kase CS, Feldmann E, Baquis G, Greenberg JP,

- Gorelick PB, Helgason C, Hier DB. Caudate infarcts. *Arch Neurol* 1990;47:133-143.
37. Carpenter MB. Core text of neuroanatomy. Baltimore, Williams and Wilkins: 1985.
 38. Chester EM, Agmanolis DP, Banker Q, Victor M. Hypertensive encephalopathy: a clinicopathologic study of 20 cases. *Neurology* 1978;28:928-939.
 39. Chokroverty S, Rubino FA, Haller C. Pure motor hemiplegia due to pyramidal infarction. *Arch Neurol* 1975;32:647-648.
 40. Chokroverty S, Rubino FA. 'Pure' motor hemiplegia. *J Neurol Neurosurg Psychiatry* 1975;38:896-899.
 41. Critchley M. The anterior cerebral artery, and its syndromes. *Brain* 1930;53:120-165.
 42. Damasio AR, Damasio H, Rizzo M, Varney N, Gersh F. Aphasia with nonhemorrhagic lesions in the basal ganglia and internal capsule. *Arch Neurol* 1982;39:15-20.
 43. Damasio H. A computed tomographic guide to the identification of cerebral vascular territories. *Arch Neurol* 1983;40:138-142.
 44. Dechambre A. Mémoire sur la curabilité du ramoullissement cérébral. *Gaz Med Paris* 1838;6:305-314.
 45. Delgado G, Gallego J, Zubieta JL. High-resolution CT scan in pontine ataxic hemiparesis. *J Neurol Neurosurg Psychiatry* 1985;48:1069.
 46. Demierre B, Rondot P. Dystonia caused by putamino-capsulo-caudate vascular lesions. *J Neurol Neurosurg Psychiatry* 1983;46:404-409.
 47. De Renzi E, Nichelli P, Crisi G. Hemiataxia and crural hemiparesis following capsular infarct. *J Neurol Neurosurg Psychiatry* 1983;46:561-563.
 48. DeReuck JL, Schaumburg HH. Periventricular atherosclerotic leukoencephalopathy. *Neurology* 1972;22:1094-1097.
 49. DeReuck JL, Eecken HM vander. Periventricular leukomalacia in adults. *Arch Neurol* 1978;35:517-521.
 50. DeReuck J, Crevits L, Coster W de, Sieben G, Eecken H van der. Pathogenesis of Binswanger chronic progressive subcortical encephalopathy. *Neurology* 1980;30:920-928.
 51. Derouesné C, Mas JL, Bolgert F, Castaigne P. Pure sensory stroke caused by a small cortical infarct in the middle cerebral artery territory. *Stroke* 1984;15:660-662.
 52. Donnan GA, Tress BM, Bladin PF. A prospective study of lacunar infarction using computerized tomography. *Neurology* 1982;32:49-56.
 53. Donnan GA, Bladin PF. Capsular warning syndrome: repetitive hemiplegia preceding capsular stroke. *Stroke* 1987;18:296.
 54. Englander RN, Netsky MG, Adelman LS. Location of human pyramidal tract in the internal capsule: anatomic evidence. *Neurology* 1975;25:823-826.
 55. Faris AA, Poser CM, Wilmore DW, Agnew CH. Radiologic visualization of neck vessels in healthy men. *Neurology* 1963;13:386-391.
 56. Fazekas F, Niederkorn K, Schmidt R, Offenbacher H, Horner S, Bertha G,

- Lechner H. White matter abnormalities in normal individuals: correlation with carotid ultrasonography, cerebral blood flow measurements, and cerebrovascular risk factors. *Stroke* 1988;19:1285-1288.
57. Ferro JM, Kertesz A. Posterior internal capsule infarction associated with neglect. *Arch Neurol* 1984;41:422-424.
 58. Ferro JM, Kertesz A, Black SE. Subcortical neglect: quantitation, anatomy, and recovery. *Neurology* 1987;37:1487-1492.
 59. Fisher CM. Lacunes: small, deep cerebral infarcts. *Neurology* 1965;15:774-784.
 60. Fisher CM, Curry B. Pure motor hemiplegia of vascular origin. *Arch Neurol* 1965;13:30-44.
 61. Fisher CM. Pure sensory stroke involving face, arm and leg. *Neurology* 1965;15:76-80.
 62. Fisher CM, Cole M. Homolateral ataxia and crural paresis: a vascular syndrome. *J Neurol Neurosurg Psychiatry* 1965;28:48-55.
 63. Fisher CM. A lacunar stroke. The dysarthria-clumsy hand syndrome. *Neurology* 1967;17:614-617.
 64. Fisher CM. The arterial lesions underlying lacunes. *Acta Neuropathol (Berlin)* 1969;12:1-15.
 65. Fisher CM, Caplan LR. Basilar artery branch occlusion: a cause of pontine infarction. *Neurology* 1971;21:900-905.
 66. Fisher CM. Bilateral occlusion of basilar artery branches. *J Neurol Neurosurg Psychiatry* 1977;40:1182-1189.
 67. Fisher CM. Thalamic pure sensory stroke: a pathologic study. *Neurology* 1978;28:1141-1144.
 68. Fisher CM. Ataxic hemiparesis. A pathologic study. *Arch Neurol* 1978;35:126-128.
 69. Fisher CM. Capsular infarcts. The underlying vascular lesions. *Arch Neurol* 1979;36:65-73.
 70. Fisher CM. Lacunar strokes and infarcts: a review. *Neurology* 1982;32:871-876.
 71. Fisher CM. Pure sensory stroke and allied conditions. *Stroke* 1982;13:434-447.
 72. Fisher M, Recht LD. Brain tumor presenting as an acute pure motor hemiparesis. *Stroke* 1989;20:288-291.
 73. Gandolfo C, Caponnetto C, Del Sette M, Santoloci D, Loeb C. Risk factors in lacunar syndromes: a case-control study. *Acta Neurol Scand* 1988;77:22-26.
 74. Garcin R. Syndrome cérébello-thalamique par lésion localisée du thalamus: avec une digression sur le "signe de la main creuse" et son intérêt semiologique. *Rev Neurol* 1955;93:143-149.
 75. Garcin R, Lapresele J. Incoordination cérébelleuse du membre inférieur par lésion localisée de la région interne du thalamus contralatéral. *Rev Neurol* 1969;120:5-13.
 76. Gardner MJ, Altman DG. Confidence intervals rather than P values: estimation rather than hypothesis testing. *Br Med J* 1986;292:746-750.
 77. Gardner MJ, Altman DG. Statistics with confidence - Confidence intervals and statistical guidelines. London, British Medical Journal: 1989.
 78. Gaymard B, Autret A, Lamisse F, Larmande P. Chronic subdural hematoma

- presenting as ataxic hemiparesis. *Eur Neurol* 1989;29:77-79.
79. George AE, Leon MJ de, Gentes CI, Miller J, London E, Budzilovich GN, Ferris S, Chase N. Leukoencephalopathy in normal and pathologic aging: 1. CT of brain lucencies. *AJNR* 1986;7:561-566.
 80. Ghika J, Bogousslavsky J, Regli F. Infarcts in the territory of the deep perforators from the carotid system. *Neurology* 1989;39:507-512.
 81. Gijn J van, Kraaijeveld CL. Blood pressure does not predict lacunar infarction. *J Neurol Neurosurg Psychiatry* 1982;45:147-150.
 82. Gobernado JM, Fernandez de Molina AR, Gimeno A. Pure motor hemiplegia due to hemorrhage in the lower pons. *Arch Neurol* 1980;37:393.
 83. Gomes F, Dujovny M, Umansky F, Ausman JI, Diaz FG, Ray WJ, Mirchandani HG. Microsurgical anatomy of the recurrent artery of Heubner. *J Neurosurg* 1984;60:130-139.
 84. Gomez CR, Gomez SM. Thalamic lesion producing ataxic hemiparesis (letter). *Stroke* 1988;19:1181.
 85. Gorsselink EL, Peeters HPM, Lodder J. Causes of small deep infarcts detected by CT. *Clin Neurol Neurosurg* 1984;86:271-273.
 86. Gorsselink EL, Lodder J. Pure sensory stroke with lacunar infarction in the posterior ventral thalamus on CT. *Clin Neurol Neurosurg* 1985;87:45-46.
 87. Goto K, Ischii N, Fukasawa H. Diffuse white-matter disease in the geriatric population. A clinical, neuropathological, and CT study. *Radiology* 1981;141:687-695.
 88. Groothuis DR, Duncan GW, Fisher CM. The human thalamocortical sensory path in the internal capsule. Evidence from a small capsular hemorrhage causing a pure sensory stroke. *Ann Neurol* 1977;2:328-332.
 89. Gross CR, Kase CS, Mohr JP, Cunningham SC, Baker WE. Stroke in South Alabama: incidence and diagnostic features - A population based study. *Stroke* 1984;15:249-255.
 90. Gutmann DH, Scherer S. Magnetic resonance imaging of ataxic hemiparesis localized to the corona radiata. *Stroke* 1989;20:1571-1573.
 91. Hachinski VC, Potter P, Merskey H. Leuko-Araiosis. *Arch Neurol* 1987;44:21-23.
 92. Han JS, Bonstelle CT, Kaufman B, Benson JE, Alfidi RJ, Clampitt M, Dyke C van, Huss RG. Magnetic resonance imaging in the evaluation of the brainstem. *Radiology* 1984;150:705-712.
 93. Hanaway J, Young RR. Localization of the pyramidal tract in the internal capsule of man. *J Neurol Sci* 1977;34:63-70.
 94. Harrison MJG, Marshall J. Angiographic appearance of carotid bifurcation in patients with completed stroke, transient ischaemic attacks, and cerebral tumour. *Br Med J* 1976;1:205-207.
 95. Hatano S. Experience from a multicentre stroke register: a preliminary report. *Bull WHO* 1976;54:541-553.
 96. Heaton EB, Navarro C, Bressman S, Brust JCM. Subcortical neglect. *Neurology* 1982;32:776-778.
 97. Helgason C, Caplan LR, Goodwin J, Hedges III T. Anterior choroidal artery-

- territory infarction. Report of cases and review. *Arch Neurol* 1986;43:681-686.
98. Helgason CM. A new view of anterior choroidal artery territory infarction. *J Neurol* 1988;235:387-391.
 99. Helgason CM, Wilbur AC. Capsular hypesthetic ataxic hemiparesis. *Stroke* 1990;21:24-33.
 100. Helweg-Larsen S, Larsson H, Henriksen O, Sorensen PS. Ataxic hemiparesis: three different locations of lesions studied by MRI. *Neurology* 1988;38:1322-1324.
 101. Hennerici M, Aulich A, Sandmann W, Freund HJ. Incidence of asymptomatic extracranial arterial disease. *Stroke* 1981;12:750-758.
 102. Herman B, Leyten ACM, Luyk JH van, Frenken CWGM, Op de Coul AAW, Schulte BPM. Epidemiology of stroke in Tilburg, The Netherlands. The population-based stroke incidence register: 2. Incidence, initial clinical picture and medical care, and three-week case fatality. *Stroke* 1982;13:629-634.
 103. Hirayama K, Tsubaki T, Toyokura Y, Okinaka S. The representation of the pyramidal tract in the internal capsule and basis pedunculi. A study based on three cases of amyotrophic lateral sclerosis. *Neurology* 1962;12:337-342.
 104. Hijdra A, Verbeeten B, Verhulst JAPM. Relation of leuko-araiosis to lesion type in stroke patients. *Stroke* 1990;21:890-894.
 105. Ho KL. Pure motor hemiplegia due to infarction of the cerebral peduncle. *Arch Neurol* 1982;39:524-526.
 106. Hommel M, Besson G, Pollak P, Borgel F, Le Bas F, Perret J. Pure sensory stroke due to a pontine lacune. *Stroke* 1989;20:406-408.
 107. Howard G, Toole JF, Becker C, Lefkowitz DF, Truscott L, Rose L, Evans GW. Changes in survival following stroke in five North Carolina counties observed during two different periods. *Stroke* 1989;20:345-350.
 108. Huang CY, Lui FS. Ataxic-hemiparesis, localization and clinical features. *Stroke* 1984;14:363-366.
 109. Huang C, Broe G. Isolated facial palsy: a new lacunar syndrome. *J Neurol Neurosurg Psychiatry* 1984;47:84-86.
 110. Huang CY, Woo E, Yu YL, Chan FL. When is sensorimotor stroke a lacunar syndrome? *J Neurol Neurosurg Psychiatry* 1987;50:720-726.
 111. Hurwitz BJ, Heyman A, Drayer B, Utley C. Cerebral white matter hypodensity in computed tomographical brain scans: an indication of Binswanger's disease? *Ann Neurol* 1984;16:155-156.
 112. Ichikawa K, Tsutsumishita A, Fujioka A. Capsular ataxic hemiparesis. A case report. *Arch Neurol* 1982;39:585-586.
 113. Inzitari D, Diaz F, Fox A, Hachinski VC, Steingart A, Lau C, Donald A, Wade J, Mulic H, Merskey H. Vascular risk factors and leuko-araiosis. *Arch Neurol* 1987;44:42-47.
 114. Iragui VJ, McCutchen CB. Capsular ataxic hemiparesis. *Arch Neurol* 1982;39:528-529.
 115. Ishii N, Nishihara Y, Imamura T. Why do frontal lobe symptoms predominate in vascular dementia with lacunes? *Neurology* 1986;36:340-345.
 116. Jacome D. Homolateral ataxia and crural paresis. *Arch Neurol* 1983;40:659-

117. Jokelainen M, Pilke A. Ataxic hemiparesis. *Arch Neurol* 1983;40:326.
118. Kappelle LJ, Gijn J van. Lacunar infarcts. *Clin Neurol Neurosurg* 1986;88:3-17.
119. Kappelle LJ, Koudstaal PJ, Gijn J van, Ramos LMP, Keunen JEE. Carotid angiography in patients with lacunar infarction. *Stroke* 1988;19:1093-1096.
120. Kappelle LJ, Ramos LMP, Gijn J van. The role of computed tomography in patients with lacunar stroke in the carotid territory. *Neuroradiology* 1989;31:316-319.
121. Kappelle LJ. The lacunar infarct. A separate stroke entity. Thesis. University of Utrecht, 1990.
122. Kase CS, Maulesby GO, DeJuan E, Mohr JP. Hemichorea-hemiballism and lacunar infarction in the basal ganglia. *Neurology* 1981;31:452-455.
123. Kinkel WR, Jacobs L, Polachini I, Bates V. Late-onset subcortical encephalopathy: computed tomographic, nuclear magnetic resonance, and clinical correlations. *Ann Neurol* 1984;16:137-138.
124. Kinkel WR, Jacobs L, Polachini I, Bates V, Heffner RR. Subcortical arteriosclerotic encephalopathy (Binswanger's disease). Computed tomographic, nuclear magnetic resonance, and clinical correlations. *Arch Neurol* 1985;42:951-959.
125. Kistler JP, Buonanno FS, DeWitt LD, Davis KR, Brady TJ, Fisher CM. Vertebral-basilar posterior cerebral territory stroke-Delineation by proton nuclear magnetic resonance imaging. *Stroke* 1984;15:417-426.
126. Kobatake K, Shinohara Y. Ataxic hemiparesis in patients with primary pontine hemorrhage. *Stroke* 1983;14:762-764.
127. Koppel BS, Weinberger G. Pontine infarction producing dysarthria-clumsy hand syndrome and ataxic hemiparesis. *Eur Neurol* 1987;26:211-215.
128. Kretschmann HJ, Weinrich W. *Neuroanatomy and cranial computed tomography*. New York, George Thieme Verlag Stuttgart: 1986.
129. Kunitz SC, Gross CR, Heyman A, Kase CS, Mohr JP, Price TR, Wolf PA. The pilot stroke data bank: definition, design and data. *Stroke* 1984;15:740-746.
130. Lahat E, Lanzieri C, Wallace SA, Aron AM. Pediatric brain stem tumor presenting as a pure motor hemiparesis. *Clin Neurol Neurosurg* 1989;91:61-63.
131. Landi G, Anzalone N, Vaccari U. CT scan evidence of postero-lateral thalamic infarction in pure sensory stroke. *J Neurol Neurosurg Psychiatry* 1984;47:570-571.
132. Lee N, Roh JK, Myung H. Hypesthetic ataxic hemiparesis in a thalamic lacune. *Stroke* 1989; 20: 819-821.
133. Leestma JE, Noronha A. Pure motor hemiplegia, medullary pyramid lesion, and olivary hypertrophy. *J Neurol Neurosurg Psychiatry* 1976;39:877-884.
134. Levine RL, Lagreze HL, Dobkin JA, Turski PA. Large subcortical hemispheric infarctions. Presentation and prognosis. *Arch Neurol* 1988;45:1074-1077.
135. Levitt LP, Selkoe DJ, Frankenfield B, Schoene W. Pure motor hemiplegia secondary to brain-stem tumour. *J Neurol Neurosurg Psychiatry* 1975;38:1240-1243.
136. Lodder J, Baard WC. Parahallism caused by bilateral hemorrhagic infarction in basal ganglia. *Neurology* 1981;31:484-486.

137. Lodder J, Bamford JM, Sandercock PAG, Jones LN, Warlow CP. Are hypertension or cardiac embolism likely causes of lacunar infarction ? *Stroke* 1990;21:375-381.
138. Loeb C, Gandolfo C, Mancardi GL, Primavera A, Tassinari T. The lacunar syndromes: a review with personal contribution. In: *Cerebrovascular disease: Research and Clinical Management Vol 1*. Lechner H, Meyer JS, Ott E, Eds. Amsterdam, Elsevier: 1986:107-156.
139. Loizou LA, Kendall BE, Marshall J. Subcortical arteriosclerotic encephalopathy: a clinical and radiological investigation. *J Neurol Neurosurg Psychiatry* 1981;44:294-304.
140. Loizou LA, Jefferson JM, Thomas Smith W. Subcortical arteriosclerotic encephalopathy (Binswanger's type) and cortical infarcts in a young normotensive patient. *J Neurol Neurosurg Psychiatry* 1982;45:409-417.
141. Manelfe C, Clanet M, Gicaud M, Bonafé A, Guiraud B, Rascol A. Internal capsule: normal anatomy and ischemic changes demonstrated by computed tomography. *AJNR* 1981;2:149-155.
142. Marie P. Des foyers lacunaires de désintégration et de différents autres états cavitaires du cerveau. *Rev Méd (Paris)* 1901;21:281-298.
143. Marinkovic SV, Milisavljevic MM, Kovacevic MS, Stevic ZD. Perforating branches of the middle cerebral artery. Microanatomy and clinical significance of their intracerebral segments. *Stroke* 1985;16:1022-1029.
144. Marinkovic SV, Milisavljevic MM, Kovacevic MS. Anastomoses among the thalamoperforating branches of the posterior cerebral artery. *Arch Neurol* 1986;43:811-814.
145. McQuinn BA, O'Leary DH. White matter lucencies on computed tomography, subacute arteriosclerotic encephalopathy (Binswanger's disease), and blood pressure. *Stroke* 1987;18:900-905.
146. Medical Research Council. Aids to the examination of the peripheral nervous system. London, Her majesty's stationary office: 1982.
147. Merwijk G van, Lodder J, Bamford J, Kester ADM. How often is nonvalvular atrial fibrillation the cause of brain infarction ? *J Neurol* 1990;237:205-207.
148. Miller VT. Lacunar stroke. A reassessment. *Arch Neurol* 1983;40:129-134.
149. Moffie D, Ongerboer de Visser BW, Sande JJ van der. "Pure motor hemiplegia". De plaatsbepaling van de pyramidebaan in de capsula interna. *Ned T Geneesk* 1979;123:822-825.
150. Mohr JP, Kase CS, Meckler RJ, Fisher CM. Sensorimotor stroke due to thalamocapsular ischemia. *Arch Neurol* 1977;34:739-741.
151. Mohr JP, Caplan LR, Melski JW, Goldstein RJ, Duncan GW, Kistler JP, Pessin MS, Bleich HL. The Harvard Cooperative Stroke Registry: a prospective registry. *Neurology* 1978;28:754-762.
152. Mohr JP. Lacunes. *Stroke* 1982;13:3-11.
153. Mohr JP. Lacunes. *Neurol Clin N Am* 1983;1:201-221.
154. Mohr JP. Lacunes. In: *Stroke. Pathophysiology, diagnosis, and management*. Barnett HJM, Stein BM, Mohr JP, Yatsu FM, Eds. New York, Churchill Livingstone: 1986:475-496.

155. Mori E, Yamadori A, Kudo Y, Tabuchi M. Ataxic hemiparesis from small capsular hemorrhage. Computed tomography and somatosensory evoked potentials. *Arch Neurol* 1984;41:1050-1053.
156. Mori E, Tabuchi M, Yamadori A. Lacunar syndrome due to intracerebral hemorrhage. *Stroke* 1985;16:454-459.
157. Morris JA, Gardner MJ. Calculating confidence intervals for relative risks (odds ratios) and standardised ratios and rates. *Br Med J* 1988;296:1313-1316.
158. Murthy JMK. Ataxic hemiparesis-Ventrolateral nucleus of the thalamus: yet another site of lesion (letter). *Stroke* 1988;19:122.
159. Nabatame H, Fukuyama H, Akiguchi I, Kameyama M, Nishimura K, Torizuka K. Pontine ataxic hemiparesis studied by a high-resolution magnetic resonance imaging system. *Ann Neurol* 1987;21:204-207.
160. Naeser MA, Alexander MP, Helm-Estabrooks N, Levine HL, Laughlin SA, Geschwind N. Aphasia with predominantly subcortical lesion sites. Description of three capsular/putaminal aphasia syndromes. *Arch Neurol* 1982;39:2-14.
161. Nelson RF, Pullicino P, Kendall BE, Marshall J. Computed tomography in patients presenting with lacunar syndromes. *Stroke* 1980;11:256-261.
162. Norris JW, Zhu CZ. Stroke risk and critical carotid stenosis. *J Neurol Neurosurg Psychiatry* 1990;53:235-237.
163. Norrving B, Cronqvist S. Clinical and radiologic features of lacunar versus nonlacunar minor stroke. *Stroke* 1989;20:59-64.
164. Olsen TS, Skriver EB, Herning M. Cause of cerebral infarction in the carotid territory. Its relation to the size and the location of the infarct and to the underlying vascular lesion. *Stroke* 1985;16:459-466.
165. Olsen TS, Bruhn P, Oberg RGE. Cortical hypoperfusion as a possible cause of "subcortical aphasia". *Brain* 1986;109:393-410.
166. Pantano P, Baron JC, Samson Y, Boussier MG, Derouesne C, Comar D. Crossed cerebellar diaschisis. *Brain* 1986;109:677-694.
167. Perman GP, Racy A. Homolateral ataxia and crural paresis: case report. *Neurology* 1980;30:1013-1015.
168. Poirier J, Derouesne C. Le concept de lacune cérébrale de 1838 à nos jours. *Rev Neurol (Paris)* 1985;141:3-17.
169. Pullicino P, Nelson RF, Kendall BE, Marshall J. Small deep infarcts diagnosed on computed tomography. *Neurology* 1980;30:1090-1096.
170. Pullicino P, Eskin T, Ketonen L. Prevalence of Binswanger's disease. *The Lancet* 1983;23:939.
171. Rankin J. Cerebral vascular accidents in people over the age of 60. II. Prognosis. *Scott Med J* 1957;2:200-215.
172. Rascol A, Clanet M, Manelfe C, Guiraud B, Bonafe A. Pure motor hemiplegia: CT study of 30 cases. *Stroke* 1982;13:11-17.
173. Rezek DL, Morris JC, Fulling KH, Gado MH. Periventricular white matter lucencies in SDAT and healthy aging. *Neurology* 1986;36:263-264.
174. Ricci S, Celani MG, Guercini G, Rucireta P, Vitali R, La Rosa F, Duca E, Ferraguzzi R, Paolotti M, Seppoloni D, Caputo N, Chiurulla C, Scaroni R, Signorini E. First-year results of a community-based study of stroke incidence in Umbria, Italy.

-
- Stroke 1989;20:853-857.
175. Ringelstein EB, Zeumer H, Angelou D. The pathogenesis of strokes from internal carotid artery occlusion. Diagnostic and therapeutical implications. *Stroke* 1983;14:867-875.
 176. Robinson RK, Richey ET, Kase CS, Mohr JP. Somatosensory evoked potentials in pure sensory stroke and related conditions. *Stroke* 1985;16:818-823.
 177. Ropper AH, Fisher CM, Kleinman GM. Pyramidal infarction in the medulla: a cause of pure motor hemiplegia sparing the face. *Neurology* 1979;29:91-95.
 178. Rosenberg GA, Kornfeld M, Stovring J, Bicknell JM. Subcortical arteriosclerotic encephalopathy (Binswanger): computerized tomography. *Neurology* 1979;29:1102-1106.
 179. Rosenberg NL, Koller R. Computerized tomography and pure sensory stroke. *Neurology* 1981;31:217-220.
 180. Rosner SS, Rhoton AL, Ono M, Barry M. Microsurgical anatomy of the anterior perforating arteries. *J Neurosurg* 1984;61:468-485.
 181. Ross ED. Localization of the pyramidal tract in the internal capsule by whole brain dissection. *Neurology* 1980;30:59-64.
 182. Rothrock JF, Lyden PD, Hesselink JR, Brown JJ, Healy ME. Brain magnetic resonance imaging in the evaluation of lacunar stroke. *Stroke* 1987;18:781-786.
 183. Roy EP, Keefover RW, Riggs JE, Marano GD. Dysarthria-clumsy hands syndrome and cerebellar hemorrhage. *Ann Neurol* 1987;21:415-416.
 184. Russo LS. Focal dystonia and lacunar infarction of the basal ganglia. A case report. *Arch Neurol* 1983;40:61-62.
 185. Sacco RL, Bello JA, Traub R, Brust JCM. Selective proprioceptive loss from a thalamic lacunar stroke. *Stroke* 1987;18:1160-1163.
 186. Sackett DL, Haynes RB, Tugwell P. Clinical epidemiology. A basic science for clinical medicine. Boston, Little, Brown and Company: 1985
 187. Sage JI, Lepore FE. Ataxic hemiparesis from lesions of the corona radiata. *Arch Neurol* 1983;40:449-450.
 188. Sandercock P. The odds ratio: a useful tool in neurosciences. *J Neurol Neurosurg Psychiatry* 1989;52:817-820.
 189. Santamaria J, Graus F, Rubio F, Arbizu T, Peres J. Cerebral infarction of the basal ganglia due to embolism from the heart. *Stroke* 1983;14:911-914.
 190. Scheinberg P. Controversies in the management of cerebral vascular disease. *Neurology* 1988;38:1609-1616.
 191. Schnapper RA. Pontine hemorrhage presenting as ataxic hemiparesis. *Stroke* 1982;13:518-519.
 192. Schulte BPM, Leyten ACM, Herman B. Differing aspects of pre-stroke and post-stroke hypertension. In: Central nervous system control of the heart. Stober T, Schimrigh K, Ganten D, Sherman DG, Eds. Boston, Martinus Nijhoff: 1986:145-152.
 193. Sipponen JT. Visualization of brain infarction with nuclear magnetic resonance imaging. *Neuroradiology* 1984;26:387-391.

194. Spence JD, Donner A. Problems in design of stroke treatment trials. *Stroke* 1982;13:94-99.
195. Spertell RB, Ransom BR. Dysarthria-clumsy hand syndrome produced by capsular infarct. *Ann Neurol* 1979;6:263-265.
196. Stein S, Volpe BT. Classical "parietal" neglect syndrome after subcortical right frontal lobe infarction. *Neurology* 1983;33:797-799.
197. Steingart A, Hachinski VC, Lau C, Fox AJ, Diaz F, Cape R, Lee D, Inzitari D, Merskey H. Cognitive and neurologic findings in subjects with diffuse white matter lucencies on computed tomographic scan (leuko-araiosis). *Arch Neurol* 1987;44:32-35.
198. Steingart A, Hachinski VC, Lau C, Fox AJ, Fox H, Lee D, Inzitari D, Merskey H. Cognitive and neurologic findings in demented patients with diffuse white matter lucencies on computed tomographic scan (leuko-araiosis). *Arch Neurol* 1987;44:36-39.
199. Stiller J, Shanzler S, Yang W. Brainstem lesions with pure motor hemiparesis. Computed tomographic demonstration. *Arch Neurol* 1982;39:660-661.
200. Swieten JC van, Koudstaal PJ, Visser MC, Schouten HJA, Gijn J van. Interobserver agreement for the assessment of handicap in stroke patients. *Stroke* 1988;19:604-607.
201. Takahashi S, Goto K, Fukasawa H, Kawata Y, Uemura K, Suzuki K. Computed tomography of cerebral infarction along the distribution of the basal perforating arteries. Part 1: Striate arterial group. *Radiology* 1985;155:107-118.
202. Takahashi S, Goto K, Fukasawa H, Kawata Y, Uemura K, Yaguchi K. Computed tomography of cerebral infarction along the distribution of the basal perforating arteries. Part 2: Thalamic arterial group. *Radiology* 1985;155:119-130.
203. Tanridag O, Kirshner HS. Aphasia and agraphia in lesions of the posterior internal capsule and putamen. *Neurology* 1985;35:1797-1801.
204. Tapia JF, Kase CS, Sawyer RH, Mohr JP. Hypertensive putaminal hemorrhage presenting as pure motor hemiparesis. *Stroke* 1983;14: 505-506.
205. Tegeler CH, Shi F, Hart RG, Sherman DG, Morgan T. Carotid stenosis in lacunar stroke. *Stroke* 1989;20:141.
206. The Dutch TIA Study Group. The Dutch TIA trial: protective effects of low-dose aspirin and atenolol in patients with transient ischemic attacks or nondisabling stroke. *Stroke* 1988;19:512-517.
207. Tredici G, Bogliun G, Sanguineti I. Capsular ataxic hemiparesis. *Arch Neurol* 1983;40:326.
208. Tuhim S, Yang WC, Rubinowitz H, Weinberger J. Primary pontine hemorrhage and the dysarthria-clumsy hand syndrome. *Neurology* 1982;32:1027-1028.
209. Tuszynski MH, Petito CK. Ischemic thalamic aphasia with pathologic confirmation. *Neurology* 1988;38:800-802.
210. Tuttle PV, Reinmuth OM. Midbrain hemorrhage producing pure sensory stroke. *Arch Neurol* 1984;41:794-795.
211. UK-TIA Study Group. The UK-TIA aspirin trial: interim results. *Br Med J* 1988;296:216-220.
212. Valentine AR, Mosely IF, Kendall BE. White matter abnormality in cerebral

- atrophy: clinicoradiological correlations. *J Neurol Neurosurg Psychiatry* 1980;43:139-142.
213. Verma AK, Maheshwari MC. Hypesthetic ataxic hemiparesis in thalamic hemorrhage. *Stroke* 1986; 17: 49-51.
214. Vries L de, Sno HN. Atactische hemiparese en "dysarthria-clumsy hand", twee verwante syndromen veroorzaakt door een lacunair herseninfarct. *Ned Tijdschr Geneeskd* 1985;129:1628-1631.
215. Weiller C, Ringelstein EB, Reiche W, Thron A, Buell U. The large striatocapsular infarct. A clinical and pathophysiological entity. *Arch Neurol* 1990;47:1085-1091.
216. Weisberg LA. Computed tomography and pure motor hemiparesis. *Neurology* 1979;29:490-495.
217. Weisberg LA. Lacunar infarcts. Clinical and computed tomographic correlations. *Arch Neurol* 1982;39:37-40.
218. Weisberg LA, Wall M. Small capsular hemorrhages. Clinical-computed tomographic correlations. *Arch Neurol* 1984;41:1255-1257.
219. Weisberg LA. Diagnostic classification of stroke, especially lacunes. *Stroke* 1988;19:1071-1073.
220. Wolf PA, Kannel WB, McGee DL. Prevention of ischemic stroke: risk factors. In: *Stroke. Pathophysiology, diagnosis, and management*. Barnett HJM, Stein BM, Mohr JP, Yatsu FM, Eds. New York, Churchill Livingstone: 1986.
221. Zeumer Von H, Ringelstein EB, Klose KC. Lakunare infarkte in computertomogramm. Angiographische befunde und differential-diagnostische gesichtspunkte. *Fortschr Röntgenstr* 1981;134:488-494.

List of publications

Boiten J, Hageman G, Graaff R de. The conservative treatment of patients presenting with Grisel's syndrome. *Clin Neurol Neurosurg* 1986;88:95-99.

Boiten J, Hageman G, Graaff R de. De conservatieve behandeling van patienten met het syndroom van Grisel. *Ned Tijdschr Geneesk* 1987;131:37 (Abstract).

Boiten J, Jansen ENH, Graaff R de. Von Recklinghausen neurofibromatosis (VRNF) and pregnancy. A single case study. *Clin Neurol Neurosurg* 1987;89:181-184.

Boiten J. Epidural haematoma of the posterior fossa: good results after prompt diagnosis with CT. *J Neurol Neurosurg Psychiatry* 1989;52:915-916.

Boiten J, Lodder J. Een zeldzaam gevolg van een vaak voorkomende neurologische aandoening: delier door herseninfarct. *Ned Tijdschr Geneesk* 1989;133:617-620.

Boiten J, Lodder J. A rare consequence of a frequent neurological disorder: delirium after cerebral infarction. *Clin Neurol Neurosurg* 1989;91:185 (Abstract).

Boiten J, Lodder J. Delirium following right middle cerebral artery infarction. *Neurology India* 1989;37 (suppl.):24 (Abstract).

Boiten J, Lodder J. Ataxic hemiparesis following thalamic infarction. *Stroke* 1990;21:339-340.

Boiten J, Lodder J. Cardiac and carotid embolism are unlikely causes of lacunar infarction. *J Neurol* 1990;237:150 (Abstract).

Lodder J, Boiten J. Leuko-araiosis on CT in patients with lacunar infarction. *J Neurol* 1990;237:150 (Abstract).

Boiten J, Lodder J, Lugt PJM van der. Cerebrale doorbloedingsstoornissen. *The Practitioner* 1990;7:1120-1124.

Boiten J, Lodder J. Two distinct clinical lacunar stroke entities. *Proceedings of the International Conference on Stroke* 1991. In press (Abstract).

Boiten J, Lodder J. Isolated monoparesis is usually caused by superficial infarction. *Cerebrovasc Dis* 1991. In press.

Boiten J, Lodder J. Delirium following right middle cerebral infarction. Submitted.

Boiten J, Lodder J. Lacunar infarcts; pathogenesis and validity of the clinical syndromes. Submitted.

Boiten J, Lodder J. Natural history and type of recurrent infarction in lacunar stroke. Submitted.

Boiten J, Lodder J. Leuko-araiosis and lacunar infarcts usually result from small vessel disease. Submitted.

Boiten J, Lodder J. Two clinically distinct lacunar stroke entities. Submitted.

Boiten J, Lodder J. Large subcortical infarcts: clinical presentation and pathogenesis in comparison with lacunar and cortical infarcts. Submitted.

Boiten J, Lodder J. The course of corticospinal, thalamocortical, and cerebellar pathways in man inferred from lacunar infarct patients. Submitted.

Acknowledgements

I want to thank the following persons who have contributed to this study:

I am particularly grateful to my co-promotor Dr. Jan Lodder, who introduced me to clinical research and interested me in "LACIS".

Prof. Rob Reneman for his helpful comments and for his support during the final stage of this study.

Prof. Paul van der Lugt for his interest and support during this study.

The members of the "Beoordelingscommissie", Dr. Jaap Kappelle and Dr. John Bamford for their helpful comments.

André Terlingen for lay-out of this thesis.

Hans Evers for a final check of the English.

Furthermore, I want to thank Dr. Slobodan Marinkovic for kind permission of using his photograph for the cover design, Lisette Heuts-van Raak for her aid in completing the follow-up, Ger Lassouw for his aid in constructing the Kaplan-Meier curves, and Reinhardt Boiten for drawing Figure 8.1.

Inge, your effort, support, interest and enthusiasm have been essential in the completion of this thesis.

Curriculum vitae

The author was born on November 8, 1957 in Hollandia, Netherlands New Guinea. He completed secondary school ('V.W.O') in 1976. After studying chemistry during one year, he started medical training at the University of Utrecht in 1977. During medical study, he worked at the Department of Anatomy (Prof. Dr. N. Gluhbegovic), and he was involved in research at the Department of Neurosurgery (Head Prof. Dr. C.A.F. Tulleken). After completing medical training in February 1984, he did his military service as a Medical Officer in the Royal Netherlands Navy. During this period, he worked as a ship's surgeon on HNLMS Abraham Crijnsen for 15 months. A course in diving medicine was done at the Diving Medical Center of the Royal Netherlands Navy. Neurological training was started in September 1985 at the Department of Neurology of Ziekenzorg Hospital in Enschede (Head Dr. J. Troost). After a one year residency in Neurosurgery -from 1986 to 1987- at the Department of Neurosurgery of the University Hospital Dijkzigt in Rotterdam (Heads Prof. Dr. C.J.J. Avezaat and Prof. Dr. R. Braakman), he continued neurological training in November 1987 at the Department of Neurology of the University Hospital Maastricht (Head Prof. Dr. P.J.M. van der Lugt). At this department, he is involved in cerebrovascular research in collaboration with Dr. J. Lodder. Training in Clinical Neurophysiology was started in September 1990 at the same hospital (Head Prof. Dr. F. Spaans).