

# Lymphangiomatosis of the Colon

Citation for published version (APA):

Mujagic, Z., Masclee, A. A. M., & Keszthelyi, D. (2022). Lymphangiomatosis of the Colon. *Clinical gastroenterology and hepatology*, 20(2), E14-E15. <https://doi.org/10.1016/j.cgh.2020.08.037>

## Document status and date:

Published: 01/02/2022

## DOI:

[10.1016/j.cgh.2020.08.037](https://doi.org/10.1016/j.cgh.2020.08.037)

## Document Version:

Publisher's PDF, also known as Version of record

## Document license:

Taverne

## Please check the document version of this publication:

- A submitted manuscript is the version of the article upon submission and before peer-review. There can be important differences between the submitted version and the official published version of record. People interested in the research are advised to contact the author for the final version of the publication, or visit the DOI to the publisher's website.
- The final author version and the galley proof are versions of the publication after peer review.
- The final published version features the final layout of the paper including the volume, issue and page numbers.

[Link to publication](#)

## General rights

Copyright and moral rights for the publications made accessible in the public portal are retained by the authors and/or other copyright owners and it is a condition of accessing publications that users recognise and abide by the legal requirements associated with these rights.

- Users may download and print one copy of any publication from the public portal for the purpose of private study or research.
- You may not further distribute the material or use it for any profit-making activity or commercial gain
- You may freely distribute the URL identifying the publication in the public portal.

If the publication is distributed under the terms of Article 25fa of the Dutch Copyright Act, indicated by the "Taverne" license above, please follow below link for the End User Agreement:

[www.umlib.nl/taverne-license](http://www.umlib.nl/taverne-license)

## Take down policy

If you believe that this document breaches copyright please contact us at:

[repository@maastrichtuniversity.nl](mailto:repository@maastrichtuniversity.nl)

providing details and we will investigate your claim.

# ELECTRONIC IMAGE OF THE MONTH

## Lymphangiomatosis of the Colon

Zlatan Mujagic, Ad A. M. Masclee, and Daniel Keszthelyi



Division of Gastroenterology-Hepatology, NUTRIM School of Nutrition and Translational Research in Metabolism, Maastricht University Medical Center, Maastricht, The Netherlands



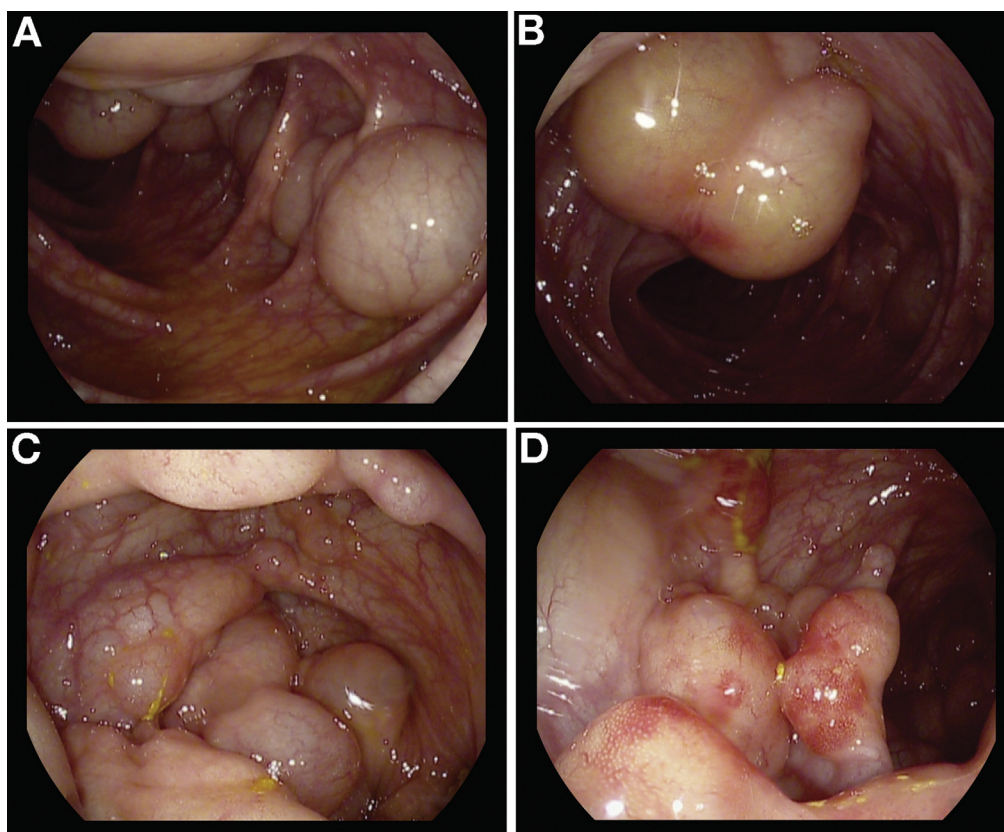

A 52-year-old man underwent a colonoscopy because of abdominal discomfort and sporadic bloody stools, without relevant medical history. Endoscopy showed large, balloon-like submucosal structures in the ascending colon, with erythema (Figures A and B). Histology of mucosal biopsies showed nonspecific mild chronic inflammation. An abdominal computed tomography scan revealed no abnormalities, neither in the colonic wall. Based on the endoscopic image, the diagnosis of lymphangiomatosis of the colon was made. The patient was informed about the condition and reassured. Three years later the patient returned with similar symptoms. Colonoscopy was repeated. Findings were

comparable, but significantly more pronounced (Figures C and D).

Lymphangiomatosis is a rare condition with unknown prevalence and cause, characterized by the presence of large cysts forming out of thin walled lymphatic channels. It can manifest in the intestine with very characteristic appearance, but also in other organs. Lymphangiomatosis is a benign condition. Depending on location, it can lead to symptoms caused by mechanical pressure on other tissues. One case report of lymphangiomatosis of the colon described that puncturing the submucosal cysts by a dual knife during colonoscopy caused chyle outflow, with subsequent collapse. Colonoscopy 8 months later

# ELECTRONIC IMAGE OF THE MONTH, *continued*

showed no abnormalities. Puncture may be considered a treatment option in case of mechanical obstruction.

---

#### Conflicts of interest

These authors disclose the following: Ad A.M. Masclee received an unrestricted grant from Grünenthal, ZonMw, and Will Pharma. Daniel Keszthelyi has received research funding from Will Pharma, Allergan, and Grünenthal; and

served as advisor for Will Pharma, Bayer, and Biocodex. The other author discloses no conflicts.



**Most current article**

© 2022 by the AGA Institute  
1542-3565/\$36.00

<https://doi.org/10.1016/j.cgh.2020.08.037>